# Unusual Causes of Cough in Children

Brian R Wingrove MHS, PA-C, DFAAPA Children's Physician Group – Pulmonology at Scottish Rite Children's Healthcare of Atlanta Atlanta, GA

### **Disclsure Statement**

No relevant financial interest or other relationship with a commercial interest.

No discussion of unlabeled or investigational uses of medications.

## **Objectives**

- Explain the pathophysiology of cough
- Develop a differential diagnosis for chronic cough
- Interpret diagnostic studies and apply to a patient's presentation
- Discuss medical therapies and goals of treatment
- Monitor outcomes of interventions

## **Cough - Physiology**

- 3 Phases :
  - Inspiratory
  - Compressive
  - Expiratory
- Purpose is to clear the airways
  - Inhaled material
  - Mucus
  - Abnormal substances (pus, fluid)
- Effectiveness depends on respiratory muscles

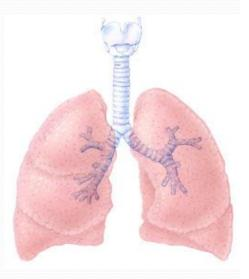

# Cough - Physiology Inspiratory Phase

- Charactarized by inhalation of gas to near total lung capacity
- The greater the volume the greater the positive intrathoracic pressure
- Not a critical component
- Cough can be generated with small volumes

# Cough - Physiology Compressive Phase

- Glottis is closed and expiratory effort begins
- Glottic closure maintains lung volume while intrathoracic pressure increases
- High pressures transmitted to the CNS, mediastinum, and the CV, GI, GU, and MS systems

# Cough - Physiology Expiratory Phase

- Glottis opens releasing intrathoracic pressure
- Brief blast of turbulent air flow 12 L/second
- Flow rate decreases, pulmonary pressures decrease, and lung volume falls
- Velocity dependent on degree of compression
- Velocity = Flow / Cross sectional Area

# Cough – Function and Purpose

- Clear the airways
- Innate defense mechanism of protection for the lungs
   Absorption of course has been fuller fatal
  - Absence of cough can be harmful or fatal
- A warning sign of disease
- A detrimental symptom if persistent



## Cough – Differential Diagnosis

- Common Cold
- Bronchiolitis
- Bronchitis
- Asthma
- COPD
- Allergic Rhinitis
- Sinusitis
- Pneumonia

- Inhalation Pneumonitis
- Aspiration
- Cystic Fibrosis
- Congestive Heart Failure
- Foreign Body
- GERD
- Croup
- Other infections

2/15/2021

#### CASE ONE – Is it asthma?



- 9 yr old boy referred to pulmonary clinic for evaluation of chronic cough
- Diagnosed with asthma by PCP and trialed on fluticasone/salmeterol and prn albuterol
- Neither medication helped so family stopped both
- Cough worse at night
- CXR normal
- PPD negative

#### 9 yr old boy with chronic cough

- Family history
- Birth history
  - Full term
  - Normal spontaneous vaginal delivery
  - No complications routine care
- Social history
  - Lives with mom
  - No pets
  - Very active; on soccer team
  - 3<sup>rd</sup> grade



9 yr old boy with chronic cough Review of Systems

- General : Afebrile, no fatigue
- HEENT : No rhinitis, no recurrent ear infections
- Respiratory : Cough, no exercise intolerance, no wheezing
- Cardiac : No murmurs, palpitations or chest pain
- GI : Post tussive emesis, difficulty swallowing
- Skin: No eczema or other rashes
- Neuro : A/B student, no seizures

9 yr old boy with chronic cough

Vitals

Weight 23 kg, Height 132 cm, BMI <5%, Pulse ox 99%

- Physical Exam
- Pulmonary Function Test

	Pre	Post
FVC	60	71
FEV1	59	59
Ratio	87	75
FEF25/75	50	43

9 yr old boy with chronic cough

- Ordered sweat test
- Started lansoprazole
- Monitor bronchodilator use

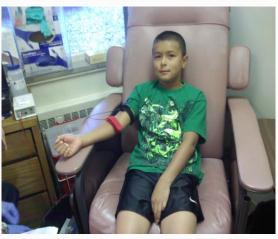

9 yr old boy with chronic cough Follow up 7 months later

- Stopped lansoprazole
- Cough ongoing and worse at night
- No use of bronchodilator or steroids
- Sweat test results : 29 and 28

9 yr old boy with chronic cough

- Weight 25 kg (23 kg previous visit); BMI 13
- Normal physical exam
- Pulmonary function test

	Pre	Post		Pre	Post
FVC	101	89	FVC	60	71
FEV1	65	61	FEV1	59	59
Ratio	59	62	Ratio	87	75
FEF25/75	43	41	FEF25/75	50	43

Started beclomethasone MDI and fluticasone nasal spray; GI referral

9 yr old boy with chronic cough

- 2 weeks later saw GI
- Poor weight gain
- Food getting stuck
- Scheduled for endoscopy the following month

# CASE ONE

<ul> <li>9 yr old boy with chronic cough</li> <li>Followed up 2 weeks later</li> <li>Taking beclomethasone</li> <li>Still coughing at night</li> <li>Weight 24.5 kg (25 kg previou</li> <li>Bilateral expiratory wheezes</li> </ul>	FVC FEV1 Ratio FEF25/75	Pre 90 43 44 21	Post 91 47 48 27
• Clubbing	FVC FEV1 Ratio FEF25/75	Pre 101 65 59 43	Post 89 61 62 41

#### 9 yr old boy with chronic cough

Bronchoscopy and Endoscopy 2 weeks later

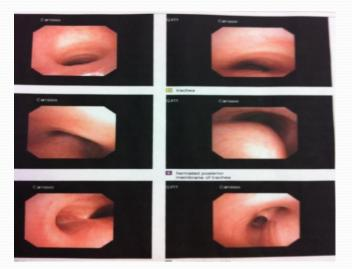

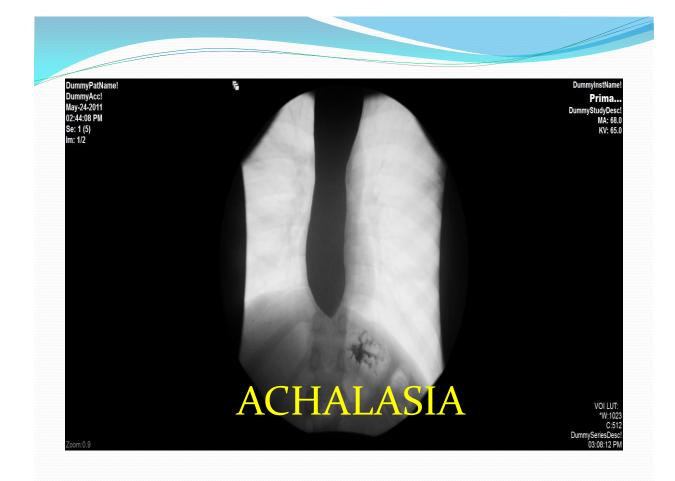

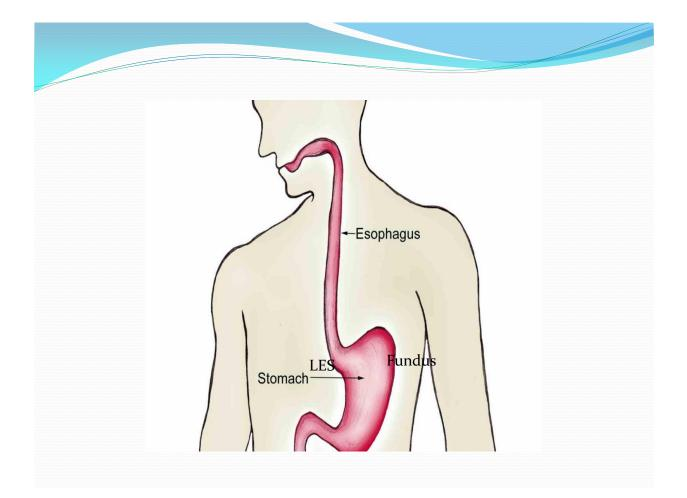

9 yr old boy with chronic cough

- Follow up 3 weeks later
- Using beclomethasone MDI
- Still coughing
- Weight 23.8 kg (24.5 kg previously)
- Pops and crackles on exam
- Digital clubbing
- Pulmonary Function Tests unchanged

- Surgery 6 weeks later
- Heller myotomy
- Dor Fundoplication
- Follow up 6 weeks later
- Weight up to 28.1 kg

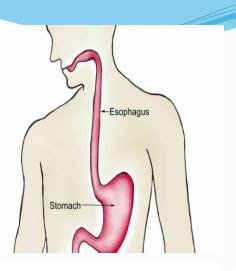

Heller's Myotomy for Achalasia

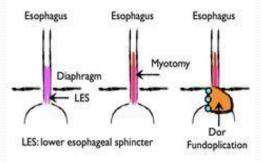

### CASE ONE

#### 9 yr old boy with chronic cough

<ul> <li>No medications</li> <li>Cough completely resolved</li> <li>Weight 29.5 kg</li> <li>Clubbing resolved</li> </ul>	FVC FEV1 Ratio FEF25/75	107 103 88 97	
• Pulmonary Function Test	FVC FEV1 Ratio FEF25/75	Pre 90 43 44 21	Post 91 47 48 27

9 yr old boy with chronic cough

- Now 19 years old
- No follow up visits
- Had ortho appointment in 2018 weight 56.7 kg

# CASE TWO – Is it just a virus?



5 day old infant admitted to general pediatrics service for fever of 103 in May

- Mild cough
- No difficulty breathing, congestion, vomiting, or fussiness
- PMH : 39 wk GA, NSVD, no complications, breastfed
- Social : Lives with both parents and 2 siblings
- Physical Exam : No abnormal findings

5 day old infant with cough

- Seen by PCP on day of admission and was febrile
- Admitted to general pediatrics service for fever to 103
- CBC : 6.79K WBCs with 21% bands
- CRP : 5.9
- Urinalysis and CMP normal
- No chest xray
- Cultures negative



- Continued to have daily cough
- Coughed more after eating
- Cough got worse and developed post-tussive emesis
- Tried sibling's albuterol without relief
- Seen by PCP at age 4 months old (September)
- Had coughing fit with a big mucus plug
- Sent to ER at Children's

- WBC 22.30 (H) • RBCS 4.25 • HGB 9.6 HCT 29.9 • PLATELETs 526 (H) 59.9 (H) • SEGS 34.1 (L) • LYMPHOCYTE MONOCYTE 4.6 • EOSINOPHILS 0.5 • **BASOPHIL** 0.9
- CRP 17.1
- RSV negative
- CMP normal

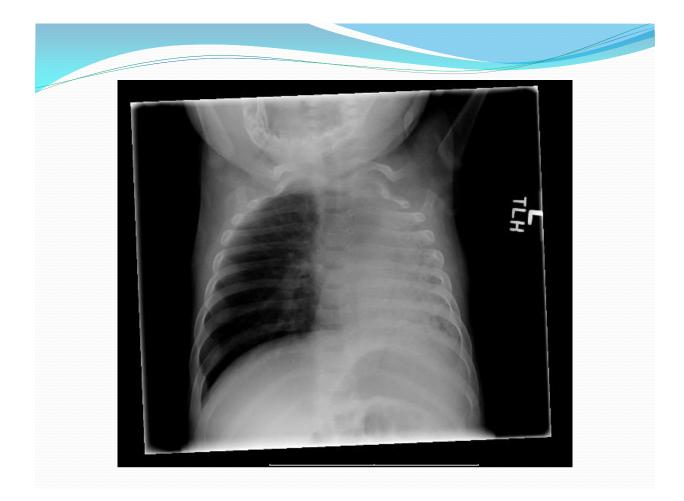

#### **CASE TWO**

- Final result
- Study Result
- INDICATION: Persistent cough.
- **TECHNIQUE:** Frontal and lateral views of the chest are provided.
- •
- **COMPARISON**: No prior studies are available for comparison.
- •
- **FINDINGS**: There is focal consolidation of the left lobe, with associated volume loss. There appears to be mediastinal shift towards the left. Air bronchograms are present within the consolidated lung. The right lung appears hyperinflated. The trachea is midline, which is somewhat atypical in the setting of such significant atelectasis. The stomach appears to be below the left hemidiaphragm indicating no diaphragmatic defect is present. No focal consolidation involving the right lung is seen. Osseous structures are grossly unremarkable.
- •
- IMPRESSION:
- •
- Abnormal chest radiograph. There is focal consolidation of the entire left lung, with air bronchograms. There is an element of volume loss, as the beaut is chifted towards the left. However, the trachea appears midline and there appears to be some possible compression of the left mainstem bronchus tuberculosis, although the regime rung appears normal. Cardiac anomanes such as an anomalous ascending aorta could produce a similar appearance. Echocardiogram or CT may be helpful for further evaluation.

#### **CASE TWO**

#### • Final result

- Study Result
- INDICATION: 3-month-old male with pneumonia. According to the electronic medical record, the patient has cough and congestion since 1 week of age.
- •
- TECHNIQUE: Spiral scans were obtained thorough the chest following the administration of intravenous contrast material. The study was performed at 0003 hours.
- •
- **FINDINGS**: There is diffuse opacification of the left lung with prominent air bronchograms present throughout. The left lung appears small in size, and there is ipsilateral shift of the heart and mediastinal structures. The left main stem bronchus is located inferiorly and appears to arise from the distal esophagus. Only a short, small, blind-ending bronchus is seen extending to the left side from the region of the carina. The right lung is clear. There are areas of adenopathy in the paratracheal, subcarinal and left hilar regions. The left pulmonary artery is very small in caliber. A few scans through the upper abdomen demonstrate abnormal orientation of the kidneys, suggesting horse shoe kidney formation.
- IMPRESSION:
- .
  - 1. Opacification of small left lung. The left main stem bronchus appears to arise from the distal esophagus and the left pulmonary artery is markedly small in caliber. Overall findings most likely represent a foregut malformation.
- - 2. Paratracheal, subcarinal and left hilar adenopathy. This is likely reactive in nature, however, adenopathy related to TB or possibly malignancy cannot be completely excluded.

#### Procedure Type

TTE Complete (Congenital) 2D Color Doppler and Spectral Doppler.

#### Position

Levocardia. Abdominal situs solitus. Atrial situs solitus. D Ventricular Loop. S Normal position great vessels.

#### Veins

Normal systemic venous drainage. 3 pulmonary veins seen entering LA. Left upper pulmonary vein not seen entering LA. Left lower pulmonary vein is hypoplastic.

#### Atrium

Normal right atrial size. Normal left atrial size. Intact atrial septum.

#### AV Valves

Normal tricuspid valve. Normal mitral valve.

#### Ventricles

Normal right ventricle structure and size. Normal right ventricular systolic function. Normal left ventricle structure and size. Normal left ventricular systolic function. Intact ventricular septum. Normal septal motion consistent with normal right ventricular pr.

#### Semilunar

Normal pulmonic valve. Normal tricuspid aortic valve.

#### Vessels

No evidence of coarctation of the aorta. Normal left aortic arch. No patent ductus arteriosus. **The left pulmonary artery appears to be severely hypoplastic with reversal flow.** Normal right pulmonary artery. LPA = 3.2mm. RPA = 8.6mm.

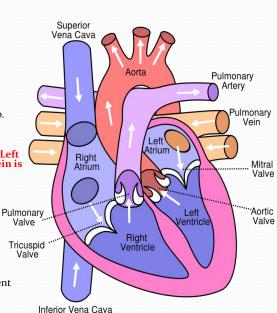



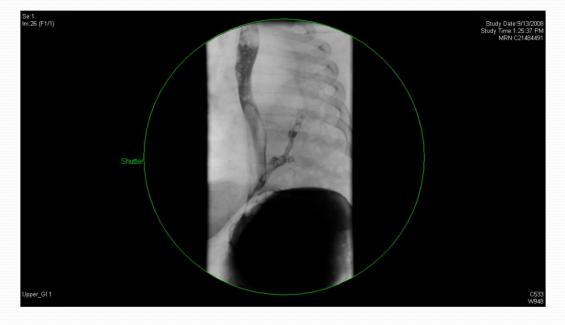

#### CASE TWO

Communicating bronchopulmonary foregut malformation

- Rare congenital anomaly
- Originate as developmental abnormalities of foregut budding of the bronchial tree or GI tract

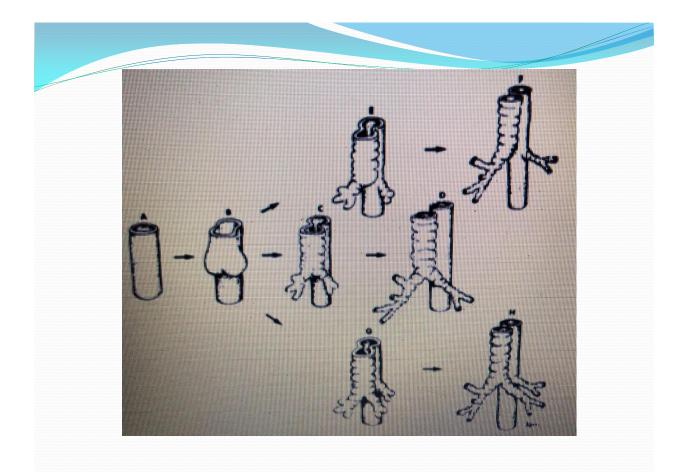

#### CASE TWO

- Went to the OR later that month
- Thoracoscopic pneumectomy with transection of bronchoesophageal fistula
- Discharged home two week later
- Room air
- PO feeding
- At age 2 years had placement of tissue expander in left chest

#### **CASE TWO**

- Now 13 years old
- Active and playful
- Has asthma and takes beclomethasone MDI

FVC Actual	1.74
FVC %	74%
FEV1	0.84
FEV1-%	41%
FEV1/FVC	49%
FEF25-75	20%

2/15/2021

# CASE THREE – Is it cystic fibrosis?

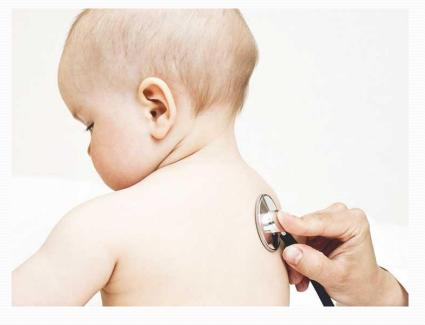

- 2 month old infant presented to the ER on 6/23 with h/o nasal flaring since birth
- At age 2 weeks a CXR was normal
- Started on antibotics, budesonide, and PRN albuterol
- Pulse Ox 95%, RR 38
- Nasal flaring, SS/SC retractions, wheezing
- Echo, EKG, CBC and BMP normal
- CXR with hyperinflation
- Improved with suction and albuterol treatment

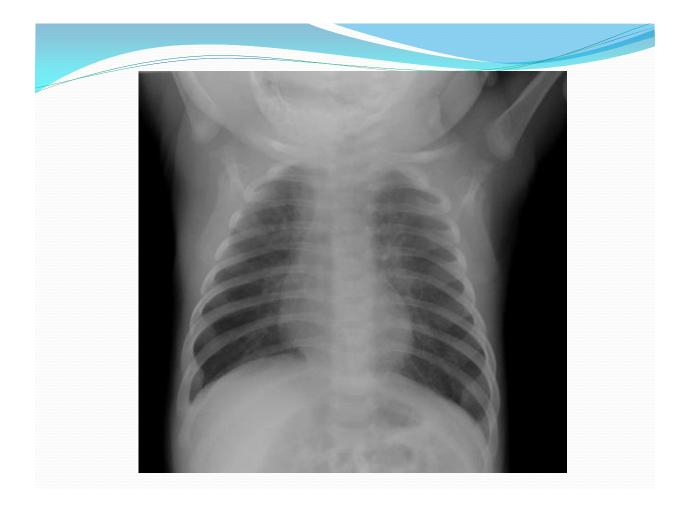

- 2 month old infant returned to the ER 4 days later
- Worsening cough and wheezing
- Pulse ox 97%, RR 60, Temp 102.9
- Improved after suction, levalbuterol, and ipratropium bromide
- Discharged home

- 2 month old returned to the ER 3 days later
- Had seen by PCP the previous day and started amoxicillin
- Pulse ox 100%, RR 40, Afebrile
- Wheezing with retractions
- Treated with 2 albuterol treatments, ipratropium bromide, and racemic epinephrine
- CXR with bilateral pneumonia
- Admitted to the general pediatrics service

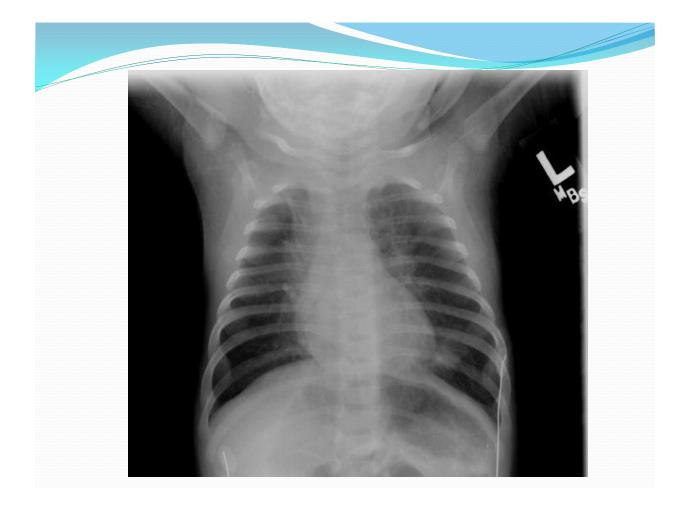

- 2 month old with chronic cough
- No hospital record
- Viral Panel : + parainfluenzae 3; pertussis negative
- Sweat chloride test : 5 in left arm, QNS in right arm

- 2 month old infant with chronic cough
- Presented to pulmonary clinic for evaluation 2 weeks after hospitalization
- Family history : Uncle with asthma, sister with situs inversus, no asthma
- Social history : Lives with both parents, older sister. No pets, daycare, or smokers
- PMH : Born full term, no complications. Immunizations up to date

- ROS : No otitis media, no choking or spitting up with feeds, no chronic rhinits, no foreign body, no hypotonia
- Normal vitals and physical exam
- Felt to be likely reactive airway disease
- Changed from budesonide to fluticasone MDI

#### Case three

- Pulmonary visit 9/14/06 on amoxicillin for bronchitis; coughing and wheezing on exam; no changes
- ER visit 1/21/07 Fever, cough, vomiting. Diagnosed with pneumonia and sent home with amoxicillin. Returned later the same day but able to go home

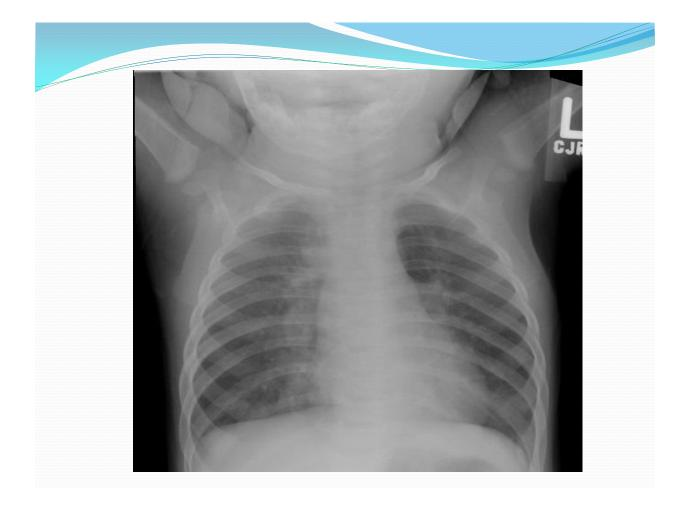

- Lost to follow up
- Pulmonary office visit on 1/11/16
  - Using albuterol once a month
  - Coughing up mucus everyday
  - Cough at night, but able to stay active
  - No daily medications
  - PE with coarse breath sounds
  - CXR with RML atelectasis, ? Bronchiectasis LLL

- Pulmonary Function Testing
  - FVC 72% 79%
  - FEV1 60% 69%
  - Ratio 72% 76%
  - FEF25/75 35% 47%
- Started course of steroids and high dose combination mometasone/formoterol
- Ordered CT scan

- Pulmonary visit 10/18/16 did not get CT scan, PFTs unchanged, now having exercise symptoms – advised to get CT, allegry/immunology testing, and PCD genetics testing
- Five more office visits with no change and diagnostic studies not completed

CT scan completed 12/20/17

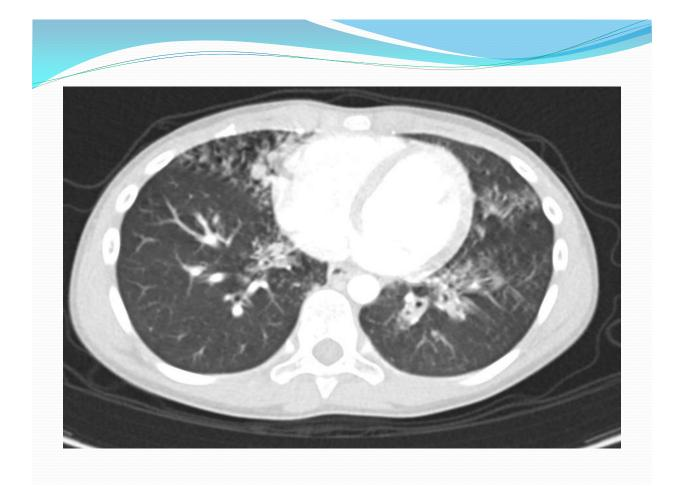

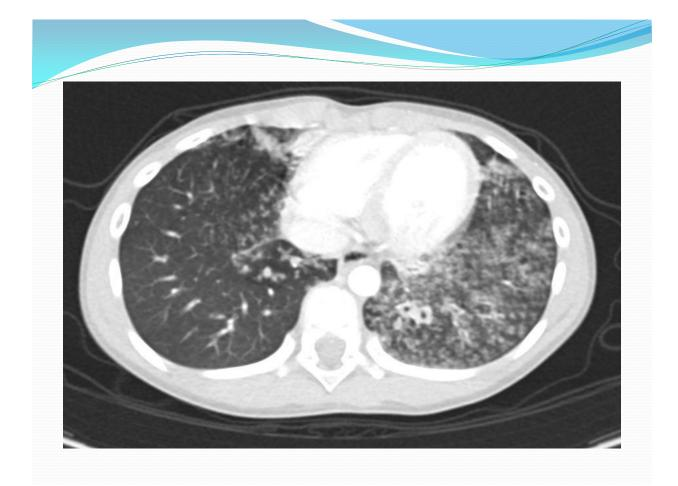

#### Chest CT Results

Bilateral airspace disease in the right middle lobe and left lower lobe with some mild associated bronchiectasis in the left lower lobe. The pattern is indicative of small airway disease. There is no evidence of sequestration or CPAM. Differential considerations include aspiration, or atypical infection (fungal or mycobacterial).

- Pulmonary visit 3/16/18
  - Discussed results of CT
  - Preliminary diagnosis of primary ciliary dyskinesia (PCD)
  - Started on airway clearance
  - Plan for bronchoscopy

#### Bronchoscopy done 2/21/19

Purulent secretions were coming out of medial takeoff of RML. The bronchoscope was then wedged in the RML. Two lavages of normal saline were instilled and then suctioned. Return was yellow and filled with mucus plugs and serosanguinous discharge. The bronchoscope was withdrawn to the level of the carina, and then wedged in the RML. Two lavages of normal saline were instilled and then suctioned, for a total of 40 mL instilled and 15 mL recovered. Return was yellow and filled with mucus plugs and serosanguinous discharge . A ciliary brush biopsy was performed in the trachea x 2.

Respiratory culture

Moderate growth Strep pneumoniae

Heavy growth Haemophilus influenzae beta lactamase negative

- Allergy testing negative
- Immunologic evaluation

Low IgA

Pneumococcal antibody titers non-protective

Ciliary biopsy

Specimen(s) Received: 1: Specimen for electron microscopy- CARINA BRUSHING

Final Diagnosis: Right Carina Brushing: Ciliary ultrastructural abnormalities present including 0

- missing inner dynein arms
- 0 transposition defects 0 acentric central pairs

Microscopic Description:

Microscopic Description: Electron Microscopy (19:EM106): Electron microscopic examination of this sampling of nasal respiratory epithelium reveals the specimen to be of acceptable technical quality and with an adequate number (>50) of favorably oriented cilia available for evaluation. The observed transposition defects, acentric central pairs, and missing inner dynein arms may support a diagnosis of primary ciliary dyskinesia. This particular constellation of cilia abnormalities frequently reflects mutations of CCDC39 or CCDC40\* resulting in inner dynein arm loss and microtubular disarray. Consideration might be given to securing a follow-up specimen, preferably from another site, for demonstration of the universality and permanence of this condition as the features described may also, independently, be seen in reactive/secondary changes which are also observed. observed.

MUN HEALTH C UNC MCLENDON LABORATORIES 121 Manning Drive Chapel Hill, NC 27814 Phone: 384-874-2281 Laboratory Results Report

> Authorizing/Ordering Providents): of in Sec.

let in System

#### **Case Three**

 PCD Genetics Testing Heterozygous for two pathogenic variants in the CCDC<sub>4</sub>o gene consistent with primary ciliary dyskinesia

Aplacular Genetics Report (Final resul	ło	hev	ar Gene	tes.	Report	Fni	read	ŝ
--	----	-----	---------	------	--------	-----	------	---

Autorizing Provider: Pathologist	Not in System Provider Marganel Lynn Gulley, MD	Ordering Provider Collected Received	Not in System Provider 00/01/2019 1045 00/08/2019 1000
Specimens A Roof			

Primary Ciliary Dyskinesia (PCD) Mutation Testing Results REBULTS:

Compound belevoypour for two likely pathogenic variants in the CCDC40 gene: CCDC40: c.2860dupA (p.Aan8E1LynhTer111) (in exon 16 of 20) CCDC40: c.316TdelC (p.Aqr/663G)(fsTer25) (in exon 16 of 30 - see interpretation)

INTERPRETATION

The prevence of two mutations in the CCOC40 game is consistent with a diagnosis of primary citiany dyskinesis (PCD).

This patient is heleszygous for two different variants in the CCDC40 gene, both of which are Busy pathogenic. The CODCLEP Admitting the variant is a single base pair duplication that occurs in soon 15 (of 20) precided to after the reading frame. Although this variant has not been previously reported in affected individuals. It is expected to prometurely transities the recorded protein resulting in loss of function.

The CCDC49 c 3167delC venent is a single base pair delotion that occurs in even 19 (of 20) and is predicted to alter the The ECouver 2 sectem, where is a single case par centron par occurs in each to (or zo) and a precise to allar the reading have, but is not expected to undergo non-ensue and each decay (RED) due to its possion function, however that the gran. Which supporting functional evidence it is under the this visitant impacts protein function, however that been previously reported as performed with respect to PCD in the CEVAr statelase (2) is a here mitigate often downlowen visitar increases and framewhit variants (2.4.5). Therefore his variant is downlow as likely pathogenic. Additional leading of affected and unaffected family members may be hebdul to further characterize both variants identified. in this patient.

#### CONVENTS:

Confidences This panel is adminished to detect -45% of mutations associated with PCD in potents fulfilling send diagnostic orbital. This testing will not detect pane amplifications, translocations, or intensis variants (beyond the 20 notabilities flanking the introtexen ocurrative). Deletons and duplications larger than 25 nucleotides may not be identified. Introde variants butteds the +22 catentical splice store and acceptor sites are only reported if they are known to be identified. Variants predicted to be non-deletational (such as synomymous coding changes and opplication variants) are not reported

# Primary ciliary dyskinesia (PCD)

- Rare disorder inherited via autosomal recessive
- Variable Incidence estimated at 1:4000 to 1:50,000
- Defective movement of cilia in the respiratory tract

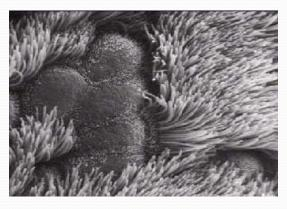

#### Primary ciliary dyskinesia

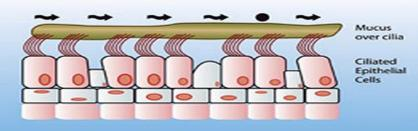

- Recurrent upper and lower respiratory tract infections
- Otitis media, sinusitis, chronic nasal congestion, pneumonia
- Conductive hearing loss
- Male infertility
- Situs inversus in 50% of patients with PCD

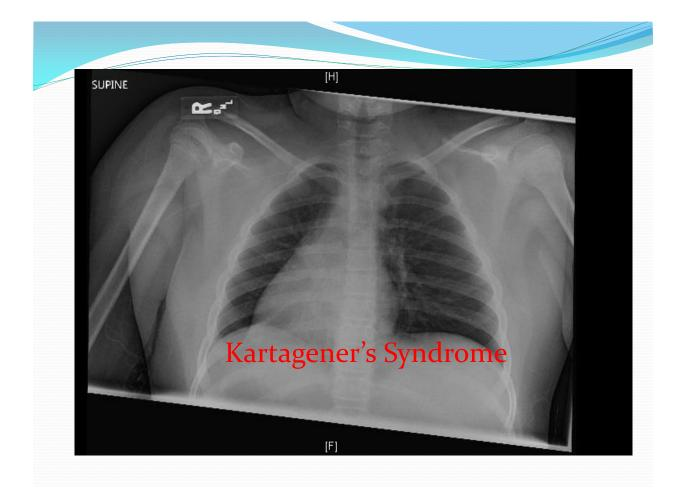

# Diagnosing PCD

At least 2 of 4 of the following :

- 1. Unexplained neonatal respiratory distress in a term infant
- 2. Year round daily cough beginning before 6 months of age
- 3. Year round daily nasal congestion beginning before 6 months of age
- 4. Organ laterality defect

# Diagnosing PCD

- Bronchoscopy with ciliary biopsy
- Electron microscopy evaluation of cilia
- Genetic test showing two mutations known to cause PCD
- Nasal nitric oxide
- High-speed videomicroscopy to assess ciliary beat pattern
- Rule out cystic fibrosis

# **Diagnosing CF**

- Newborn Screening Immunoreactive Trypsinogen (IRT)
- Sweat Chloride Test
- Genetic Testing

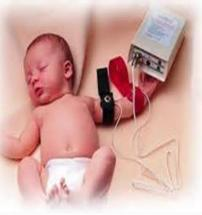

### **Treatment of PCD**

- Chest physiotherapy
- Bronchodilators
- Mucolytics
- Hypertonic saline
- Anti-inflammatories
- Antibiotics



#### References

- 1. Hess, D, Rathkopf, M. Evaluation of Chronic Cough in Children. Pediatrics. November 2009, 124 (Supplement 2) S142; DOI: <u>https://doi.org/10.1542/peds.2009-1870GGG.</u>
- 2. Katz, R, Pitt, R, Kim, D, Wingrove, B. Thoracoscopic pneumonectomy for communicating bronchopulmonary foregut malformation in a 4-month-old child. DOI: <u>https://doi.org/10.1016/j.jpedsurg.2009.11.045</u>.
- 3. Wang C.R., Tiu C.M., Chou Y.H., et. al.: Congenital bronchoesophageal fistula in childhood. Case report and review of the literature. Pediatr Radiol 1993; 23: pp. 158-159. December 5, 2019.
- 4. Oermann, C. Congenital anomalies of the intrathoracic airways and tracheoesophageal fistula. UpToDate. January 2021.
- 5. Spechler, S. Achalasia : Pathogenesis, clinical manifestations, and diagnosis. UpToDate. January 2021.
- 6. Oelschlager, B, Petersen, R. Surgical myotomy for achalasia. UpToDate. April 2020.
- Zariwala, M, Knowles, M, Leigh, M. Primary Ciliary Dyskinesia.<u>https://www.ncbi.nlm.nih.gov/books/NBK1122/</u> January 24, 2007.
- 8. Cohen-Cymberknow, M, et al. Difference in Disease Expression Between Primary Ciliary Dyskinesia and Cystic Fibrosis With and Without Pancreatic Insufficiency. Chest 145 (4), April 2014. 738-744.
- 9. Shoemark, A, et al. ERS and ATS diagnostic guidelines for primary ciliary dyskinesia : similarities and differences in approach to diagnosis