

Common Ocular Pathologies: To Refer or Not to Refer...That Is the Question We Are Family (Medicine) Nancy Reid, DHSc, PA-C, DFAAPA

Review

- External Eye
- Internal Eye
- Physical Exam
 - Refractive Error
 - Presbyopia
 - Myopia
 - Hyperopia

Anatomy of External Eye

Iris

- Pigmented muscle
- Controls amount of light going into retina
- Sphincter Pupillae (inner)
- Dilator Pupillae (outer)
- Pupil
 - Opening in eye
- Limbus
 - Junction of sclera & cornea

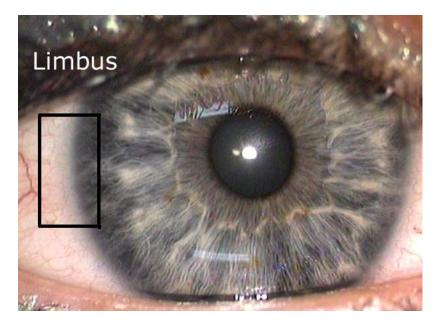

Anatomy of External Eye

- Cornea
 - Clear part of the eye
 - avascular
- Meibomian Glands
 - Secrete oil
 - Keeps tears from evaporating quickly
- Levator Palpebrae
 M.
 - Elevates lids
 - CN III
- Orbicularis Oculi M.
 - Around eyelids
 - Closes eyelids
 - CN VII

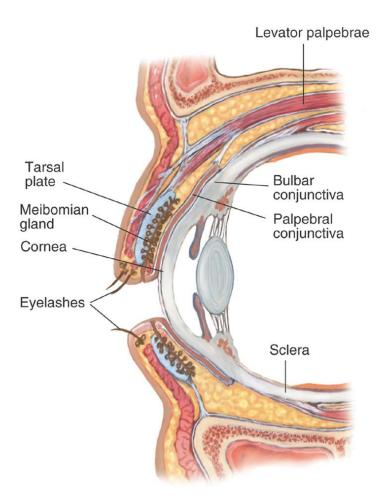

Sagittal Section of Anterior Eye With Lids Closed

Copyright @ 2007 Lippincott Williams & Wilkins. Instructor's Resource CD-ROM to Accompany Biddley's Bates' Guide to Physical Examination and History Taking, ninth edition.

Anatomy of External Eye

Lacrimal Apparatus

- Lacrimal Gland
 - Reflexive tearing
- Puncta
- Canaliculi
- Lacrimal Sac
- Nasolacrimal Duct
- Accessory tear glands
 - Eyelid
 - conjunctiva

Lacrimal gland (within the bony orbit)

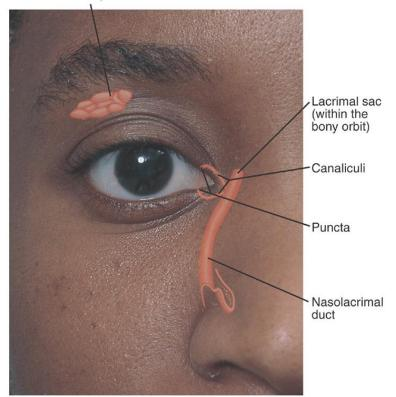

The Eye

Copyright @ 2007 Lippincott Williams & Wilkins. Instructor's Resource CD-ROM to Accompany Bickley's Bates' Guide to Physical Examination and History Taking, ninth edition.

Anatomy of Eye

Extraocular Muscles/Cranial Nerve Innervation

- Superior rectus (CN 3)
- Inferior rectus (CN 3)
- Medial rectus (CN 3)
- Lateral rectus (CN 6)
- Superior Oblique (CN 4)
- Inferior Oblique (CN 3)

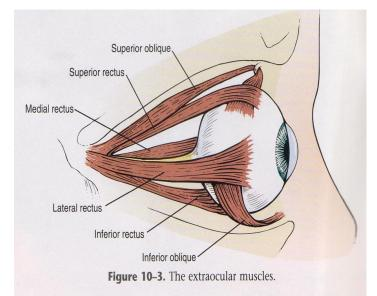

- CN 3 med rectus, inf rectus, sup rectus, inf oblique
- CN 4 sup oblique
- CN 6 lat rectus

Review

- Cranial Nerves of the Eye
 - CN 3- Opens the eye~ levator palpebrae; Pupil constriction
 - CN 7- Closes the Eye; tear production
 - CN 2- Transmits visual information from retina to the brain
 - LR6SO4R3
- Oblique muscles are named for where they are attached on the eye....not how they move the eye.
- If it involves the lid or pupil and the eye is down and out, it is CN 3.

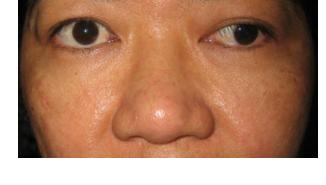

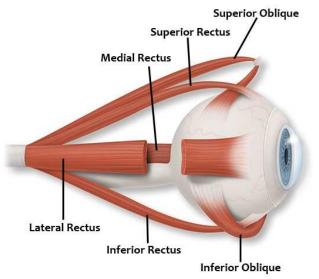

Extraocular Muscles

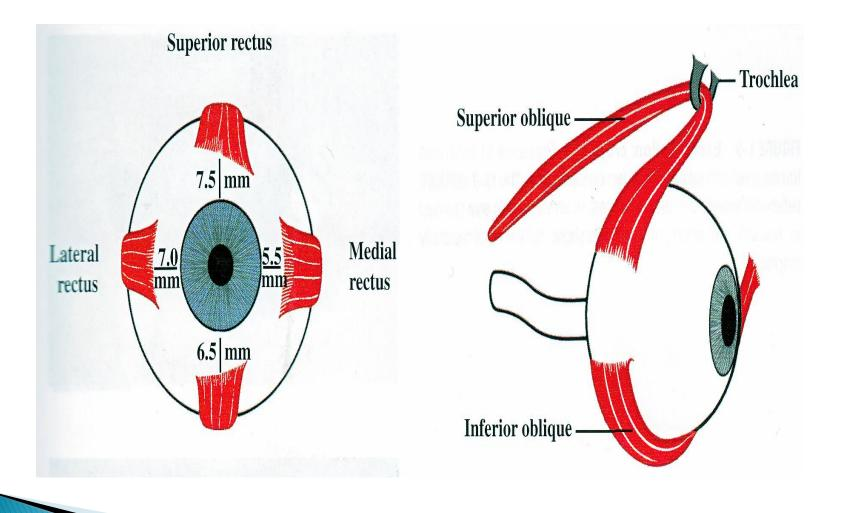

Anatomy of Eye

<u>Circulation of Aqueous</u> <u>Humor</u>

- Ciliary Body
- Posterior Chamber
- Through pupil
- Anterior Chamber
- Trabecular Meshwork
- Canal of Schlemm
- Circulation

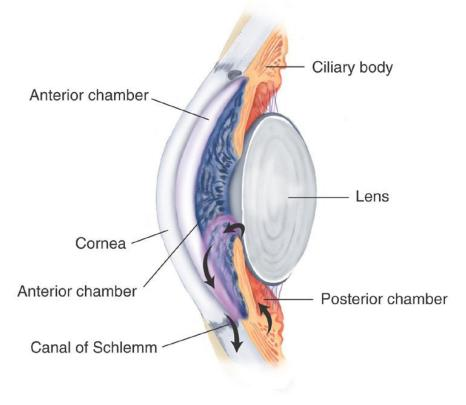

Circulation of Aqueous Humor

Copyright @ 2007 Lippincott Williams & Wilkins. Instructor's Resource CD-ROM to Accompany Bickley's Bates' Guide to Physical Examination and History Taking, ninth edition.

Internal Eye Anatomy

Retina – inner layer, senses light Vitreous Humor– gel inside the eye Optic Disc (1.5 mm diameter) Posterior pole of retina, yellowish/ pink Head of optic nerve, central retinal vein & artery Physiologic Cup Center of optic disc 30% of disc diameter Macula – no vessels, keenest vision

Fovea - center of macula (cones)

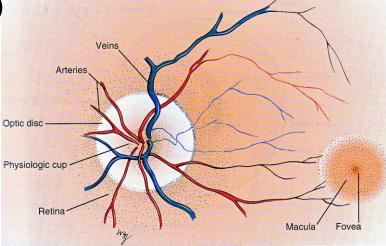

Internal Eye Anatomy

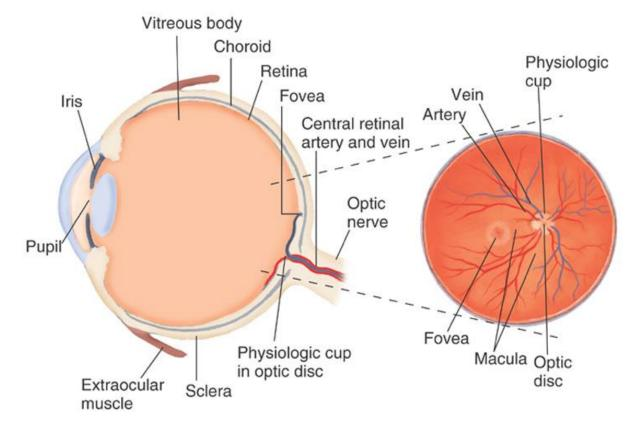

Cross Section of the Right Eye From Above Showing a Portion of the Fundus Commonly Seen With the Ophthalmoscope

Copyright © 2007 Lippincott Williams & Wilkins. Instructor's Resource CD-ROM to Accompany Bickley's Bates' Guide to Physical Examination and History Taking, ninth edition.

Dilation of the Eye

Used for best visualization of posterior eye

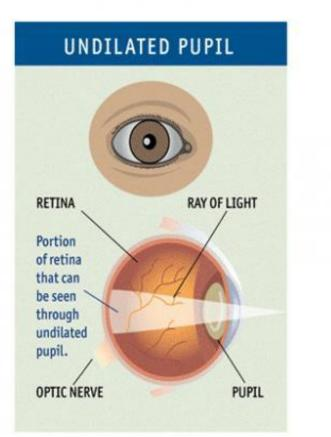

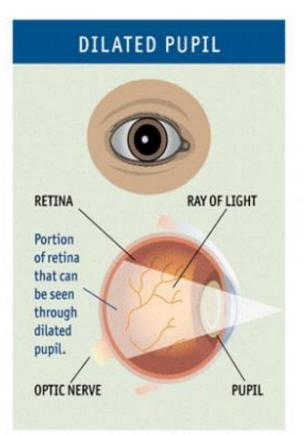

Physical Exam

- Visual acuity
 - With and without correction
 - Near and Far Vision
- Inspection
- Pupil function
 - Inspection
 - Reaction to Light
 - Near Reaction (AKA. Accommodation)
 - PERRLA
- Ocular motility
 - Extraocular Movements (EOMs)
 - EOMI
 - Convergence
 - Cover/Uncover test *
 - Cover/Cross-Cover test *
 - Hirschberg test *
- Visual fields testing
- Anterior chamber test
- Fundoscopic exam (includes red reflex)

<u>Emmetropia</u>

- Condition of the normal eye
- Vision perfect
- Parallel light rays fall on retina

<u>Presbyopia</u>

- Lens becomes hardened w/ age (after 40 yrs.)
- Lens is less pliable
- Progressive decrease in near vision
- Decrease in accommodation

<u>Myopia</u>

- Difficult seeing far away
- Near-sighted
- Light rays focus in front of the retina
- Distance image is blurred
- Eye is "too long"



<u>Hyperopia</u>

- Difficulty seeing close up
- Far-sighted
- Light rays focus behind the retina
- Close image is blurred
- Eye is "too short"
- Cornea is flat



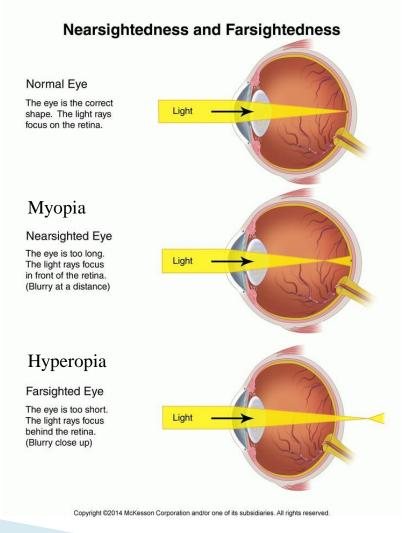

<u>Astigmatism</u>

- Error in focusing ability of eye
- Light is not uniformly focused in all directions
- Caused by unequal curvature of the front surface of the cornea (not spherical)



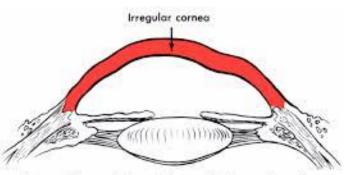

Astigmatism results most frequently from an irregular cornea. The cornea may be only slightly flattened horizontally, vertically, or diagonally to produce distortion of vision. The compensating shape of the lens largely nullifies the irregularities of the cornea.

Eyelid Disorders

- Blepharitis
- Chalazion
- Hordeolum
- Ectropion
- Entropion



Blepharitis

- Common chronic bilateral inflammation of the lid margins
 - Eyelid skin, eyelashes, & glands
- E: ulcerative, staphylococcal or seborrheic
- S/Sx: irritation, burning & itching, redrimmed eyes & scales on lashes
- Tx:
 - Exfoliated with baby shampoo
 - Anti-staph antibiotic ointment
 - Bacitracin
 - Erythromycin

Blepharitis

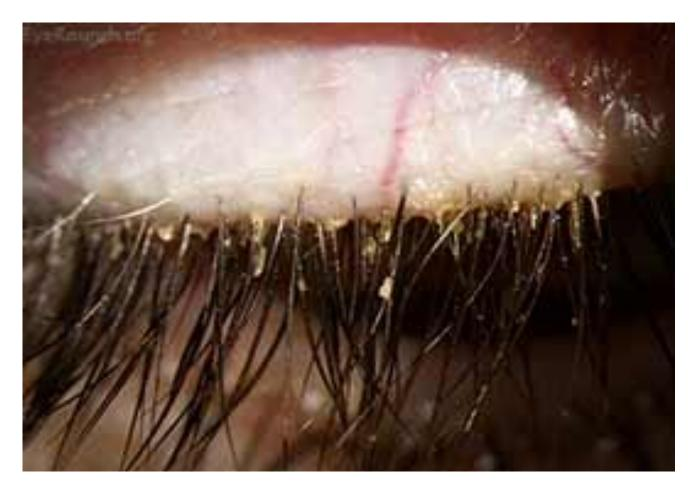

Hordeolum

- Acute inflammation typically due to Staphylococcal abscess
 - S/SX:
 - Localized, red, swollen, acutely tender area on either the upper or lower lid
 - Internal- points inward and inflammation of meibomian gland
 - External- seen on lid margins
 - TX:
 - Warm compresses
 - Antibiotic ointment
 - Bacitracin
 - Erythromycin
 - I&D if no resolution with conservative tx

Hordeolum

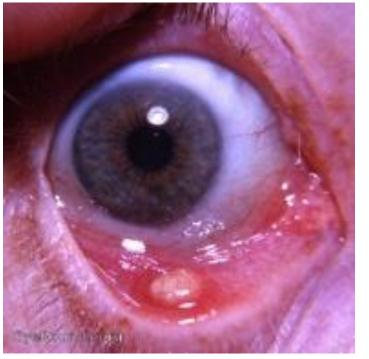

EyeRounds.org

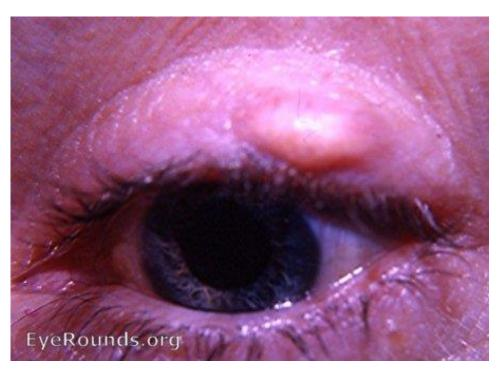

Chalazion

- Chronic granulomatous inflammation of the Meibomian gland
- S/Sx: nontender, hard swelling on the upper or lower lid
- Tx:
 - Warm Compresses
 - +/- intralesional steroids
 - Incision and Curettage

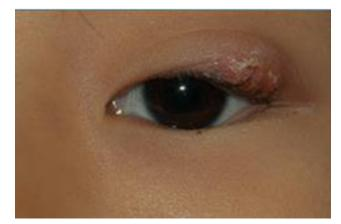

Chalazion

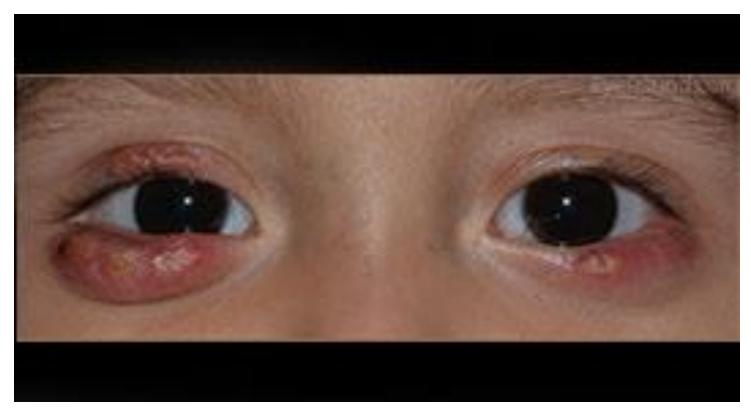

Entropion

- Inward turning of eyelids (typically lower)
- Seen in older people as a result of laxity of the lid fascia
- May follow extensive scarring of the conjunctiva and tarsus → contracture of tissue
 Tx:
 - Surgery if causing corneal abrasions
 - +/- Botulinum toxin injections for temporary fix

Entropion

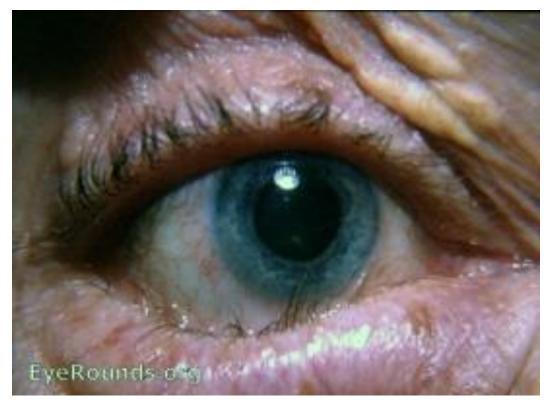

Ectropion

- Outward turning of the lower lid
- Common in elderly
- Seen as a complication of lower blepharoplasty
- S/Sx: causes excessive tearing, exposure keratitis, cosmetic deformity
- Tx: artificial tears surgery→ tighten lid muscles

Ectropion

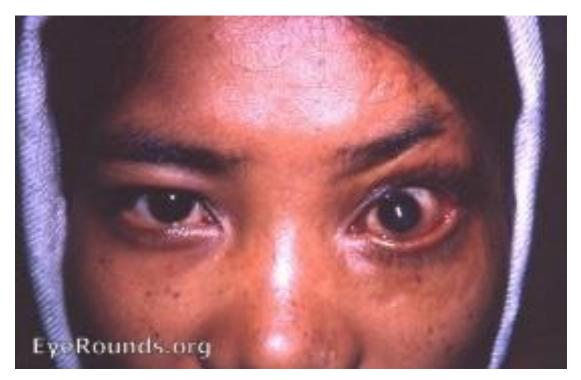

Lacrimal Disorders

Dacryocystitis

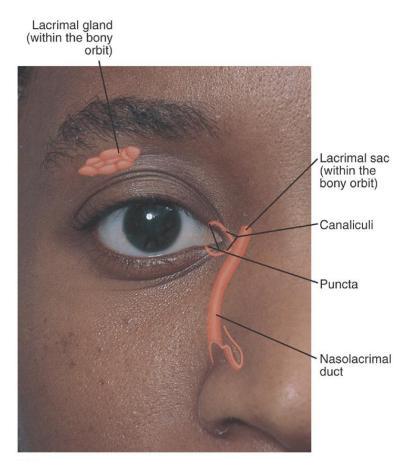



Copyright @ 2007 Lippincott Williams & Wilkins. Instructor's Resource CD-ROM to Accompany Bickley's Bates' Guide to Physical Examination and History Taking, ninth edition.

Dacryocystitis

- Infection of lacrimal sac due to obstruction of the nasolacrimal system
- Unilateral
 - Congenital
 - Acquired- F>M; > 40 years old
- E:
 - Acute- Staph aureus & ß-hemolytic streptococci
 - Chronic- Staph epidermidis, anaerobic streptococci, candida albicans

Dacryocystitis

- S/Sx: pain, swelling, TTP over lacrimal sac area
 - Purulent matter may be expressed
- Tx:
 - Medical
 - Systemic antibiotics
 - Surgical
 - Adults- dacryocystorhinostomy
 - fistulization of the lacrimal sac into the nasal cavity
 - Peds- balloon dilation or probe

Dacryocystitis

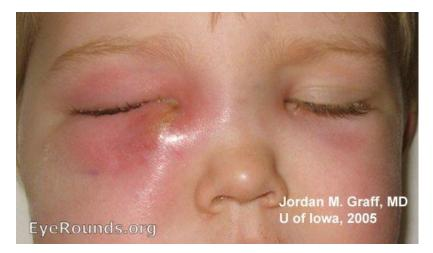

EyeRounds.org

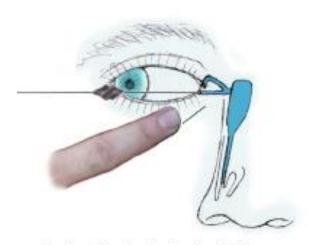

Horizontal path of a Lacrimal Probe

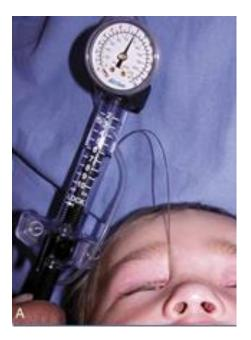

Infectious Orbit Disorders

Periorbital Orbital CellulitisOrbital Cellulitis

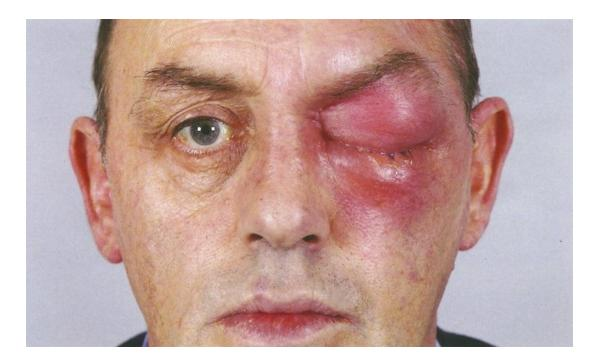

Periorbital Cellulitis

- Hx: break in the skin around the eye, infected chalazion, extension of conjunctivitis or sinusitis
- S/Sx: erythema, edema, discharge, teary eye, fever, reduction of vision
- Usually seen in those under age 2
- E:
 - Pre-septal infection
 - S. aureus
 - S. pneumonia
 - Streptococci
 - MRSA is on the rise
 - Invent of vaccine for *H. influenzae* has decreased incident

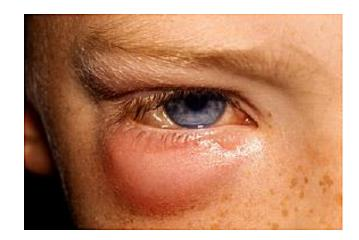

Periorbital Cellulitis

- Imaging:
 - CT scan is often needed to differential periorbital cellulitis from orbital cellulitis
 - no fat stranding of orbital contents
 - no involvement of the EOM
 - eyelid swelling
 - no proptosis

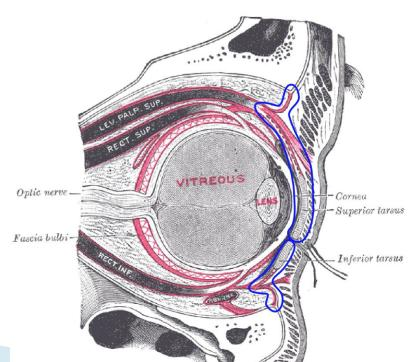

Periorbital Cellulitis

Tx:

- Outpatient antibiotic treatment
- Hospitalize children younger than 1 year or critically ill appearing
- Antibiotic: targeted as cause of causative agent
- Children younger than 4 may need IV antibiotic
- If outpatient therapy fails to show improvement after 24 to 48 hours:
 - patients should be hospitalized with broad-spectrum antibiotics
 - CT scan
 - Surgical consultation should be considered for possible incision and drainage.

Orbital Cellulitis

- S/Sx: abrupt onset of fever, proptosis, pain with and restriction of EOM, edema and erythema of lid
- Usually seen in kids
- ► E:
 - infection of paranasal sinuses
 - S. pneumoniae
 - H. influenzae
 - S. aureus
- Tx:
 - Urgent referral
 - IV antibiotics
 - Prevent spread to cavernous sinus, meninges, and brain

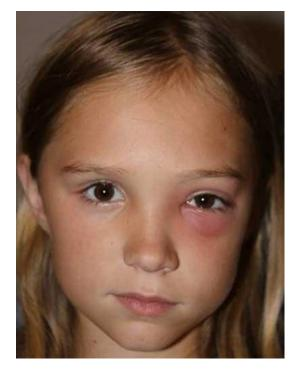

Orbital Cellulitis

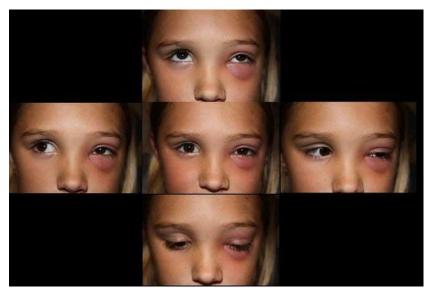

EyeRounds.org

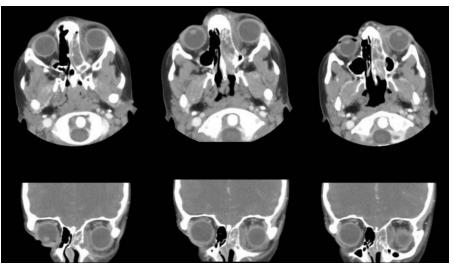

EyeRounds.org

Periorbital vs. Orbital Cellulitis

Periorbital vs. Orbital Cellulitis

FACTORS	PERIORBITAL (PRESEPTAL)	ORBITAL (POSTSEPTAL)
Pathogenesis	Trauma or bacteremia	Sinusitis
Age (mean)	21 months	12 years
Clinical findings	Periorbital induration, erythema, warmth, tenderness	Proptosis, chemosis, ophthalmoplegia, decreased visual acuity
Bacteria	Trauma: <i>Staphylococcus aureus</i> , group A Streptococcus	S. pneumoniae, nontypeable Haemophilus influenzae, Moraxella catarrhalis, group A Streptococcus, Staphylococcus aureus, anaerobes
	Bacteremia: Streptococcus pneumoniae	

Normal Preseptal Cellulitis

Orbital Cellulitis and Its Complications

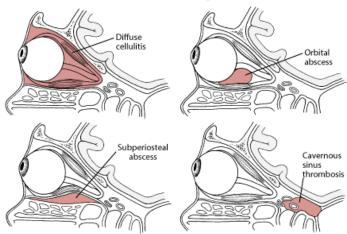

Adapted with permission from Givner LB. Periorbital versus orbital cellulitis. Pediatr Infect Dis J 2002;21:1158.

Comparison Photos

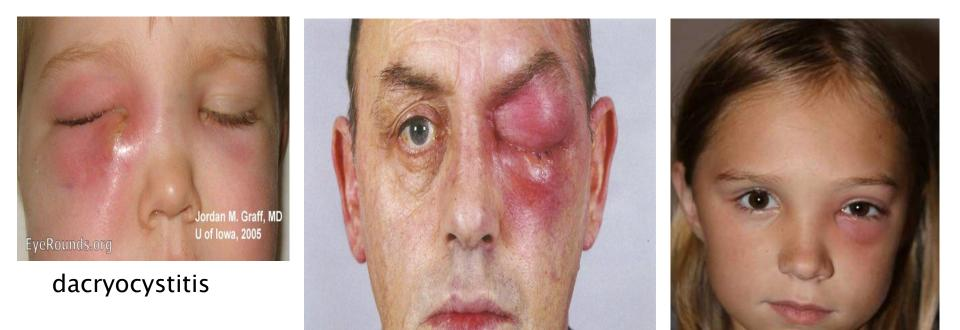

Periorbital Cellulitis

Orbital Cellulitis

Whose eye looks worse? Who presents looking more ill?

Traumatic Disorders

- Subconjunctival Hemorrhage
- Corneal Abrasion
- Foreign Body
- Hyphema

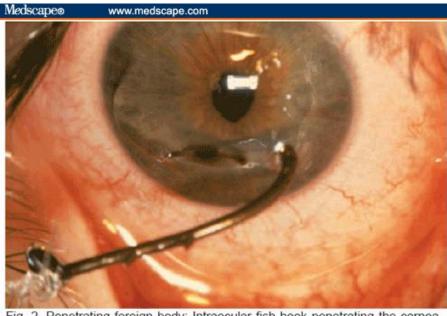

Fig. 2. Penetrating foreign body: Intraocular fish hook penetrating the cornea. Source: Comp Ophthalmol Update © 2007 Comprehensive Ophthalmology Update, LLC

Subconjunctival Hemorrhage

- Does not affect vision
- Minimal symptoms
- > Pt. gets a lot of attention
- Stops at limbus
- Tx: Do Nothing

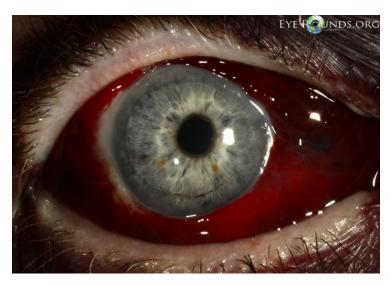

Corneal Abrasion

- Scratch on the cornea
- S/Sx: redness, tearing; FB sensation
- Exam:
 - Evert lid
 - Slit lamp with fluorescein dye
- Tx:
 - Broad-spectrum antibiotic gtts or ointment
 - trimethoprim/polymyxin B
 - Contact lens wearers- must cover for pseudomonas
 - gentamicin
 - tobramycin
 - ciprofloxacin

Corneal Abrasion

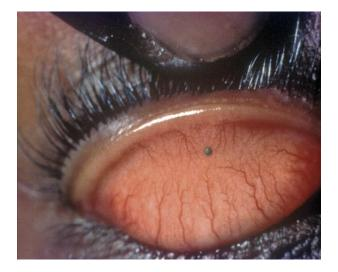

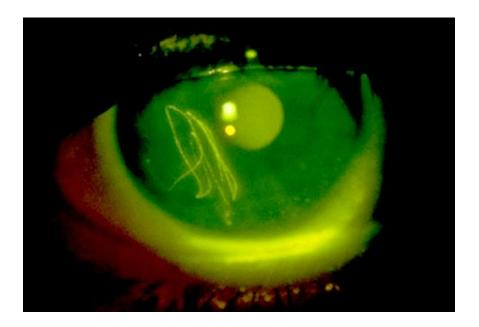

Foreign Body (Corneal/Intraocular)

- Fluorescein stain if not able to see with blind eye
- Inspect under the lids
- Remove with sterile wet cotton-tipped applicator
- Steel foreign bodies leave a rust ring and needed removal by ophthalmologist
 - Polymyxin-bacitracin ophthalmic ointment
 - F/U examine 24 hours later
- Intraocular FB gets emergent referral to ophthalmology

Foreign Body

Corneal

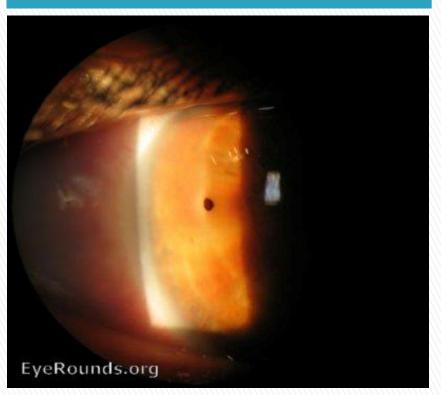

EyeRounds.org

Intraocular

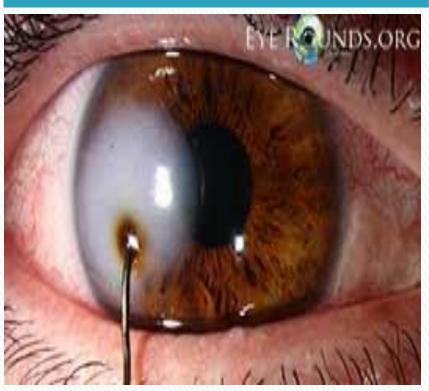

EyeRounds.org

Hyphema

- Blood in the anterior chamber
- caused by eye trauma
 - sports injuries, home/work accidents, falls
- S/Sx: pain, photophobia, blurred vision
- Tx:
 - Emergent referral to ophthalmology
 - Medical
 - topical cycloplegics/corticosteroids
 - a rigid shield
 - activity restriction (quiet ambulation)
 - Surgery:
 - presence of corneal blood staining
 - dangerously î IOP despite maximum tolerated medical therapy

Hyphema

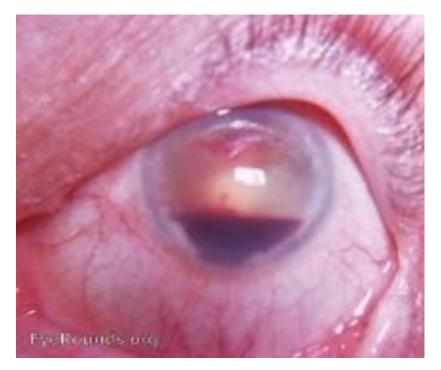

EyeRounds.org

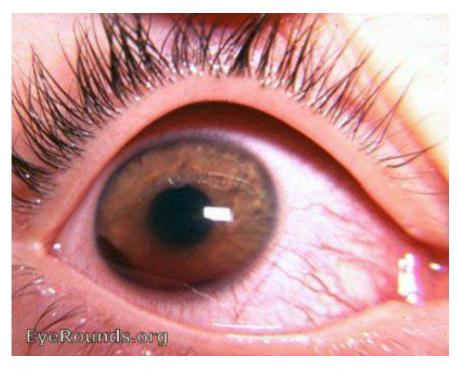

Conjunctival Disorders

- Viral
- Bacterial
 - Gonococcal
 - Chlamydial
- Allergic

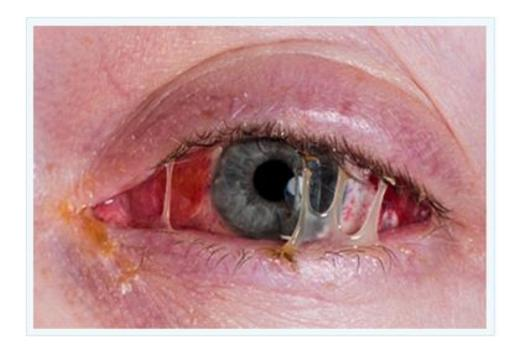

Conjunctivitis

- MC eye disease
 - Acute or Chronic
- Most cases are due to
 - Viral
 - Bacterial (including gonococcal & chlamydial)
- Mode of transmission for infectious conjunctivitis
 - Fingers
 - Towels
 - Handkerchiefs
- Must be differentiated from the dangerous
 - Acute uveitis, acute glaucoma, corneal disorders

Viral Conjunctivitis

- MC common cause: adenovirus
- Bilateral disease w/ copious, watery discharge
- Preauricular lymphadenopathy common
- Infection spreads easily
 - Contaminated swimming pools
 - Eye clinics
- Sx can last 10-14 days
- Tx:
 - Supportive- cold compresses
 - Antihistamine decongestant drops OTC

Viral Conjunctivitis

Figure 1: External Photographs. Red eye (OS>OD) with crusting on the lashes.

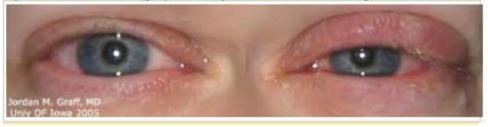

Figure 2: Slit Lamp Photos OS

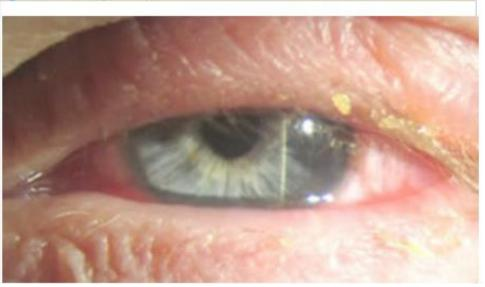

Bacterial Conjunctivitis

- MC bacterial causes
 - Staphylococci
 - Methicillin-resistant *S aureus* (MRSA)
 - Streptococci (*S pneumoniae*)
 - Haemophilus
 - Pseudomonas
 - Moraxella
- Copious, purulent discharge
 - Hyper-purulent discharge→ culture for gonococcal infection

Bacterial Conjunctivitis

Treatment

- Erythromycin 5mg/g ophthalmic ointment
 - 0.5 inches ribbon QID (5–7 d)
- Trimethoprim-polymyxin B 0.1%- 10,000 units/ml ophthalmic drops
 - 1–2 gtts QID (5–7 d)
- Ofloxacin 0.3% ophthalmic drops
 - 1-2 gtts QID (5-7 d) *Contact lens wearer
- Ciprofloxacin 0.3% ophthalmic drops
 - 1-2 gtts QID (5-7 d) *Contact lens wearer

Gonococcal Conjunctivitis

- Usually acquired through contact with infected genital secretions
- Ophthalmologic emergency
 - Due to corneal involvement may lead to perforations
- Treatment
 - Single 1g does of IM ceftriaxone
 - Azithromycin 1 g orally
 - Topical antibiotics (erythromycin and bacitracin) may be added
- Screen for other sexually transmitted diseases
- Routine treatment for chlamydial infection is recommended

Chlamydial conjunctivitis

Two types

- Trachoma
- Inclusion conjunctivitis

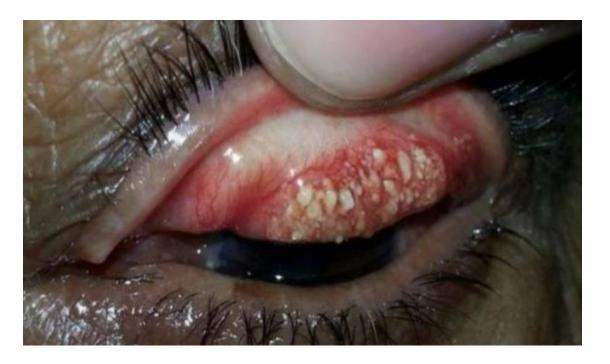

Inclusion Conjunctivitis

- Caused by to contact with genital tract secretion
- Hx: new sex partner in preceding 2 months
- E: Chlamydia trachomatis serotypes D-K
- ► S/SX:
 - Acute redness- usually unilateral
 - Purulent discharge
 - Follicular conjunctivitis with FB sensation
 - Healing leaves no sequelae
- Tx:
 - Adults- oral azithromycin 1g
 - Newborns- antibiotic ointment and IV antibiotics
 - Can cause blindness in newborns

Allergic Conjunctivitis

- Benign, occurring in late childhood or early adulthood
- S/Sx:
 - Itching, redness, stringy discharge, photophobia, and visual loss
 - Chemosis
 - "Cobblestone" papillae
- Tx:
 - Ophthalmic solutions that include antihistamines, mast cell stabilizers, and eosinophil inhibitor activity
 - Oral antihistamines

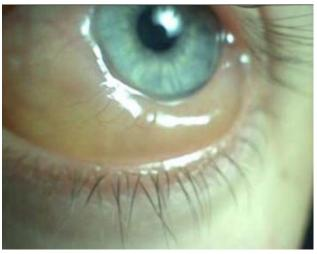

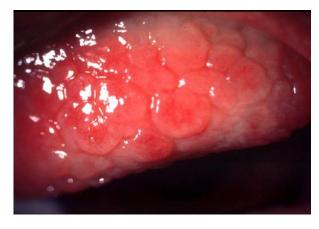

Conjunctivitis

Etiology	Conjunctival Response	Preauricular Lymphadenopathy	Discharge
Bacterial	Intense diffuse hyperemia, papillae	Occasional	Copious purulent
	Moderate diffuse hyperemia, papillae	Unusual	Purulent- mucopurulent
	Low-grade hyperemia, mixed follicles/papillae	Unusual	Mucopurulent
Viral	Diffuse hyperemia, petechial hemorrhages, follicle	Common	Serous, serous- mucoid, or mucopurulent
	Diffuse hyperemia, follicles	Occasional	Serous-mucoid
Allergic	Mild hyperemia, mixed papillae/follicles	Unusual	Mucoid
	Tranta's dots – limbal Giant papillae – tarsal	Unusual	Ropey mucoid
	Giant papillae	Unusual	Mucoid
Chlamydial	Diffuse hyperemia, giant follicles, predominantly inferiorly	Occasional	Mucoid

Anterior Eye Disorders

- Hypopyon
- Pterygium
- Pinguecula
- Cataract
- Keratitis
- Corneal Ulcer
- Episcleritis
- Scleritis

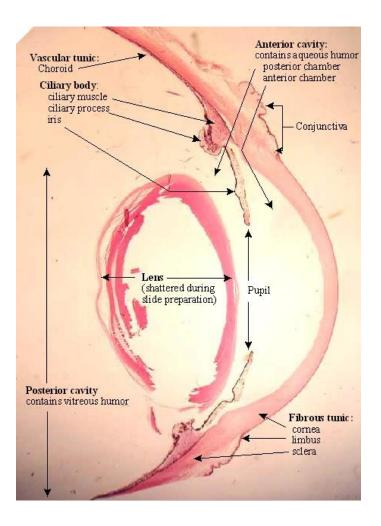

Hypopyon

- Pus in the anterior chamber
- Infections of the iris and the uvea can be caused by both systemic as well as local conditions
- Causes:
 - TB, HSV, Lyme disease, MS, chickenpox, psoriatic arthritis
- TX:
 - Tx underlying cause

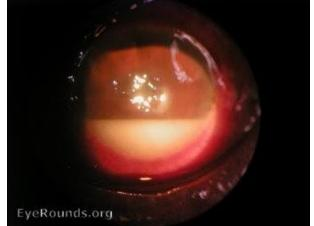

Pterygium

- Fleshy, triangle of tissue encroaching on the cornea
- Associated with sun, wind, sand, & dust exposure
- Fairly common in SW USA
- Tx: only treated if it affects vision \rightarrow surgery

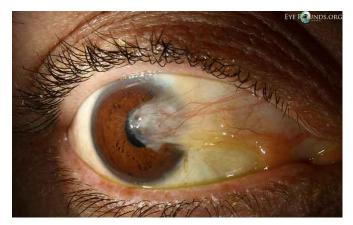

Pinguecula

- Yellow elevated nodule on either side of the cornea (MC- nasal side)
- Common in person over age 35
- Pinguecula rarely grow but inflammation may occur
- Tx: artificial tears or short courses of topical NSAIDS

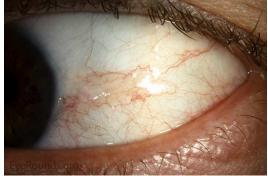

Pinguecula

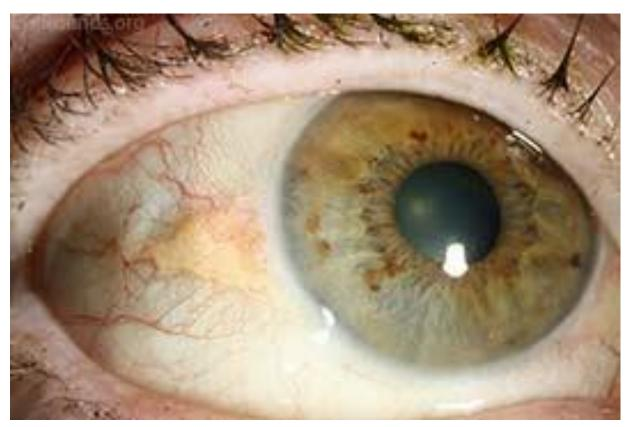

Cataract

- Lens opacities causing blurred vision & gradual visual loss without pain/redness
- E: û age (senile cataracts is MC), congenital due to rubella or CMV
- RF: smoking, corticosteroid use
- S/Sx: gradual visual loss & white pupil
- Tx: surgery
 - Ultrasonic fragmentation
 - Replacement of intraocular lens (IOL)

Cataract

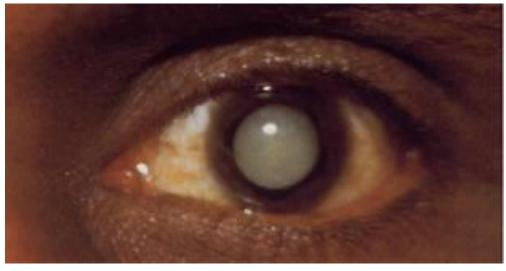

EyeRounds.org

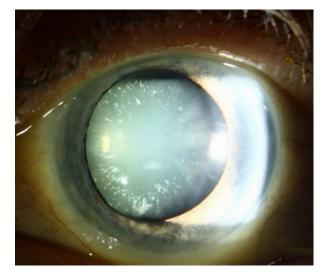

Bacterial Keratitis

- Usually aggressive & often due to prolonged contact wearing or corneal trauma
- Caused by Pseudomonas, Strep, Staph, & Moraxella
- S/Sx: eye pain, redness, cornea is hazy usually with a central ulcer, +/- hypopyon
 Dx: - gram stain or culture
- Dx: + gram stain or culture

Tx:

EYE FOINDS.ORG

EyeRounds.org

- Gm $+ \rightarrow$ cephalosporin gtts
- Gm \rightarrow fluroquinolone or aminoglycoside gtts

Viral Keratitis

- Herpes simplex keratitis
- Herpes zoster ophthalmicus

Herpes Simplex Keratitis

- Corneal ulcer caused by HSV
- S/Sx: foreign-body sensation, light sensitivity, redness and blurred vision
- Dx: Dendritic ulcer seen with fluorescein examination
- Tx: acyclovir ointment
- NEVER NEVER Steroids

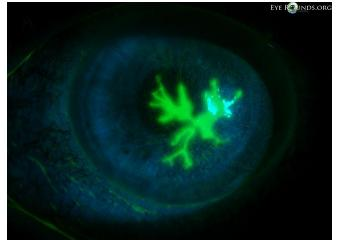

Herpes Zoster Ophthalmicus

- Occurs when varicella-zoster virus is reactivated in ophthalmic division of CN V
- Represent ¼ of all cases of herpes zoster
- Pt present with periorbital vesicular rash
- Permanent sequelae:
 - chronic ocular inflammation
 - loss of vision
 - debilitating pain

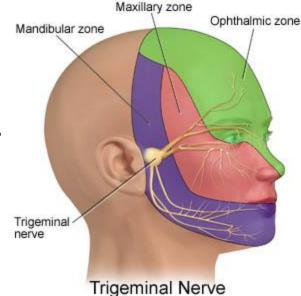

Herpes Zoster Ophthalmicus

► HX

- Influenza-like fatigue, malaise, and low-grade fever that lasts up to one week before rash appears
- Pain and tingling preceding rash

► S/Sx

- Periorbital vesicular rash
- Hutchinson's sign
- Unilateral symptoms
- Keratitis
- Uveitis
- ↑IOP

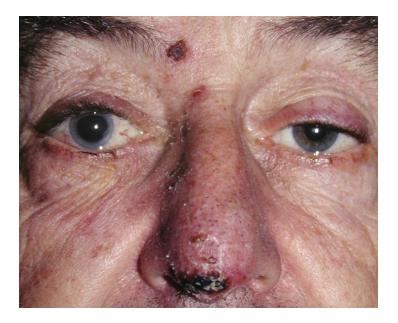

Herpes Zoster Ophthalmicus

► TX:

- Start antiviral medication within 72 hours after the appearance of the rash reduces ocular involvement
 - Acyclovir 800mg 5 x a day

or

Valacyclovir 1g TID

or

- Famciclovir 250–500mg TID
- If complicated by anterior uveitis topical corticosteroids and cycloplegics must be added

Fungal keratitis

- Most commonly seen in:
 - After corneal injury involving plant material or in agricultural setting
 - Eyes with chronic ocular surface disease
 - Increasingly in contact lens wearers
- Cornea will have multiple stromal abscesses with relatively little epithelial loss
- Must get corneal scrapings and cultured on media suitable for fungi
- Dx is often delayed
- Tx:
 - Topical antifungal preparations
 - Systemic imidazole
 - Corneal grafting is often required

Fungal Keratitis

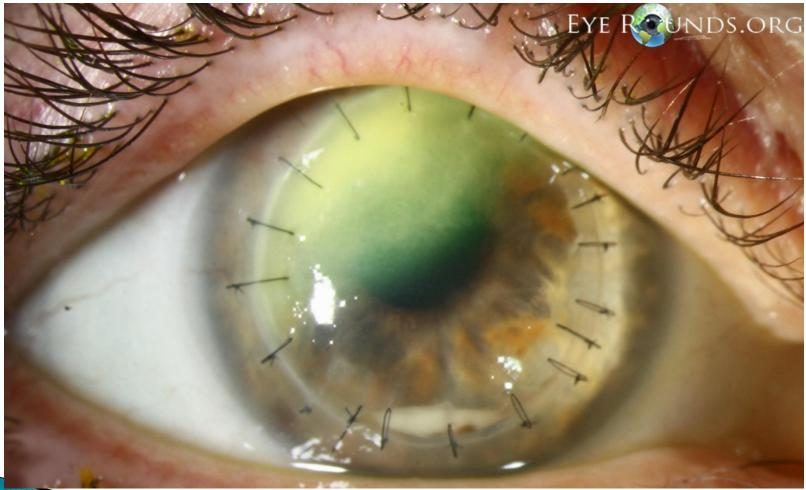

Fungal Keratitis

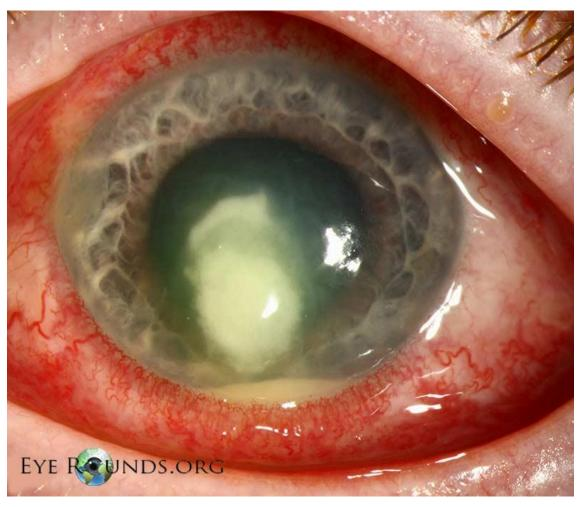

Acanthamoeba Keratitis

- Common among contact lens wearers
- Caused by *Acanthamoeba*
- S/Sx:
 - Pain, blurred vision, photophobia, excessive tearing, and FB sensation
- ► RF:
 - Storing and handling contacts improperly
 - Using tap water
 - Swimming, showering, or hot tub use in contacts

Acanthamoeba Keratitis

Dx:

- Using corneal scraping
- Confocal microscopy

Tx:

- Topical biguanides probably the only effective primary treatment
- Systemic NSAIDS
- Corneal grafting may be needed

Acanthamoeba Keratitis

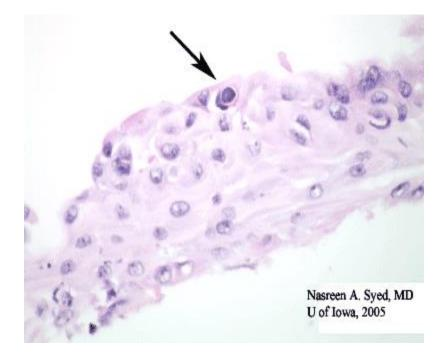

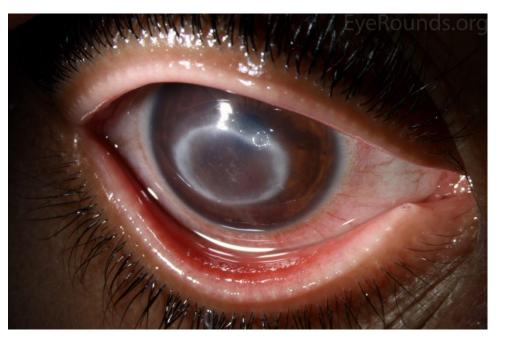

Keratitis due to Environmental Etiology

- Exposure Keratitis
 - Due to dryness of the cornea caused by incomplete and inadequate eyelid closure
- Photokeratitis
 - Due to intense ultraviolet radiation exposure
 - "Snow blindness"
 - "Welder's arc eye"

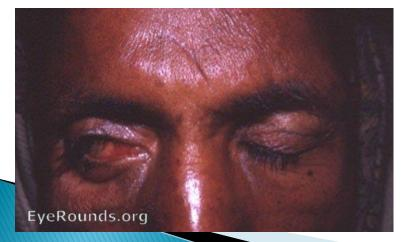

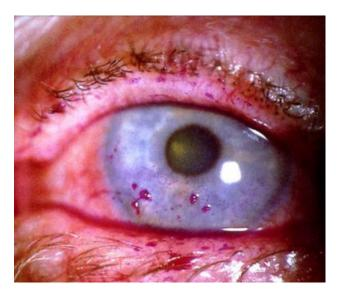

Corneal Ulcer

- Most commonly due to infection
- Noninfectious causes
 - Exposure keratitis (inadequate eyelid closure)
 - Severe dry eyes
 - Severe allergic eye disease
- S/Sx: painful red eye with photophobia, tearing, circumcorneal injection; +/- discharge
 - Delayed treatment may lead to intraocular infection or corneal scarring
- Tx:
 - Determined by the cause

Corneal Ulcer

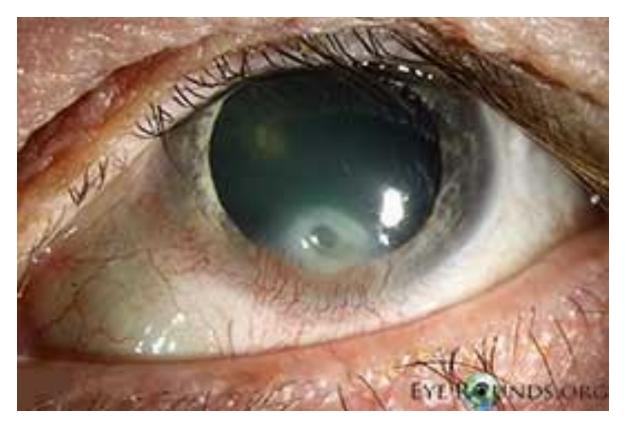

Episcleritis

- Self-limiting, recurring, idiopathic inflammation of the episcleral tissue that does not affect vision
- MC in young adults; F>M
- Sx/S
 - hyperemic, edematous, +/- raised nodule
 - Palpebral conjunctiva is normal
- ► TX
 - Self–limited
 - Topical corticosteroids
 - prednisolone acetate 1%
 - Topical vasoconstrictors
 - tetrahydrozoline

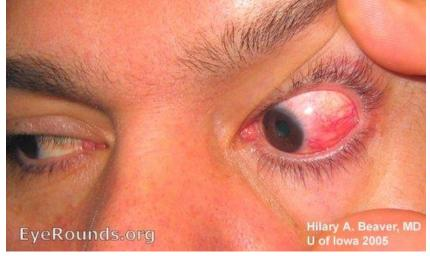

Scleritis

Inflammation of the sclera

- Relatively uncommon
- Must be differentiated from episcleritis
- 50% cases are associated with systemic disease
 - Connective tissue disease
 - Autoimmune disease
- ► RF:
 - M>F; 40-50 years old

Scleritis

- > S/Sx:
 - Pain, redness, tearing, photophobia, \downarrow VA
 - Pain can be boring, lancinating, awakens pt. sleep
 - Discolored, blue hue of sclera
- Tx:
 - Medical
 - Treat the underlying systemic disease
 - Topical corticosteroid drops
 - Topical NSAIDS
 - Systemic corticosteroid drops
 - Systemic NSAIDS
 - Surgical
 - Maybe required if scleral thinning occurs

Scleritis

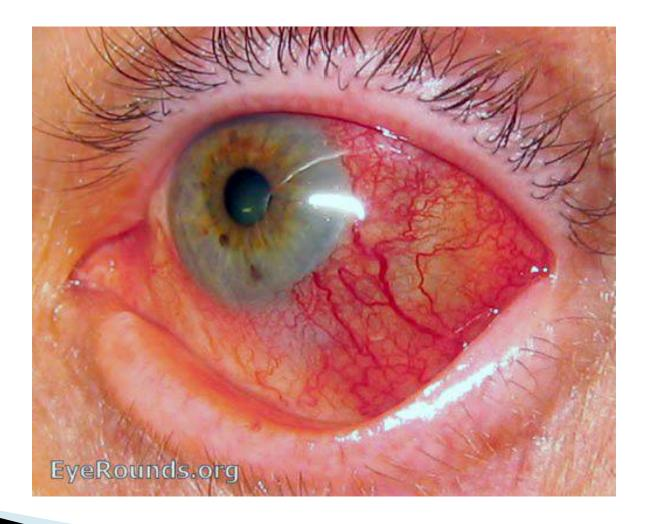



Acute Angle-Closure Glaucoma Chronic Open Angle Glaucoma

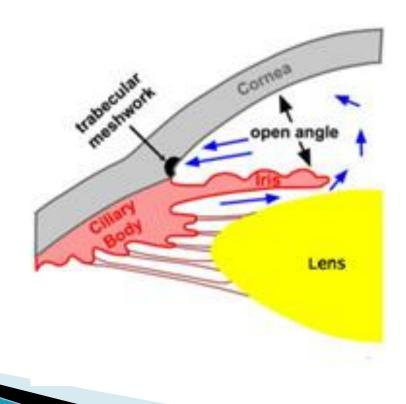

Acute Closed Angle Glaucoma

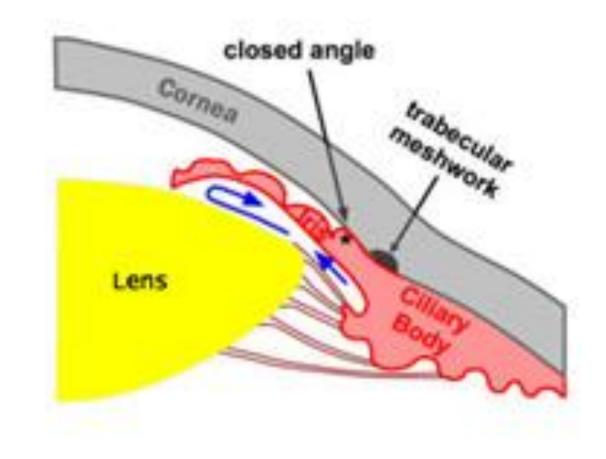

Acute Angle-Closure Glaucoma

- <10% of all glaucoma cases in US</p>
- S/Sx: severe pain and blurred vision due to closure of a preexisting narrow anterior chamber angle;
 - Halos around lights
 - Extremely rapid onset of symptoms
- Risk Factors:
 - Elderly
 - Asian/Inuit
 - Farsighted

Acute Angle-Closure Glaucoma

► PE:

- IOP is usually over 50 mm Hg
- conjunctival injection
- corneal epithelial edema
- mid-dilated nonreactive pupil
- shallower chamber in the presence of occlusion
- hard eye; steamy cornea
- nausea and abdominal pain
- ► TX:
 - Emergent ophthalmology referral
 - Aimed at reducing IOP
 - IV acetazolamide, IV mannitol, beta blockers gtts, miotic agent (pilocarpine), laser peripheral iridotomy

Acute Angle-Closure Glaucoma

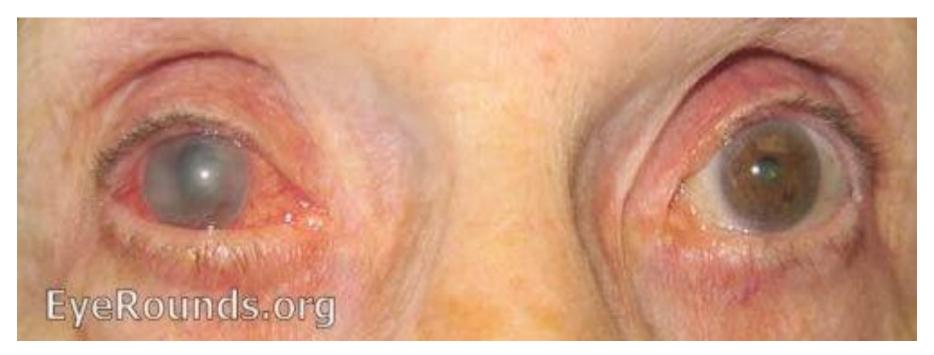

Chronic Open Angle Glaucoma

- >90% of all glaucoma
- "silent thief of sight"
- Slow bilateral increase in IOP leading to loss of peripheral vision
 - Due to increase production of aqueous humor
 - Due blocked trabecular meshwork



Chronic Open Angle Glaucoma

- ▶ RF: î advancing age, FM Hx, diabetes
- In Afro-Caribbean's, Africans, and Hispanics
 - it is more frequent
 - occurs at an earlier age
 - results in more severe optic nerve damage
- S/Sx: none initially, eventual loss of peripheral vision over years leading to tunnel vision
- Exam: pathologic cupping of the optic disk
- Tx: prostaglandin analogues, ß-blocker, pilocarpine, laser trabeculoplasty

Glaucoma Comparison

TYPES OF GLAUCOMA

Туре	Cause/Effect		Symptoms		Cor
Chronic Open Angle Glaucoma	Gradual blockage of		Gradual loss of side	e	This
	drainage channel		vision		pro
	Pressure builds slowly		Affects side vision first		is a
	Total blockage of		Nausea		This
Acute Closed	drainage channel		Blurred vision		med
Angle Glaucoma	Sudden increase		Severe pain		nent
Secondary Glaucoma	in pressure		Halos around lights		with
	Injury, infection, tumors, drugs, or inflammation		Gradual loss of side vision		This
	cause scar tissue which		Affects side vision first		chro
	blocks the drainage channel				
			Enlarged eyes Cloudy cornea Light sensitivity		This
Congenital	Fluid drainage system				soo
Glaucoma	abnormal at birth				is to
			Excessive tearing		

Excessive tearing

Comments

This type of glaucoma progresses very slowly and is a lifelong condition.

This condition constitutes a medical emergency, as permanent blindness occurs rapidly without immediate treatment.

This form of glaucoma may progress slowly, as in cases of chronic glaucoma.

This condition must be treated soon after birth if vision is to be saved.

Extraocular Movement Pathology & Amblyopia

- Strabismus
- Amblyopia

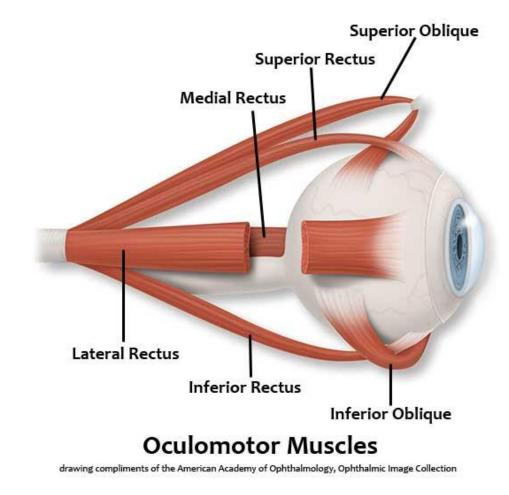

Strabismus

- "crossed eye"
- Isorder in which the two eyes do not line up in the same direction, and therefore
 - Do not look at the same object at the same time
 - Produces double vision \rightarrow amblyopia
- Causes:
 - problem has to do with muscle control
- PE: cover/uncover; cover/cross-cover; Hirschberg corneal light reflex
- Tx: patching, surgery

Strabismus

Esotropia



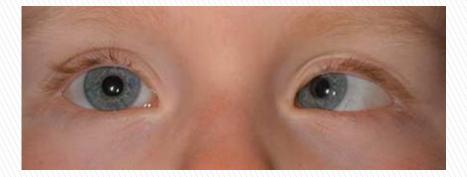

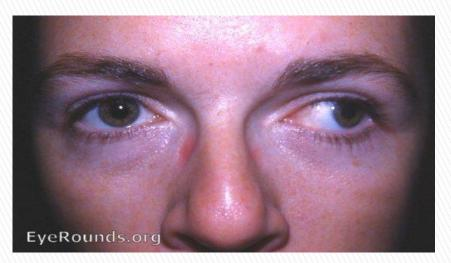

Tropias vs. Phorias

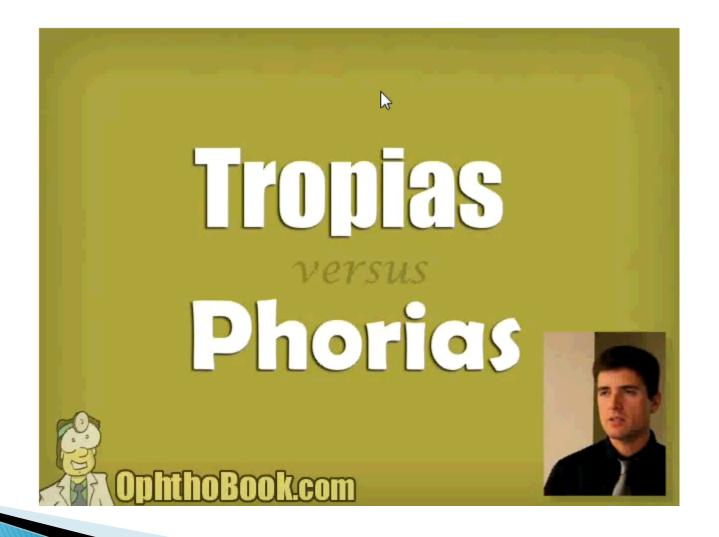

Amblyopia

- "lazy eye"
- loss or lack of development of central vision in one eye
- Patching forces the eye to work
- Results from
 - Strabismus
 - Deprivational
 - Congenital cataract
 - Refractive

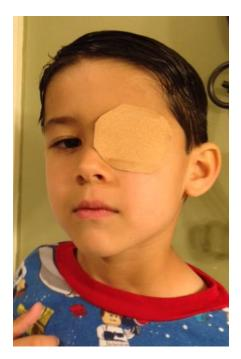

Amblyopia Video



Posterior Eye Disorders

- Macular degeneration
- Optic neuritis
- Papilledema
- Retinal detachment
- Retinal vascular occlusion
 - Central Retinal Artery Occlusion
 - Central Retinal Vein Occlusion
- Retinoblastoma

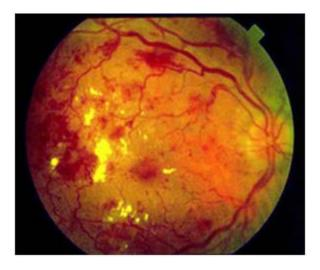

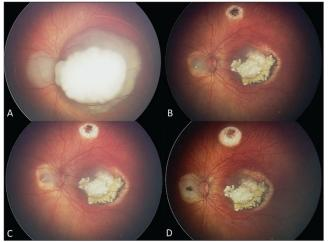

Macular Degeneration

- MC→permanent visual loss in the elderly due to the atrophy of outer retina
- RF: whites, F>M, family Hx, smoking
- S/Sx:
 - painless, gradual progressive bilateral central visual loss
 - distortion of images
- PE: retinal drusen bodies (yellow deposits around macular region)
- TX:
 - Anti-angiogenic injections
 - Laser photocoagulation

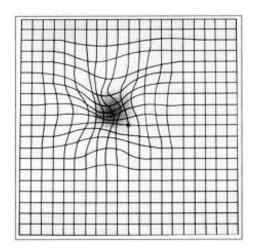

Macular Degeneration

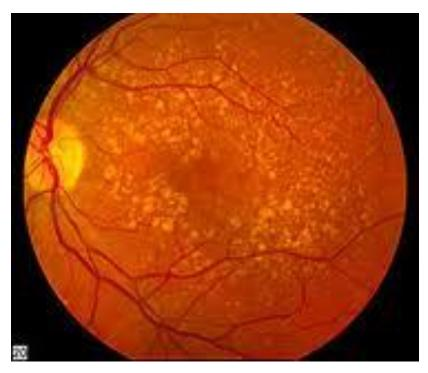

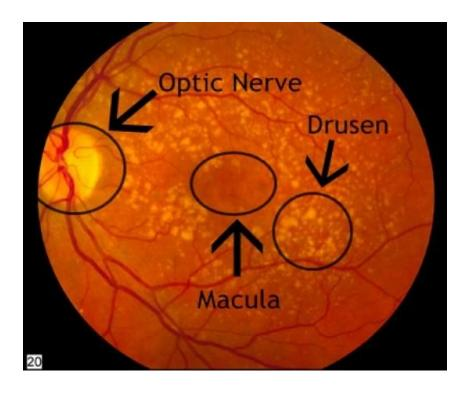

Optic Neuritis

- Sudden unilateral loss of vision & pain with EOM (vision returns in 2-3 weeks)
- Associated w/:
 - Multiple Sclerosis
 - Viral infections
 - Measles, Mumps, Varicella
- S/Sx:
 - Loss of color vision
 - Relative afferent pupillary defect
- PE: optic nerve swelling, flame-shaped hemorrhage
- TX: IV steroids
 - Should not receive PO steroids as it *increases* the recurrence rate.

Optic Neuritis

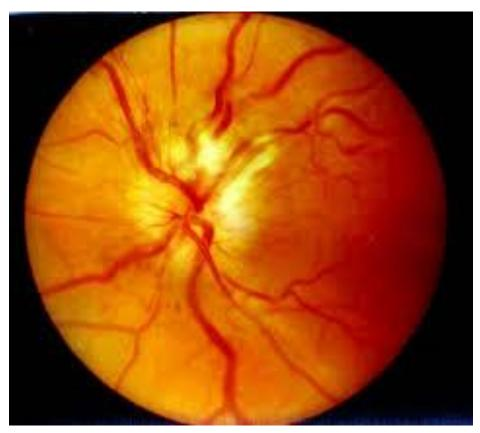

Papilledema

- Optic disk swelling due to raised intracranial pressure
- Usually bilateral
- ► E:
 - Pseudotumor cerebrii
 - Tumors, inflammation, edema, encephalitis
 - Intracranial hypertension
- S/Sx: enlargement of blind spot +/- loss of acuity
- Tx: target cause
 - Acetazolamide
 - Neuro-imaging
 - optic nerve sheath fenestration
 - Iumboperitoneal shunt

Papilledema

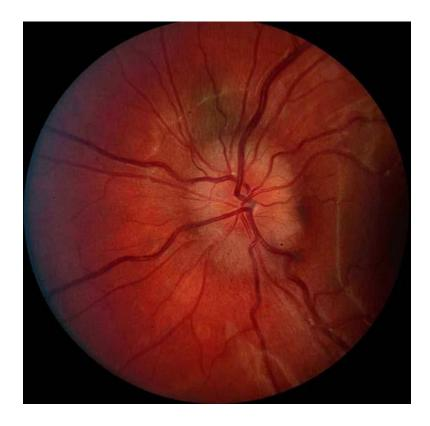

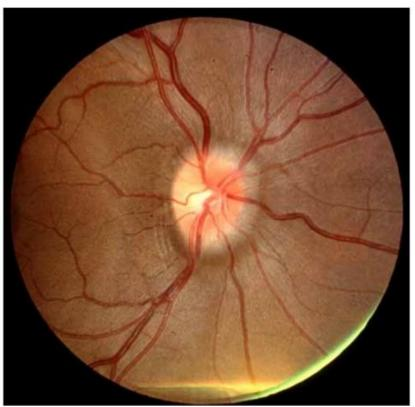

Figure 6. Grade I papilledema is characterized by a C-Shaped halo with a temporal gap.

EyeRounds.org

Retinal Detachment

- Spontaneous vs. Traumatic
- S/Sx: blurred vision without pain or redness often with flashing lights and new floaters
- RF: cataract extraction, myopia, older, or hx of trauma
- > PE: hanging retina in the vitreous
 - Superior temporal area \rightarrow MC
- TX:
 - Immediate referral
 - Cryotherapy
 - Photocoagulation

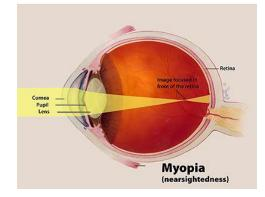

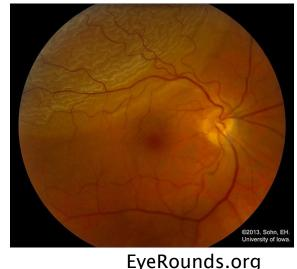

Central Retinal Vein Occlusion (CRVO)

- Sudden painless monocular visual loss often upon waking in the a.m.
- RF: glaucoma, HTN, DM, CVD, use of oral contraceptives
- PE: disc swelling, venous dilation, retinal hemorrhages, cotton-wool spots
- Tx: treat macular edema w/ laser treatment or intravitreal injection of VEGF
- Severity of initial visual loss is a good guide to visual outcome

Central Retinal Artery Occlusion (CRAO)

- Sudden, profound, painless monocular visual loss
 - If greater than 50→ giant cell arteritis must be considered
 - Carotid and cardiac sources of emboli must be investigated→ duplex US, ECG, echo
- RF: DM, HTN, HLD, oral contraceptive use, systemic vasculitis
- PE: pallid swelling of the retina, cherry red fovea, attenuated retinal arteries, emboli may be visualized

Central Retinal Artery Occlusion (CRAO)

- Labs:
 - Sed rate and c-reactive protein may be elevated in giant cell arteritis
- Tx:
 - Emergent treatment is needed
 - Lay patient flat \rightarrow ocular massage & high concentration O₂
 - IV acetazolamide
 - Anterior chamber paracentesis
 - Giant cell arteritis → high dose corticosteroids and temporal artery biopsy
 - Retinal embolization due a-fib or hypercoagulable state requires anticoagulation

CRVO

CRAO

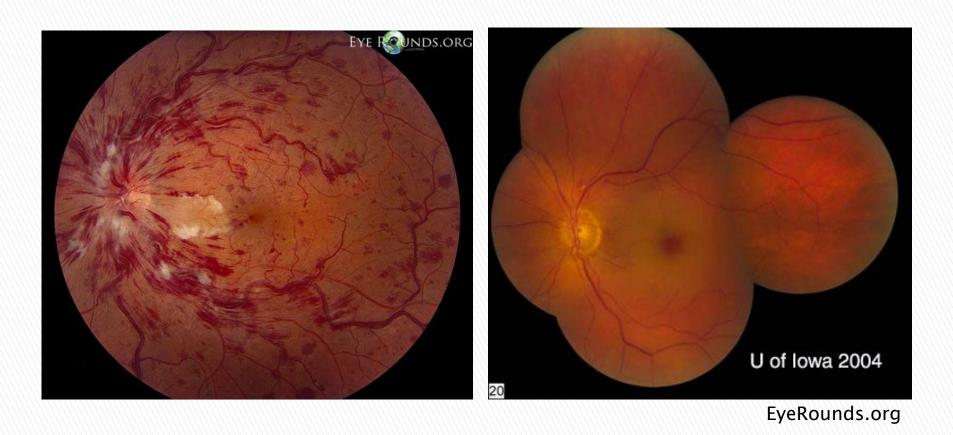

- Rare cancer that starts in the retina
- Usually develops early in childhood, typically before the age of 5
 - Early detection is extremely important or the disease can be fatal
 - Almost half of children have a hereditary genetic defect
 - Can also be caused by a congenital mutation in chromosome 13 gene (13q14)

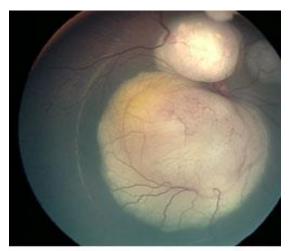

Fig. 1 Retinoblastoma pre-treatment.

- S/Sx:
 - Leukocoria- white appearing pupil when trying to visualize red reflex
 - Deterioration of visual acuity
 - Red and irritated eye with glaucoma
 - Newly developed squint
- PE:
 - Abnormal red reflex
- Imaging:
 - CT or MRI

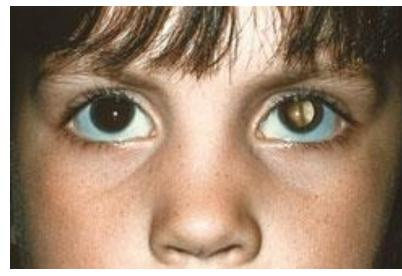

DX:

- Average age of diagnosis is 12-18 months
- Tx:
 - Priority is to preserve the life of the child then preserve the vision
 - Enucleation of the eye
 - External beam radiotherapy
 - Brachytherapy-radioactive implant
 - Thermotherapy
 - Laser photocoagulation
 - Systemic chemotherapy

Well Child Check Schedule

5 Day 2 Week 2 Month 4 Month 6 Month 9 Month 12 Month 18 Month 2 Year 3 Year 4 Year

Prognosis

- Depends on early presentation
 - 95-98% cure rates with early detection
- Extraocular retinoblastoma
 - Worse prognosis
 - Cancer spreads to brain, spinal cord, bone marrow, and lymph nodes
- Smart phone app
 - CRADLE- ComputeR Assisted Detector of Leukocoria
 - Bryan Shaw, Baylor University

Documenting An Eye Exam

CC: Chief complaint, straight forward

HPI: using history questions from external eye questions

Include past ocular history-Surgery, contact lenses, history of strabismus/patching, amblyopia

PMH:

PSH: Meds:

wea

 O: external exam- no conjunctivitis, icterus, discharge, foreign body, ciliary injection, cornea clear, (note any trauma, external lesions, lids/lashes issues)
 VA sc: 20/100 20/70

cc: 20/20 20/20 (sc= without correction, cc= with correction; Right eye documented first) PERRLA (Pupils equal round, reactive to light, & accommodation)

EOMI; no trophias noted on cover-uncover test; no phorias noted on cross-cover test

(extraocular movement intact) (abnormalities noted by "H" and X%)

CVF- full OU (or documented with cross hairs and check marks)

Anterior chamber- deep and quiet

Lens- clear

Fundioscopic exam:

Red reflex present

C/D: 0.5

No A-V nicking, copper wiring, silver wiring

No papilledema

No NVE (neovascularizations) (note any other abnormalities)

(comment as to where dilated or not dilated)

A: P:

Questions

