Chest Imaging Refresher

Gopal Allada MD Associate Professor of Medicine Oregon Health & Science University Medical Director, OHSU PA Program

I have no relevant disclosures for this talk







Also to Drs. Rydzak and Primack OHSU Thoracic radiology



Also to RadiologyMasterClass.co.uk

Learning Objectives

- Review chest x-ray techniques
- Quick blurb on basic approach to the interpretation
- Review thoracic imaging anatomy
- Define chest imaging terminology
 - Patterns
 - Distribution
- Review some cases!

First, a comment on technique

- Best technique as PA and lateral
- Radiation source positioned at the patient's back (posterior)
- Plate is in front of the patient (anterior)
- PA images will deliver higher quality and sharper images



This is the simulated patient in PA (posterioranterior) position. Note that the x-ray tube is 72 inches away.

First, a comment on technique

- Best technique as PA and lateral
- Radiation source is positioned on the patient's right side
- Plate is to the patient's left side
 - Right to left

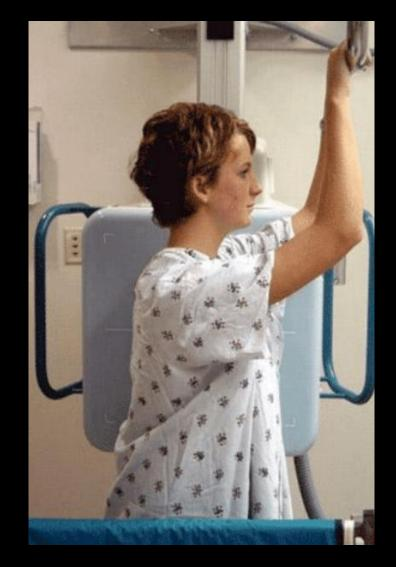

Lateral CXR

- LEFT hemidiaphragm is usually lower than the right
- The right diaphragm (red arrows) continues anteriorly; it also ends near the wider, posterior right sided ribs (blue arrows)
- The left diaphragm disappears (black arrow) because it blends with the heart

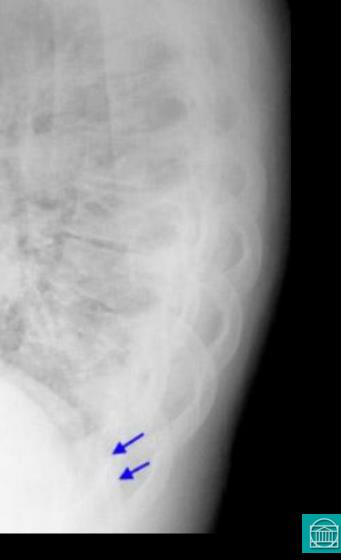

Lateral CXR

- Costophrenic angles
 - Angle made by the contour of the diaphragm and the ribs
- The LEFT costophrenic angle will appear lower because the diaphragm is lower on the left

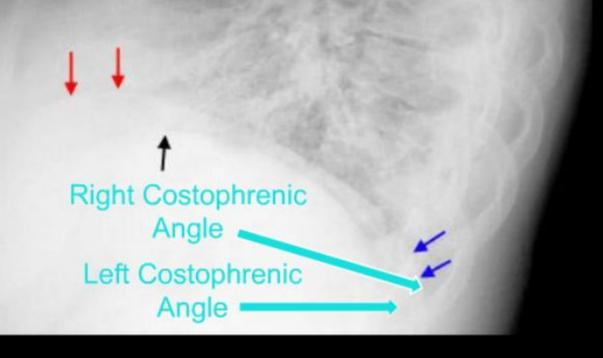

Lateral CXR

- On the lateral, the RIGHT ribs will be more posterior and larger (red arrows)
- The LEFT ribs will be slightly more anterior and smaller (blue arrows)

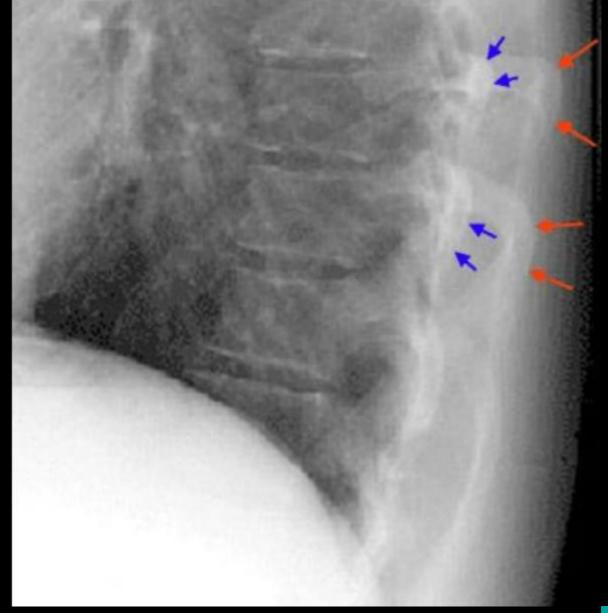



PA image

- Hospitalized, ill patients sometimes cannot easily or safely stand
- AP images will be more blurry than PA images
- Can still interpret!

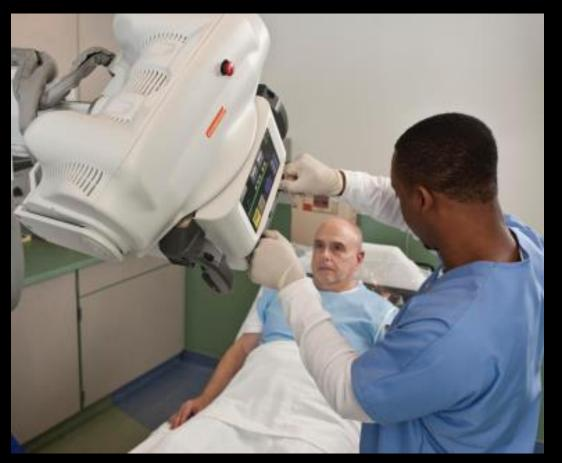

Radiation source is closer to patient that PA

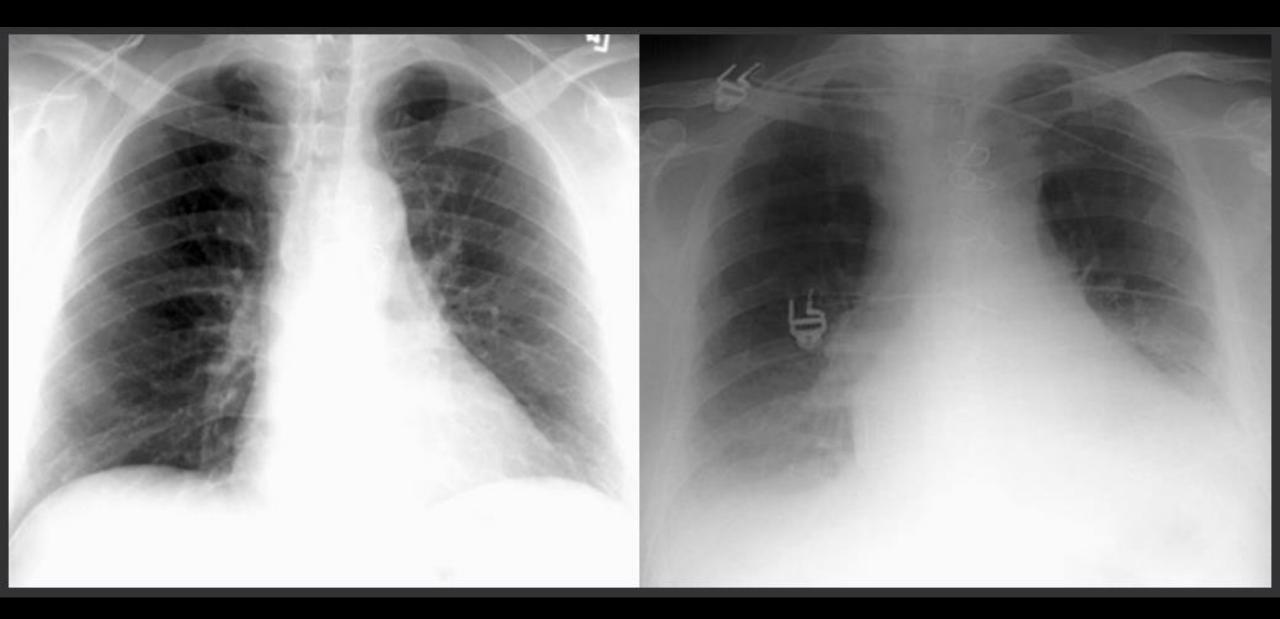



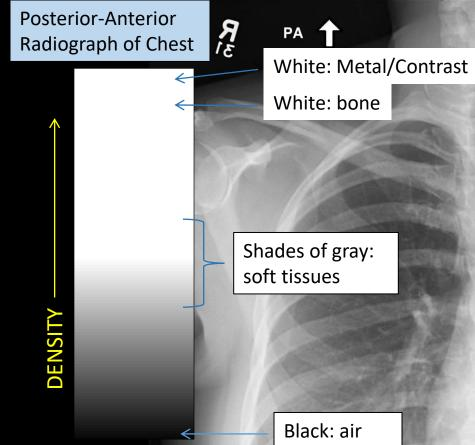

Dense = white Little/no density = Black Anything in between = 50 Shades of Grey This is a PA x-ray of the chest. It is viewed as if standing in front of the patient.

Lung = Mostly air = Almost black Vessels = soft tissue solid = light grey

Radiation cannot distinguish overlapping structures. The densities of each structure are additive "More dense" = more white/less black

Reading Chest Radiographs....

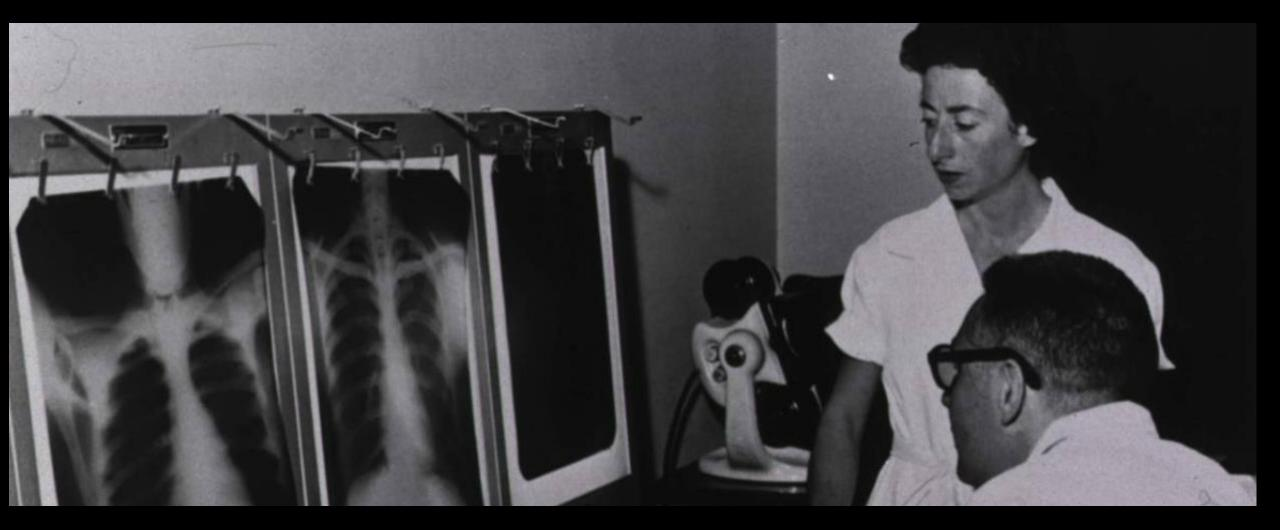

Is there a right way?

- Avoid "the Gaze"
 - Examine all areas and structures
 - Match your patient's symptoms for possible causes
- Have a systematic approach
 - Avoids missing something
 - Don't stop till you are done
 - "Satisfaction of search" finding one thing and then stopping your process



Mnemonics?

- ABCDEFGH
 - Airways
 - Bones
 - Cardiac silhouette/Costophrenic Angles
 - Diaphragm
 - Edges of fields (pleura) and Extrathoracic structures
 - Fields of lungs
 - Gastric bubble
 - Hilar regions
- Be cautious...
 - Easy to forget
 - May not be necessary as you advance in your skills
 - Be systematic

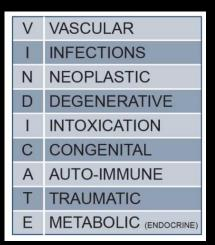

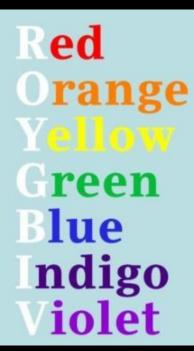

Trace the soft tissues/lung margins with your eyes

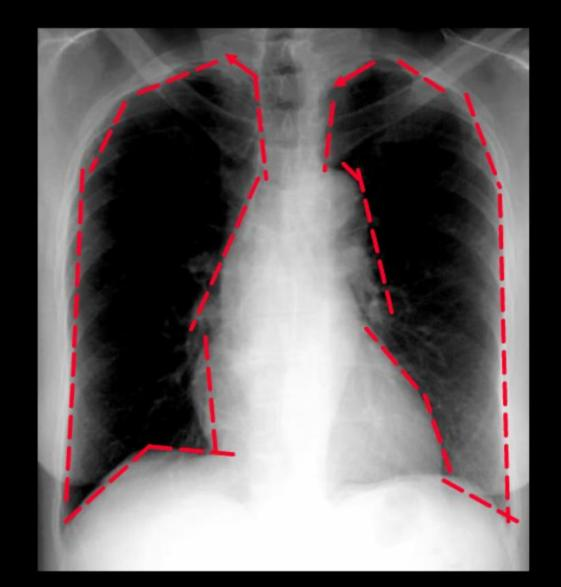

Scan/trace the trachea, heart and lungs

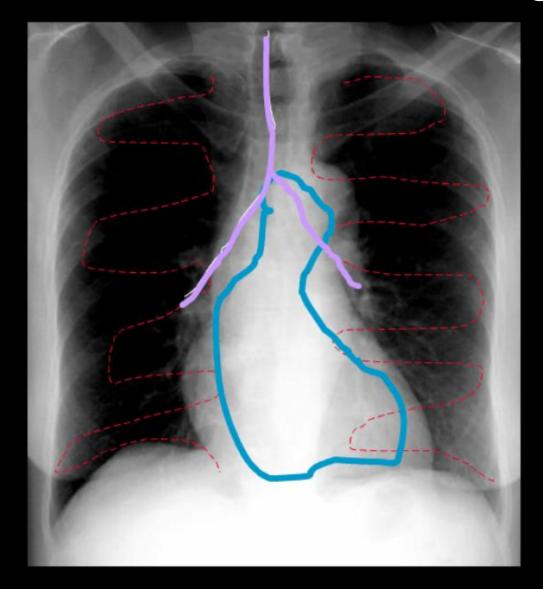

Lateral: Margins, costophrenic angles, lungs

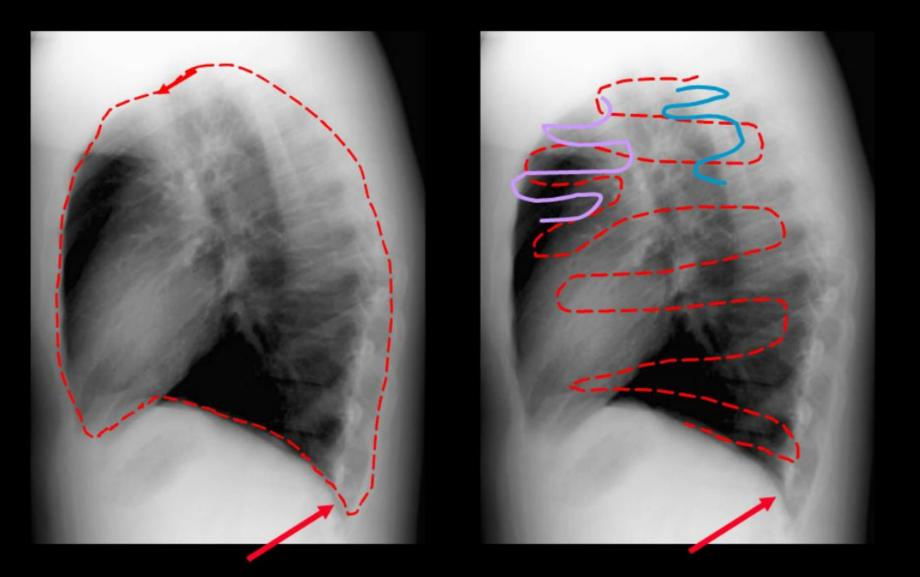

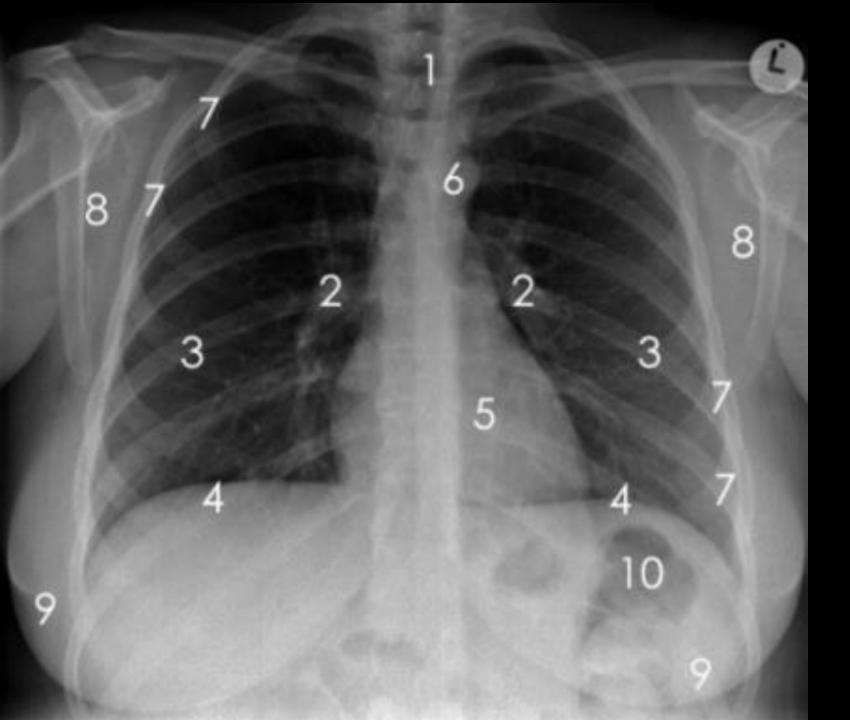

- 1. Trachea
- 2. Hila =
 - PAs/LNs/bronchi
- 3. Lungs
- 4. Hemidiaphragms
- 5. Heart
- 6. Aortic Arch
- 7. Ribs
- 8. Scapulae
- 9. Breasts
- 10.Bowel gas



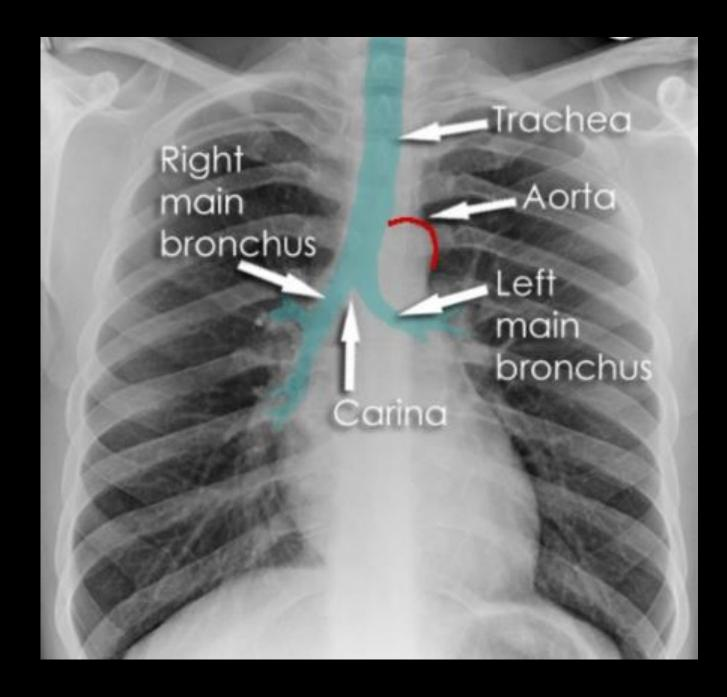

- The trachea and main bronchi are visible and branch at the main carina
- The trachea passes to the right of the aorta arch and so may be slightly off mid-line to the right



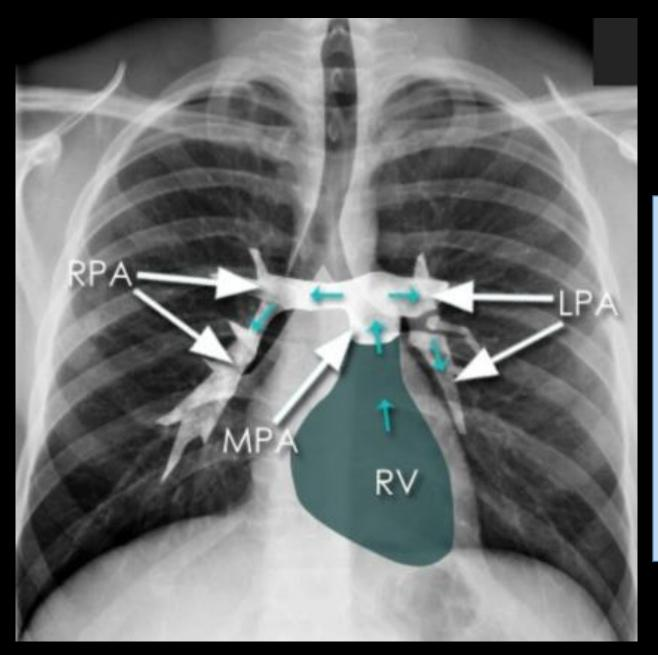

- Deoxygenated blood (blue arrows) moves from the right ventricle (RV) to the main pulmonary artery (MPA)
- Note the RV does not compose either heart border
- The MPA divides in the left (LPA) and right (RPA) through the hila and into the lungs to receive oxygenated blood



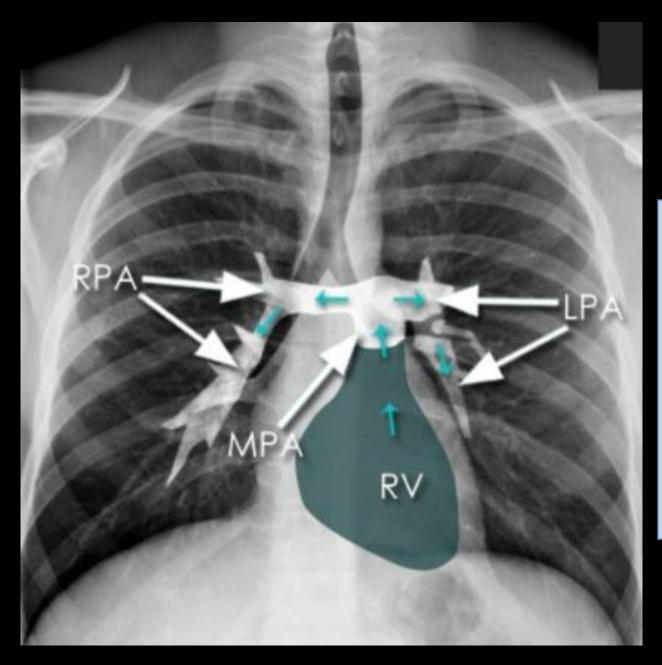

- The LPA hooks posteriorly over the left main bronchus
- The RPA lies in front of the right main bronchus
- Hila are composed of main bronchi, MPA, RPA, LPA, and lymph nodes
- Left hilum is higher than the right hilum



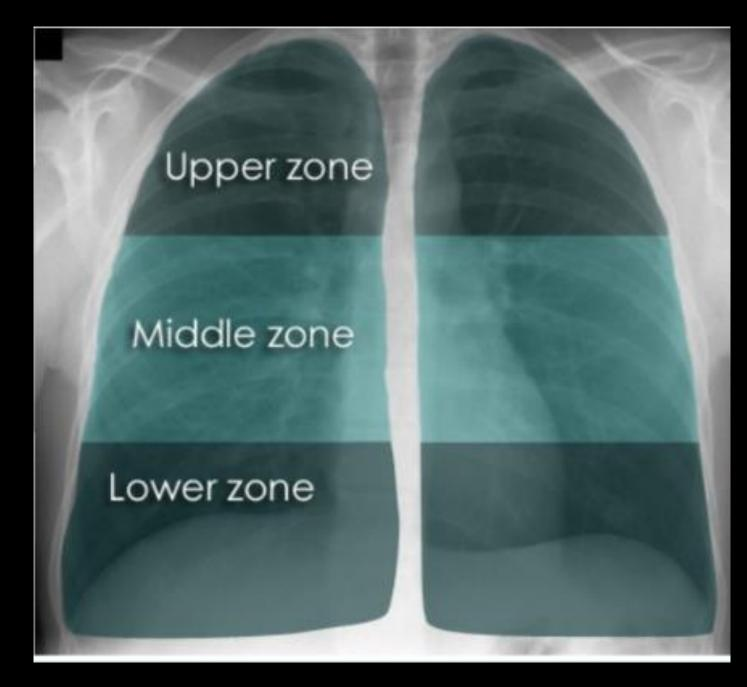

- Some recommend dividing into zones when interpreting (less likely to miss details?)
- Note lower zones dips well behind the hemidiaphragms



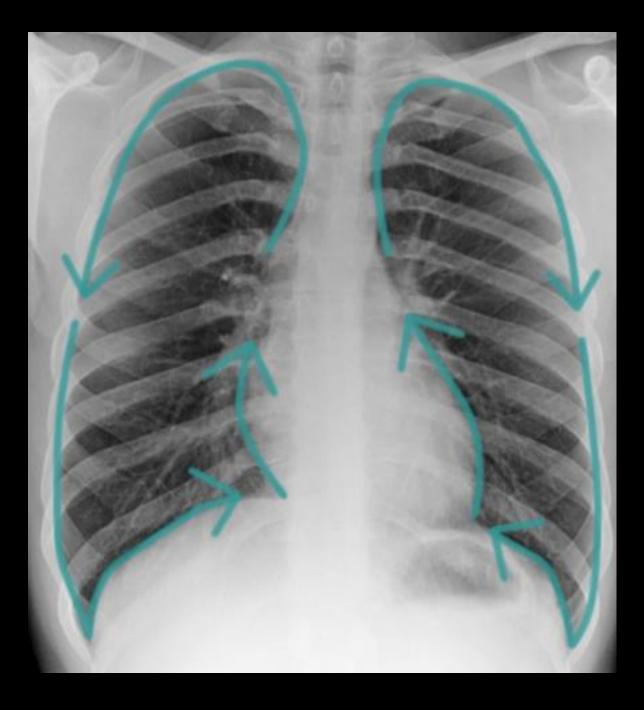

- Pleural (visceral and parietal) wraps around the entirety of the lungs
- Generally should not see unless there is a problem



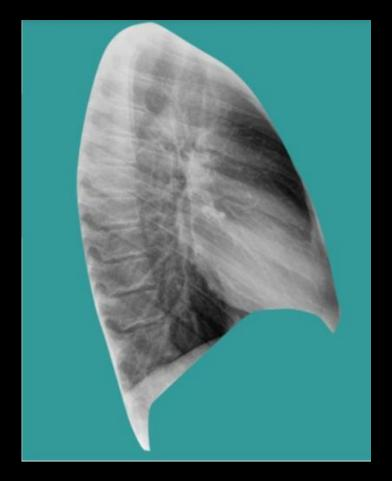

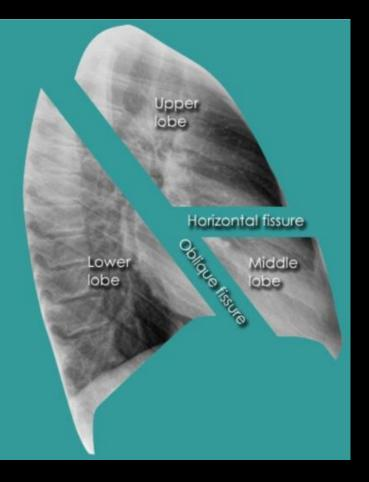

Right Lung

- 3 lobes
- 2 fissures
 - Oblique Major
 - Horizontal Minor
 - Not on left



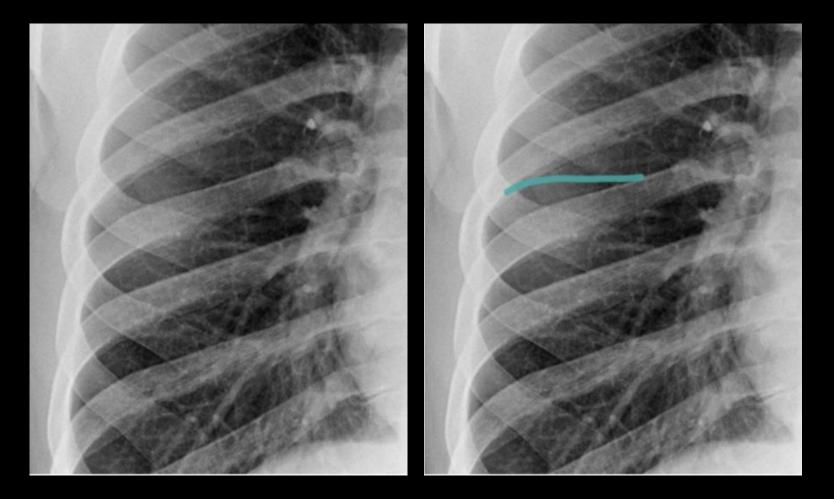

Minor Fissure

- Separates RML from RUL horizontally
- Seen a little better on lateral
- Barely perceptible when no pathology



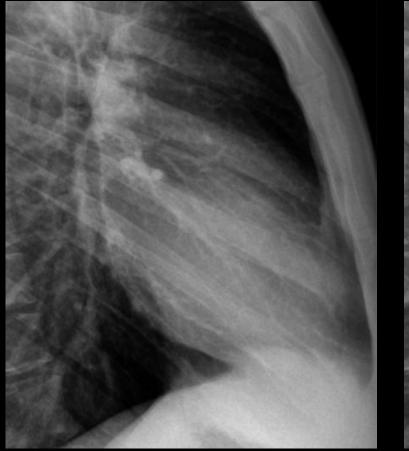

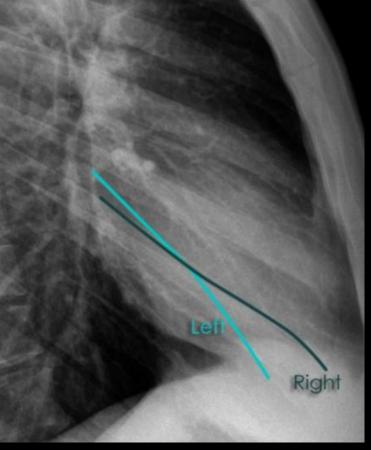

Major Fissures

- Separates RLL from RUL and RML
- Separates LUL and Lingula from LLL
- Much easier on lateral
- Barely perceptible when no pathology



Locate the fluid in the fissures....

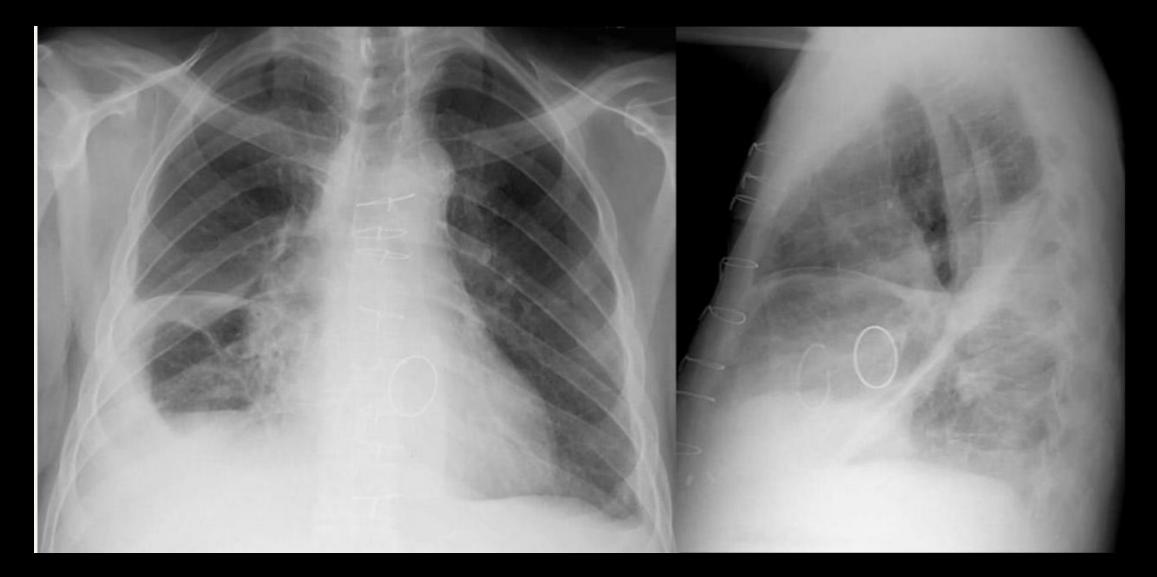



Locate the fluid in the fissures....

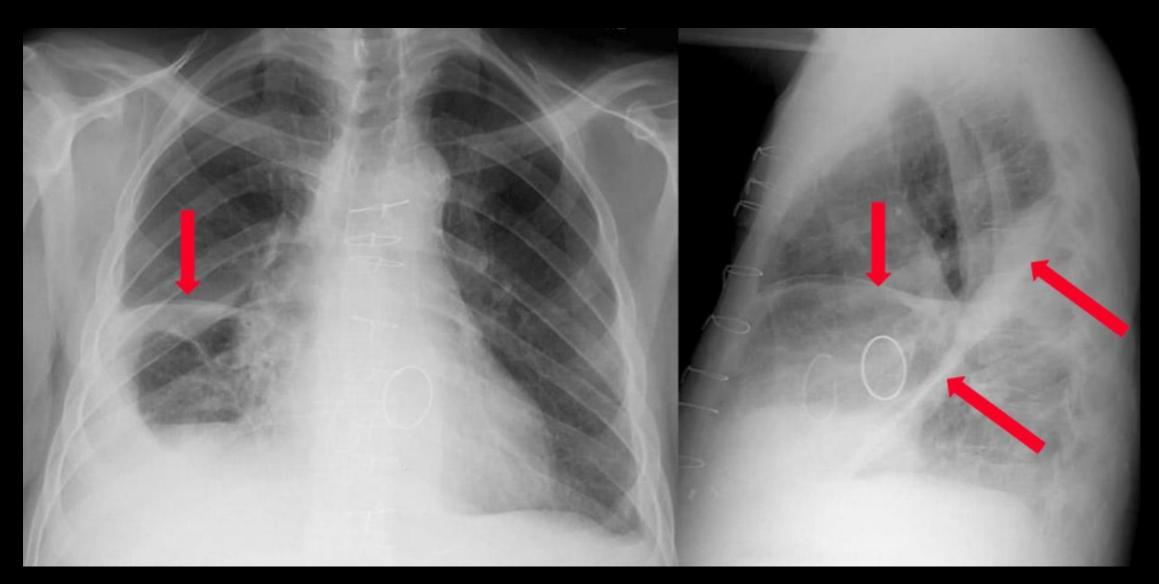



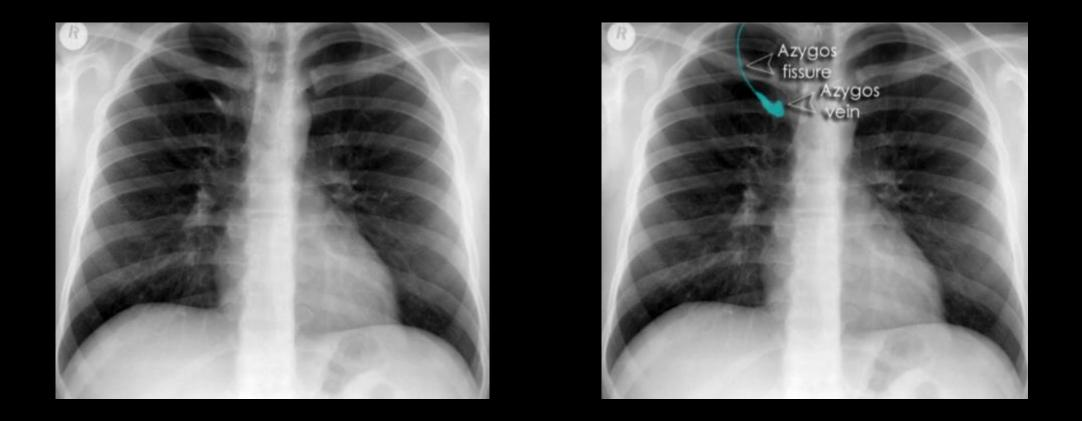

- Accessory fissure occurs if patient has a normal variant accessory lobe (1-2%)
- The azygous vein normally runs along the right side of the mediastinum and hooks anteriorly over the RMB
- If there is an azygous fissure, the vein runs in the lung and is surrounded by pleural (tadpole)



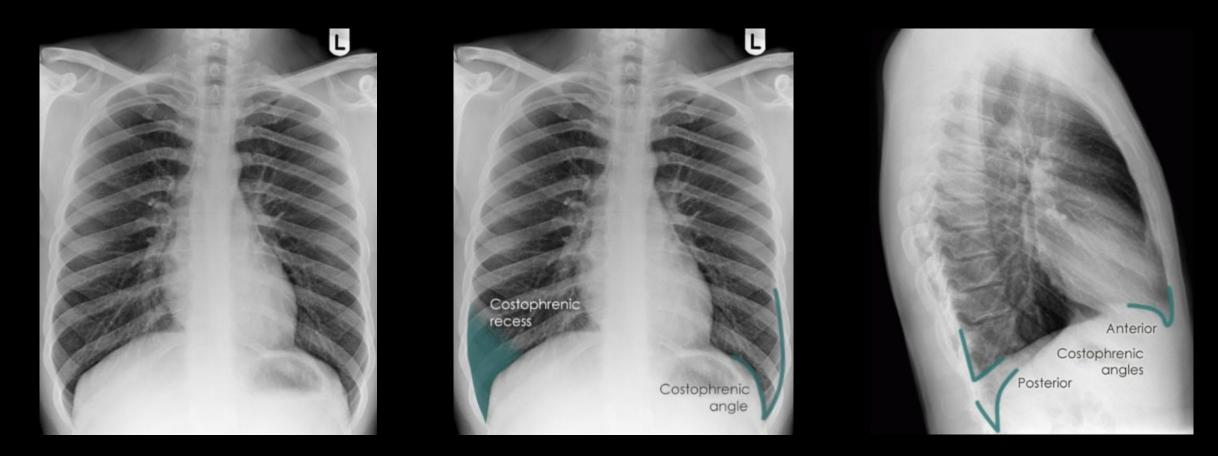

- Contents of the costophrenic (CP) recesses are better seen on lateral where the hemidiaphragm is not obscuring
- The CP angles (CPA) should be sharp. If not 'something' is there within or outside the lung abutting

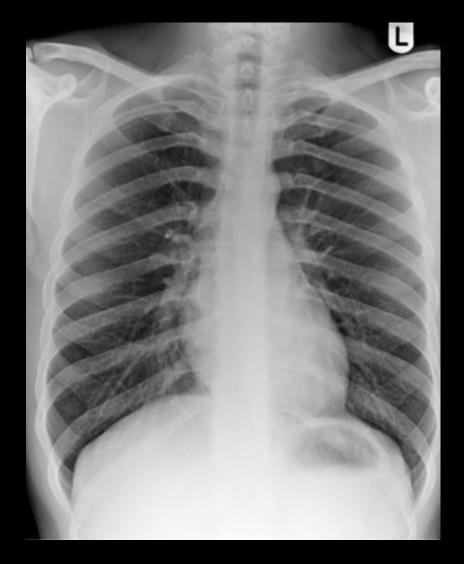

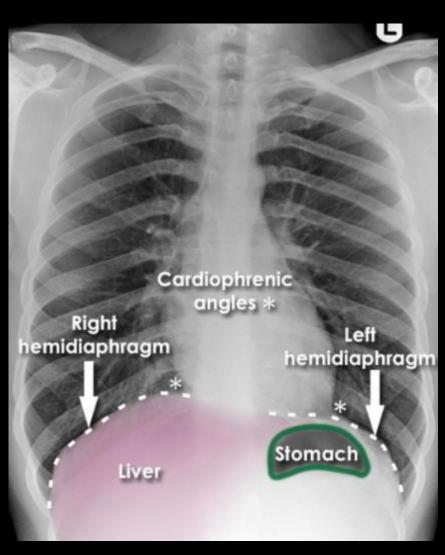

Hemidiaphragms

- Right higher than left
- A lot of lung lives behind medial *cardio*phrenic angle
- Hemidiaphragm goes to spine



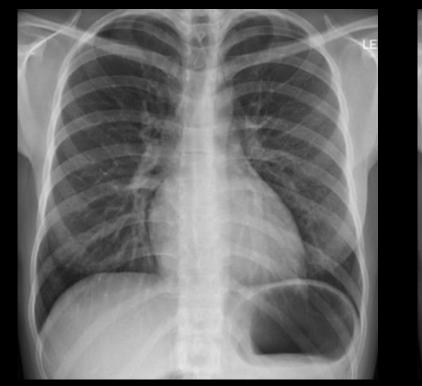

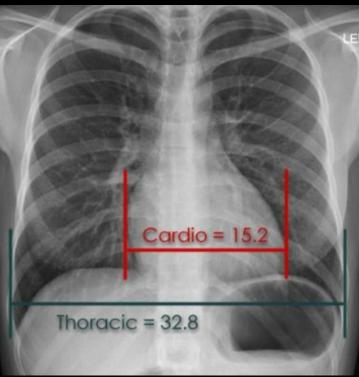

Cardiothoracic ratio (CTR)

- Cardiac size = widest length
- Thoracic width = widest length
- Normal CTR < 0.50 on a PA
 - Sensitivity for rEF = 88%
 - Specificity for rEF = 41%
 - Not useful for HFpEF
- No clear guideline for AP
 - Prior AP may help



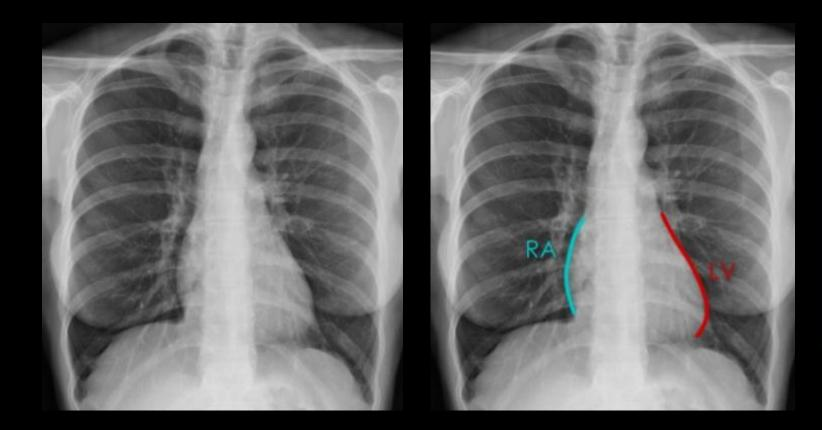

Heart Boarders

- Right heart border = Right Atrium
- Left heart border = Left Ventricle



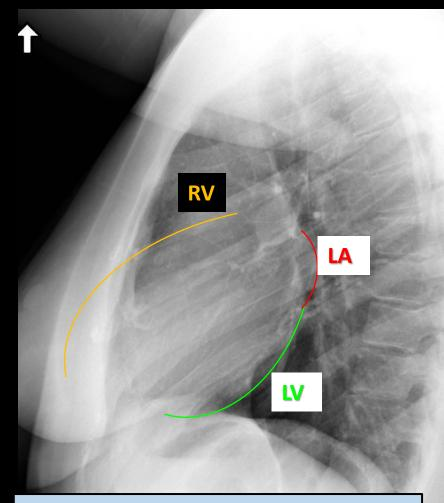

The lateral projection sees all chambers except the RA

LA: Left atrium LV: Left ventricle RV: Right ventricle RA: Right atrium

RA

PMI

RV

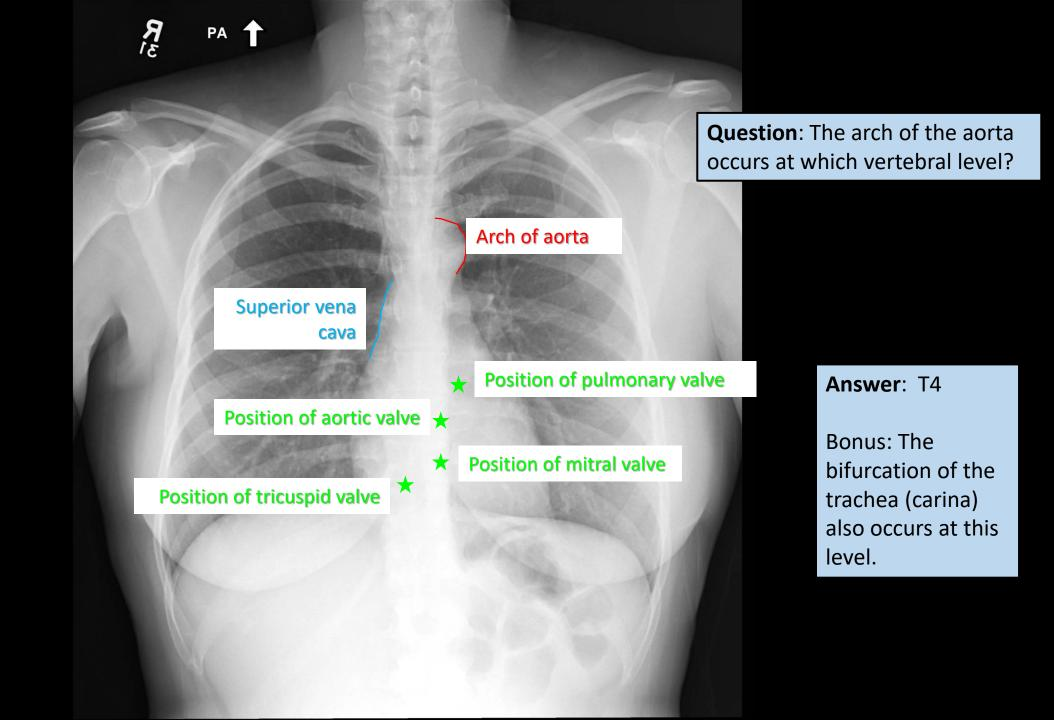

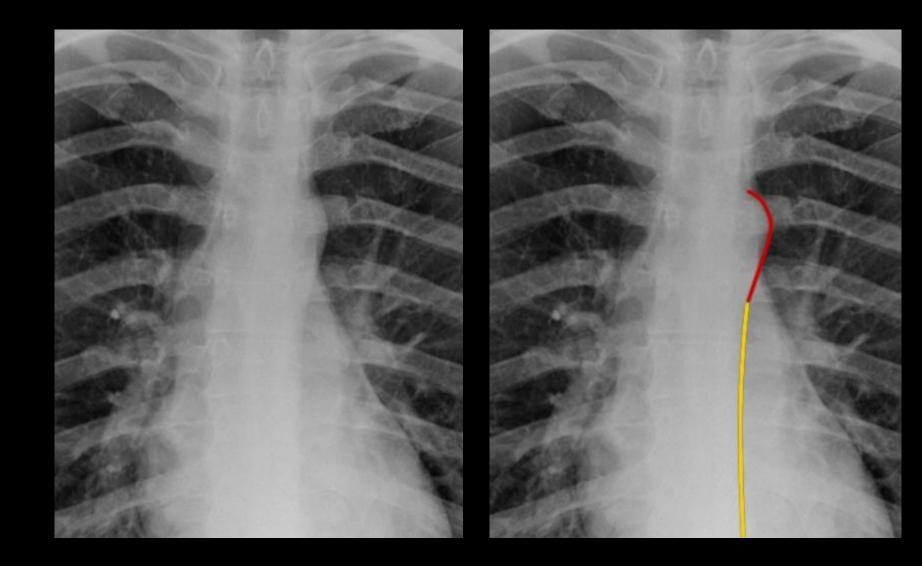

Aortic Arch (red)

- Left lateral aortic edge
- Arched posteriorly over LMB and MPA, LPA
- Descending thoracic aorta posteriorly (yellow)
- Widening or obscuring may convey pathology



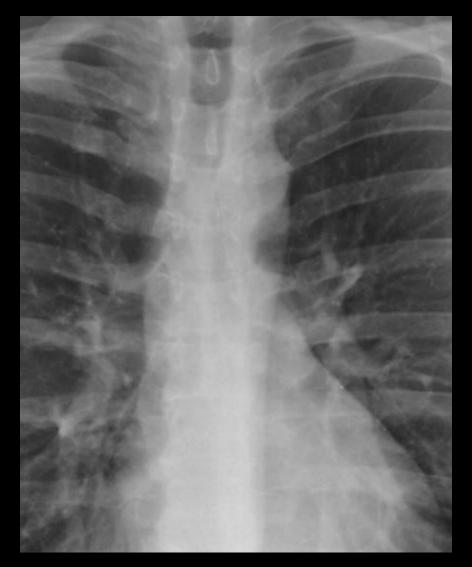

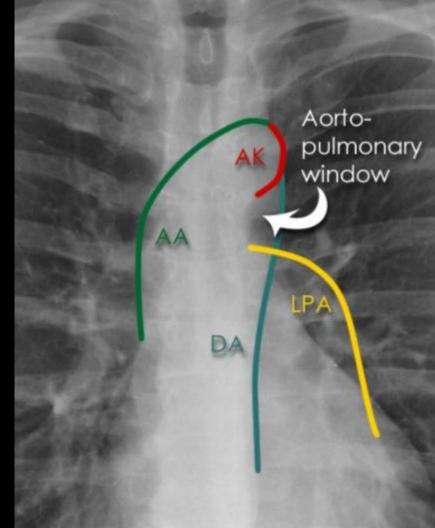

Aorto-pulmonary (AP) window

- Between the aortic arch (AK) and MPA/LPA
- "Filled in" can mean enlarged LN or mass



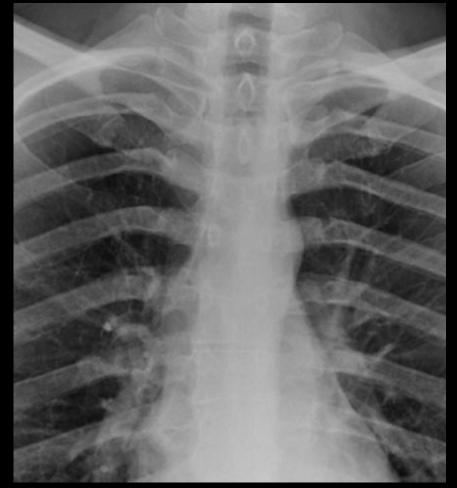

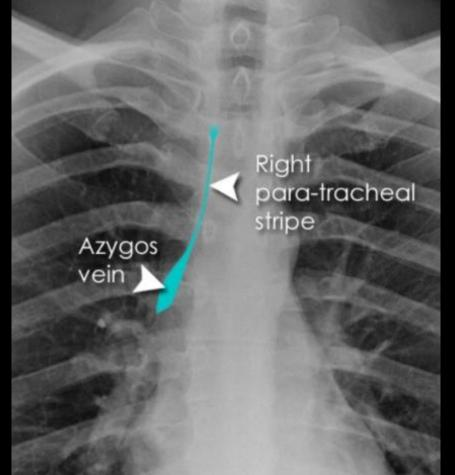

Right para-tracheal stripe

- Clavicles to azygous vein
- Normally thin
 - Right tracheal wall
 - Normal-sized LN
- Azygous vein
 - Plumps up with volume



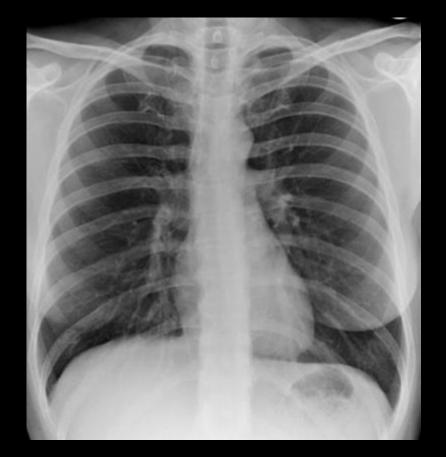

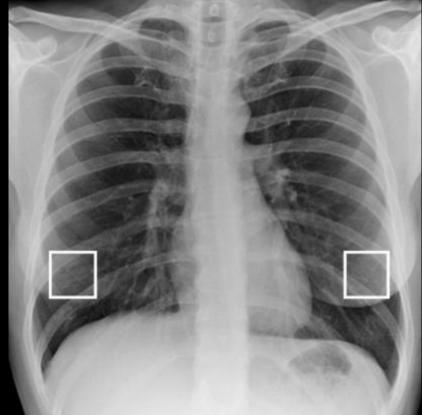

Breast asymmetry

- Example of Not Seeing something
- Densities within the boxes differ
- Asymmetry is common
 - Not necessarily mastectomy



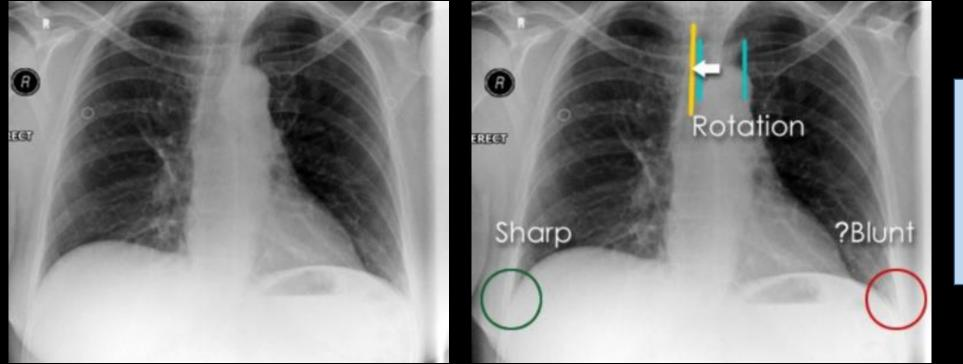

Pseudo-blunting of the CPA

 Rotation results in greater thickness of the breast over the CPA



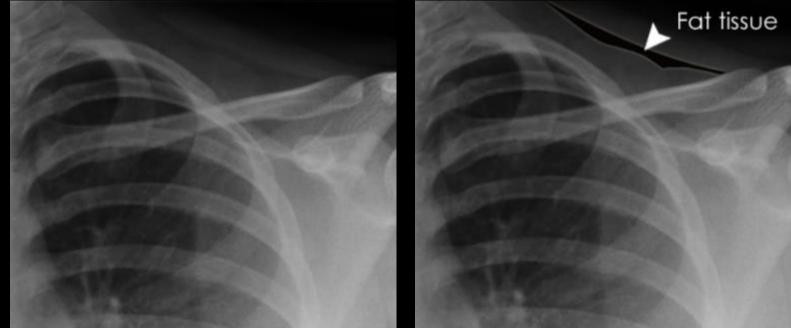

Soft tissue fat

- Normal fat plane between • muscle layers
- Fat is less dense than muscle •
- Fat is smooth •
- Irregular contour may • represent pathology



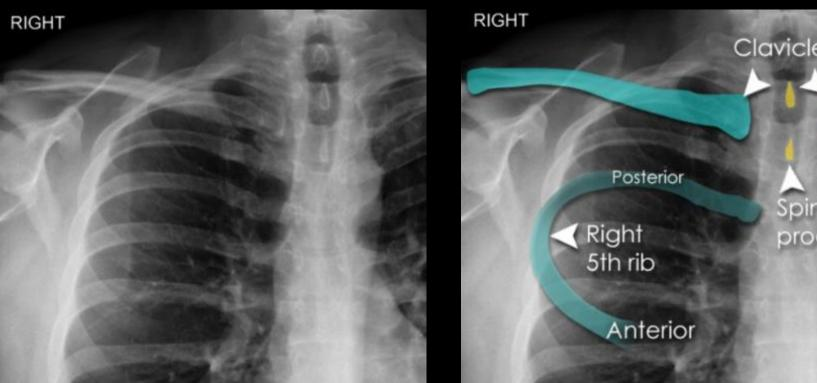

Clavicles Spinous processes

Clavicles, spinous processes and ribs

• Spinous process should line up with the middle of the trachea (rotation)



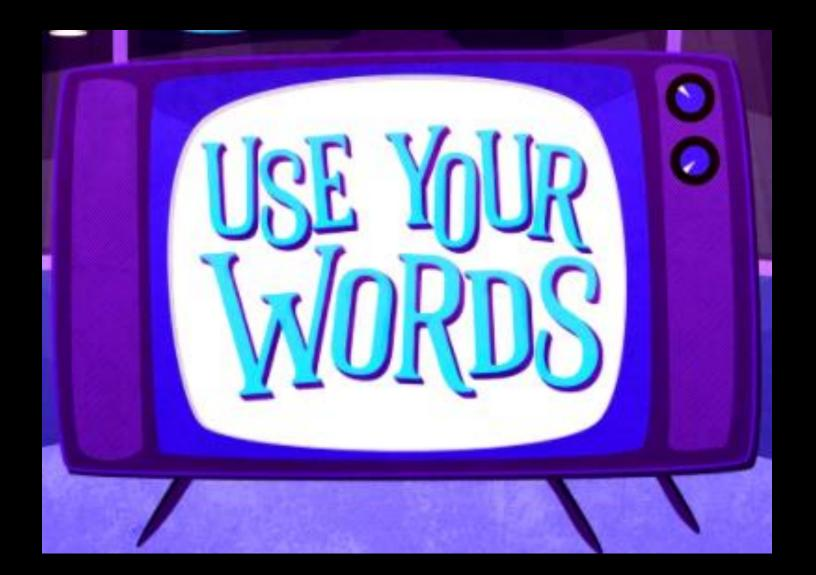

Thoracic Radiology Terms

Pattern

- Consolidation
- Air bronchogram
- Ground Glass
- Bronchiectasis
- Nodules/Mass
- Infiltrate "Opacity"

Distribution

- Upper, mid, lower
- Central/perihilar
- Peripheral
 - Subpleural
- Bronchovascular/Bronchocentric
- Diffuse vs Extensive

Consolidation

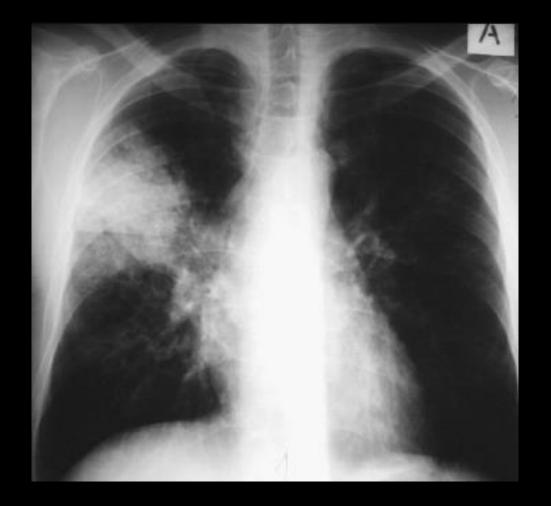

- Lobar or segmental density
 - The density should either correspond to a lobe or segment of lung
 - Cannot see pulmonary vessels
- Air bronchogram
 - Suggests alveolar process
- No loss of lung volume
 - Consolidation = alveolar filling
 - Atelectasis = alveoli **deflating**

Consolidation – RML. Value of the lateral

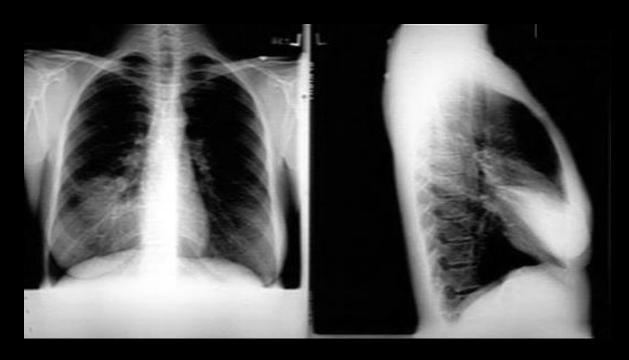

- Lobar or segmental density
 - The density should either correspond to a lobe or segment of lung
 - Cannot see pulmonary vessels
- Air bronchogram
 - Suggests alveolar process
- No loss of lung volume
 - Consolidation = alveolar filling
 - Atelectasis = alveoli **deflating**

Consolidation – LUL. Value of the lateral

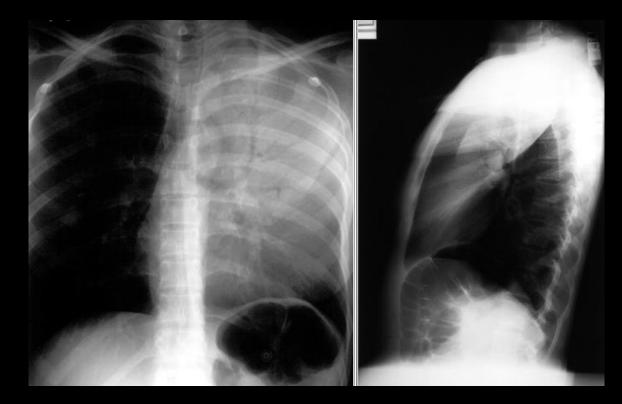

- Lobar or segmental density
 - The density should either correspond to a lobe or segment of lung
 - Cannot see pulmonary vessels
- Air bronchogram
 - Suggests alveolar process
- No loss of lung volume
 - Consolidation = alveolar filling
 - Atelectasis = alveoli **deflating**

Consolidation – Acute. Differential Diagnosis

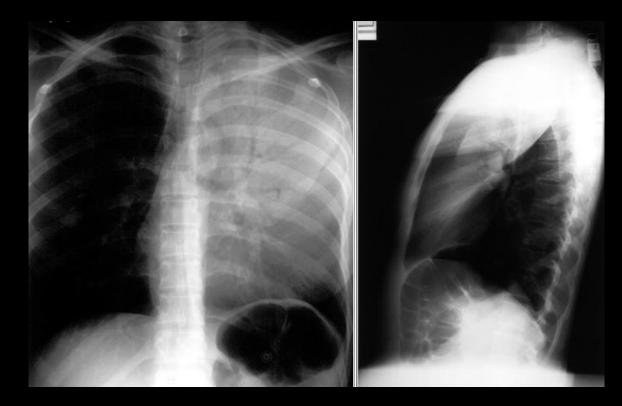

Causes

- Blood uncommon
 - Hemorrhage (rare outside of trauma)
- Pus very common
 - Asymmetric or symmetric
 - Pneumonia
- Water very common
 - Likely symmetric
 - Cardiogenic edema
 - Non-Cardiogenic edema (ARDS)
- Cells very uncommon
 - Drug toxicity
 - Uncommon ILD's

Ground glass

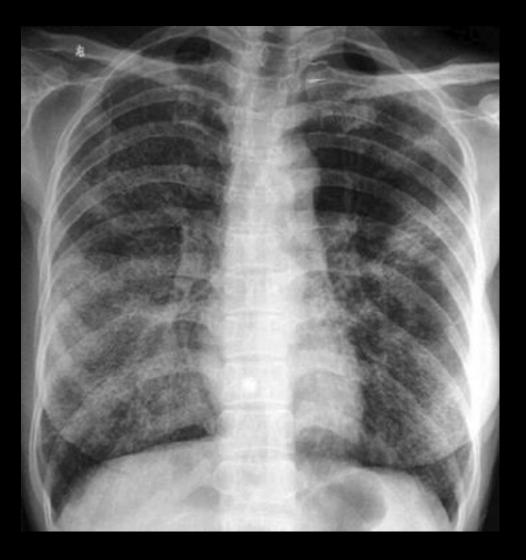

- Hazy increased lung opacity
- Margins of pulmonary vessels are hazy, but can be seen
- Can be subtle
- Often occurs with consolidation
 - On the spectrum?
 - Pneumonia, diffuse
 - Viral
 - Immunocompromised PJP
- Similar causes as consolidation
 - "Early stages of consolidation"
 - "Resolution of consolidation"

Ground glass

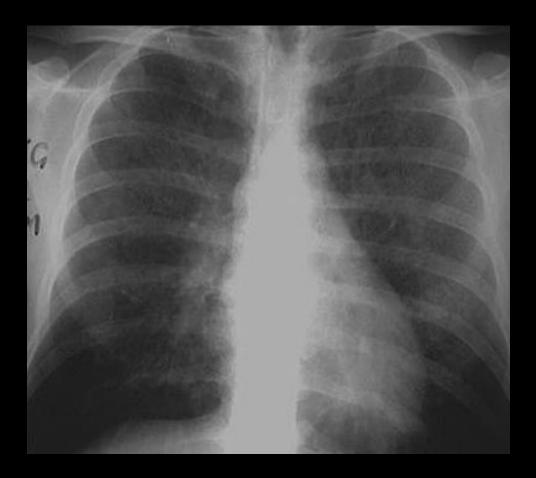

- Hazy increased lung opacity
- Margins of pulmonary vessels are hazy, but can be seen
- Can be subtle
- Often occurs with consolidation
 - On the spectrum?
- Similar causes as consolidation
 - "Early stages of consolidation"
 - "Resolution of consolidation"

Bronchiectasis

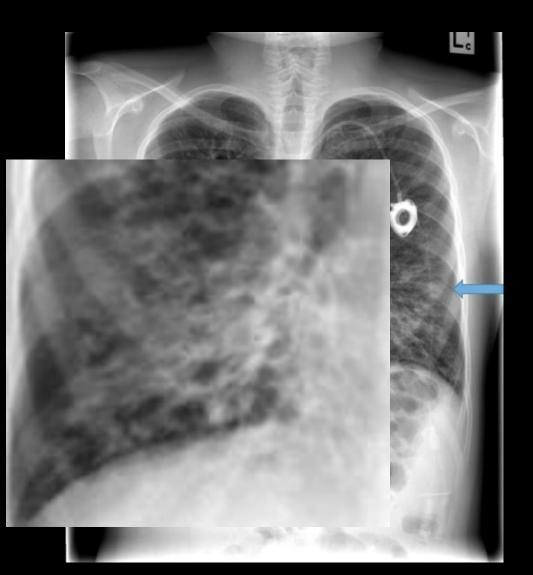

Dilation of bronchioles

- Thickened bronchial walls
- Causes
 - Inflammation of the airways (purulent)
 - Immune deficiency?
 - Cystic fibrosis
 - Associated with fibrosis (nonpurulent)
 - Traction bronchiectasis

Nodules/Mass

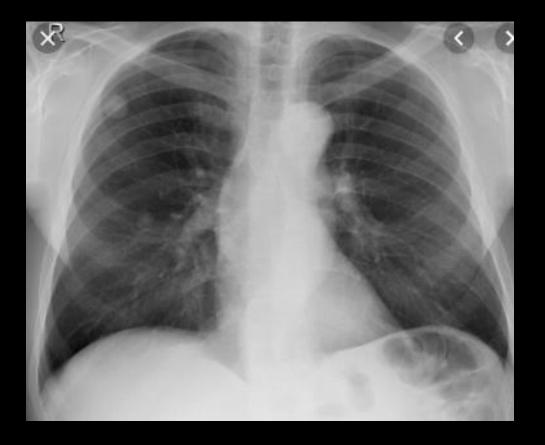

• Round discreet entities

- Nodule < 3 cm. Really common!
- Mass 3+ cm. Usually cancer
- Solitary pulmonary nodule
 - Lung cancer
 - Irregular borders
 - Granuloma
 - Hamartoma
 - Infection

Nodules/Mass

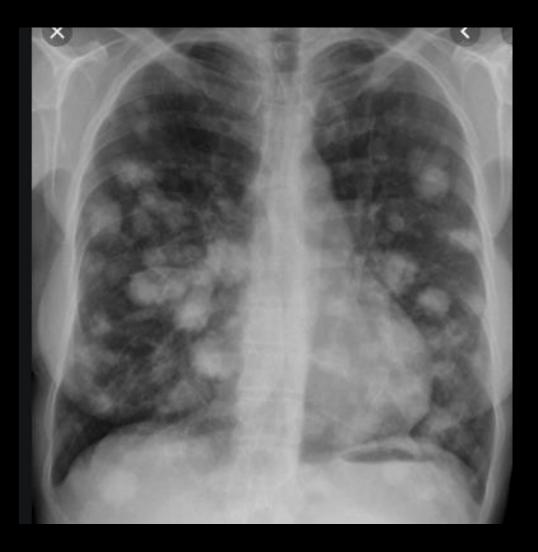

• Round discreet entities

- Nodule < 3 cm. Really common!
- Mass 3+ cm. Usually cancer
- Multiple nodules
 - Metastases
 - Smooth, well-circumscribed
 - Opportunistic infection
 - Borders less smooth
 - Fungal
 - Mycobacterial

Distribution

Peri-hilar

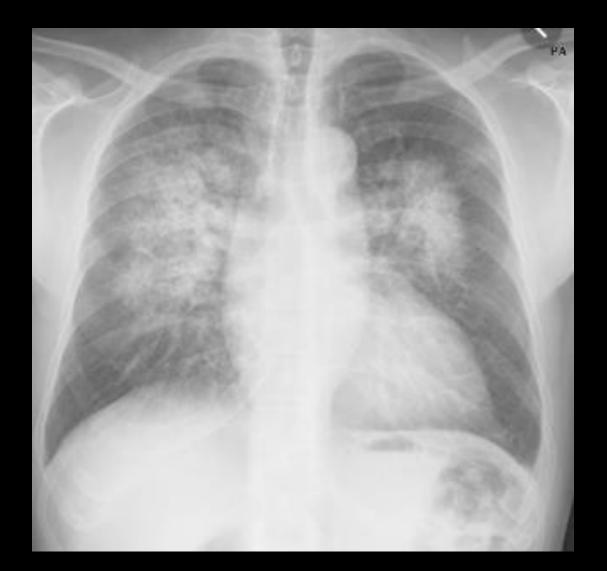

Peripheral

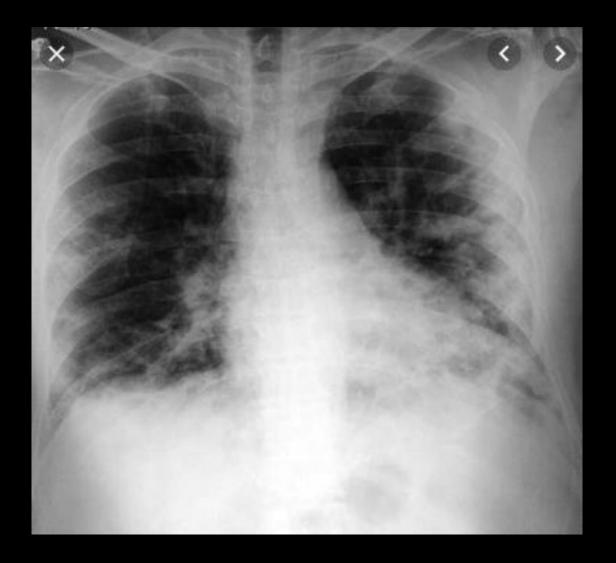

Bronchovascular/Bronchocentric

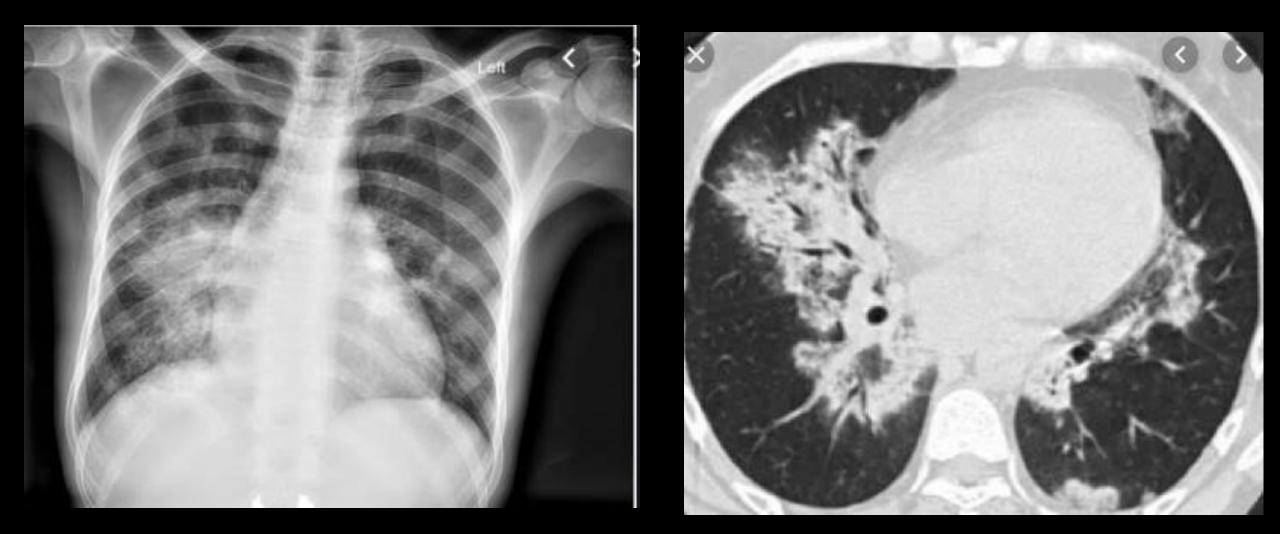

Diffuse

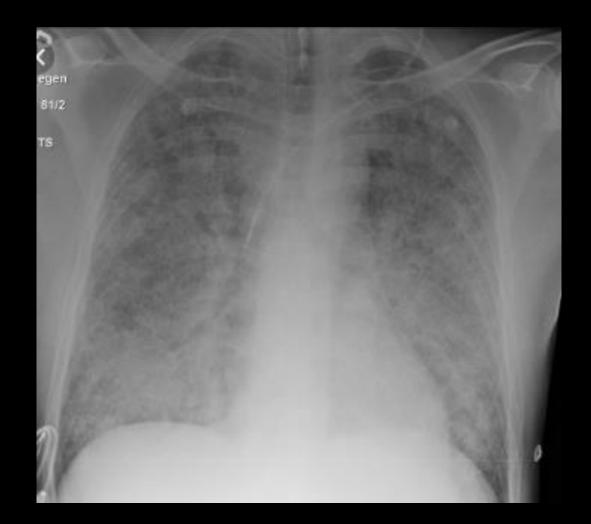

Extensive

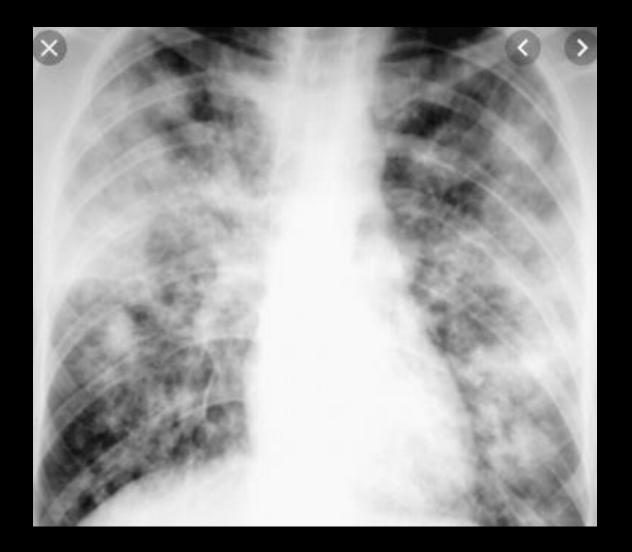

Silhouette Sign

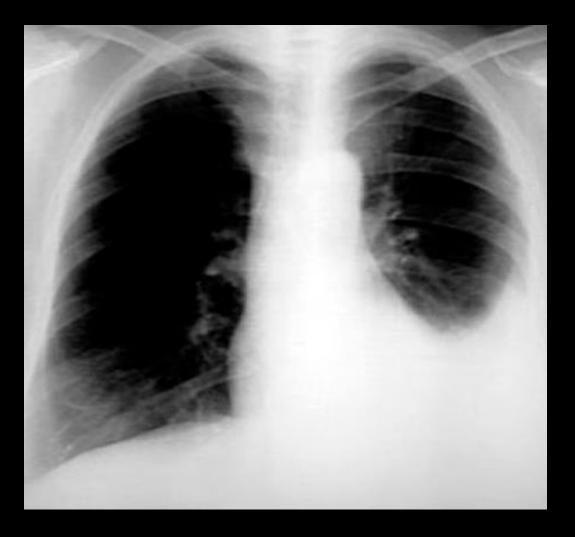

- Things of similar density are indistinguishable when abutting one another
- Left heart border obscured by pleural effusion
 - Fluid density ~ soft tissue density
 - Fluid abuts heart
- Abutting structure can help with location of the abnormality

Silhouette Sign – Where's Waldo?

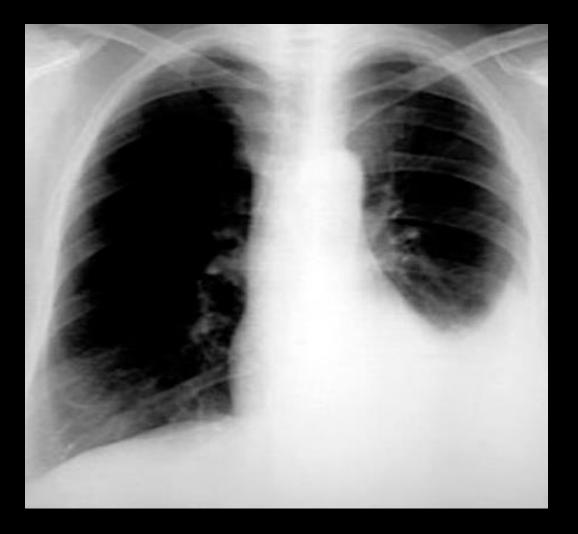

• AP/PA view

- Heart
 - Right heart border RML
 - Left heart boarder Lingula
- Clavicles/Sternum Anterior portions of chest wall and pleura
- Right paratracheal stripe- RUL
- Aortic arch LUL
- Left hemidiaphragm/descending aorta – LLL

Silhouette Sign – Where's Waldo?

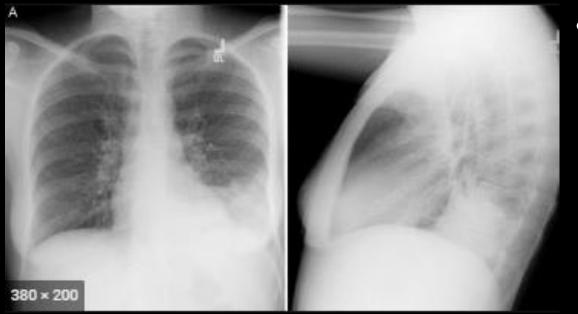

Lateral view

- Posterior heart border/posterior left hemidiaphragm – LLL
- Anterior right hemidiaphragm-RML
- Posterior right hemidiaphragm-RLL

Silhouette Sign

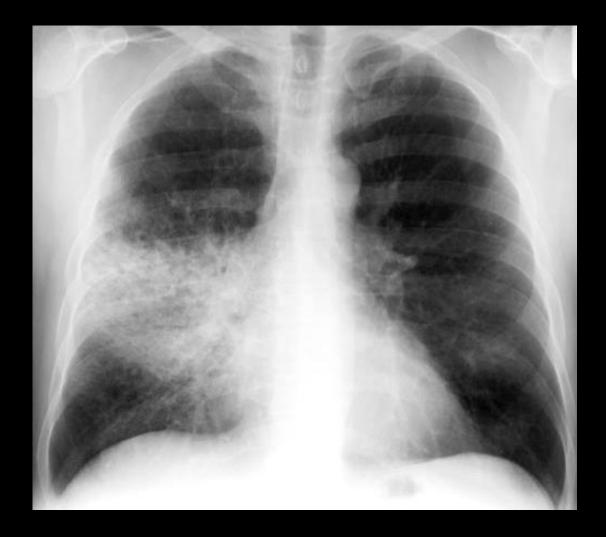

- What is silhouetted?
- Where is the abnormality?



Nodule

- A 59 year old female smoker complains of cough x 3 months. There is occasional clear phlegm.
- 32 pack year smoker
- Works cleaning homes
- No significant family history
- Physical exam is unremarkable
- CXR reveals a left upper lung nodule

Nodule

- What is the next best step in evaluation
 - A. Chest CT with contrast to characterize the nodule and lymph nodes
 - B. Surgical consultation for removal
 - C. CT-guided needle biopsy
 - D. Obtain prior chest imaging for comparison

Old imaging is your best friend!

- New versus old
- Stable versus growing
- It's worth the effort
 - Save unnecessary referrals and procedures
- Patient had nodule on CXR
 3 years prior; unchanged



Chronic SOB

• 68 year old gentleman with chronic SOB

- Dyspnea x 5 years
- Worsening and now notices when going to the mailbox at the end of the driveway
- He has occasional mild sputum production and wheezing
- 45 pack year smoker; down to ½ PPD
- Exam reveals a thin man, faint breath sounds; no wheezing
- You order spirometry which reveals
 - FVC 3.00 L, FEV₁ 1.80 L; FEV₁/FVC = 0.60
- CXR demonstrates the following

Chronic SOB

- Hyperinflated lungs
 - Visualize 11 posterior ribs
- Flattened hemidiaphragms

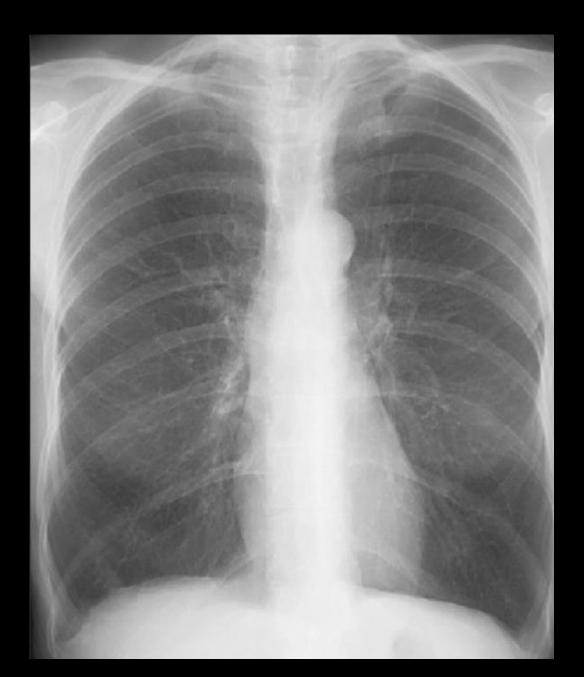

Chronic SOB

- Hyperinflated lungs
 - Visualize 11 posterior ribs
- Flattened hemidiaphragms
- Enlarged retrosternal space
- Clinical, spirometry and radiology findings consistent with:
 - COPD

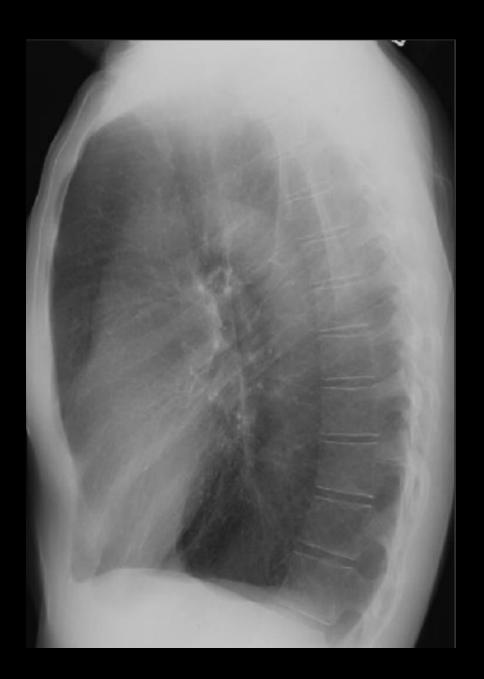

Acute SOB

- 65 year old man comes in with acute SOB
 - No fever or sweats. No viral URI symptoms
 - Chronic cough with intermittent sputum production. Not changed
 - No wheezing
 - No edema
 - PMH HTN, Diastolic dysfunction, COPD.
 - SH Smokes 1 PPD

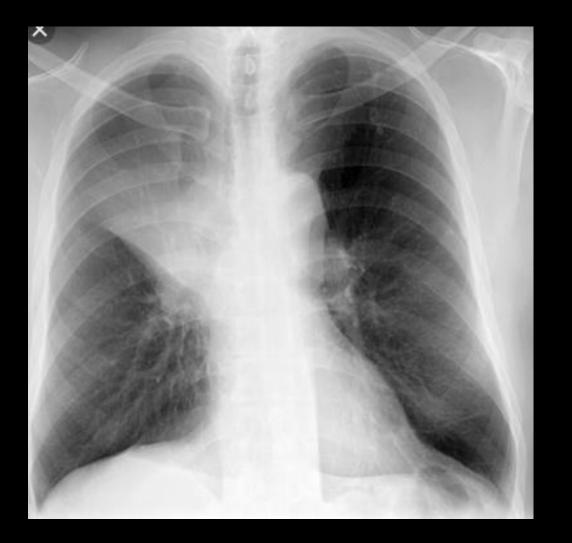

How I would describe the film...

- Pattern
 - Consolidation
 - Fades into ground glass
 - Very linear on one side!
- Distribution
 - Right upper part of the chest
 - Originates from hilum
- Silhouette sign
 - I can't see some of right hilar structures

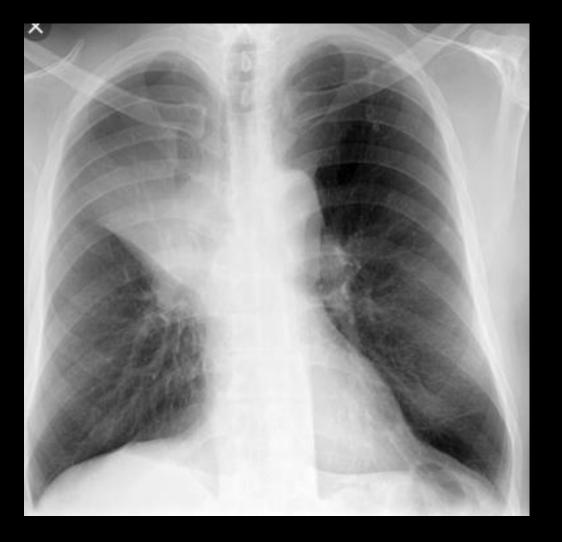

Next steps

- Which of the following is the appropriate?
- A. Start ceftriaxone and azithromycin
- B. Obtain non-contrast chest CT
- C. Obtain chest CT angiography to assess for PE
- D. Initiate Lasix
- E. Obtain LE dopplers

RUL Atelectasis – RUL mass obstructing RUL bronchus

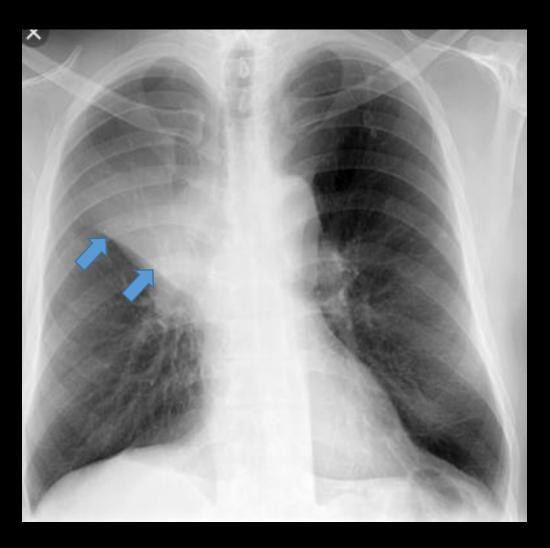

Atelectasis

- Collapse or incomplete expansion of the lung or part of the lung
- The lung affected will be *more* dense (loss of air)
- The lung itself will be smaller
 - Loss of air = loss of lung volume
- Signs of volume loss
 - Fissures pulled
 - Minor fissure in this case
 - Diaphragm pulled up
 - Mediastinal structures shifted toward
- Answer non-contrast CT scan

RUL Atelectasis – RML mass obstructing RML bronchus

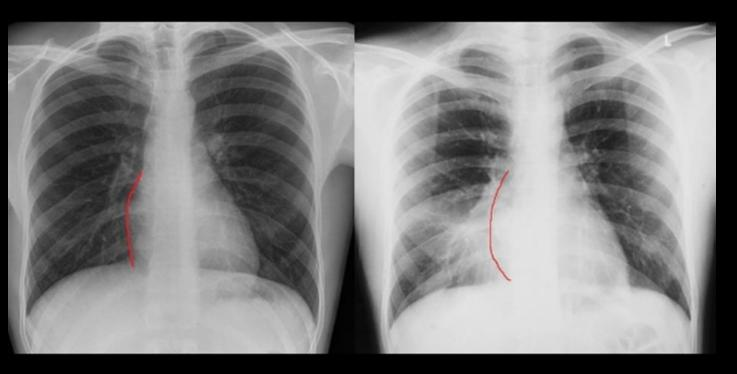

- Atelectasis
 - Can be subtle
 - RML atelectasis
 - Obscuring right heart border
 - RML bronchus mass noted
 - Lobar atelectasis (larger area)
 - Mucus plug; mass
 - Smaller areas of lung
 - More likely benign

Case

- 72 year old man c/o SOB and increasing LE edema x 1 week
 - Known CHF
 - 10 pound weight gain x 2 weeks
 - Mild wheeze
 - Sleeping with 3 pillows; baseline is 1-2 pillows

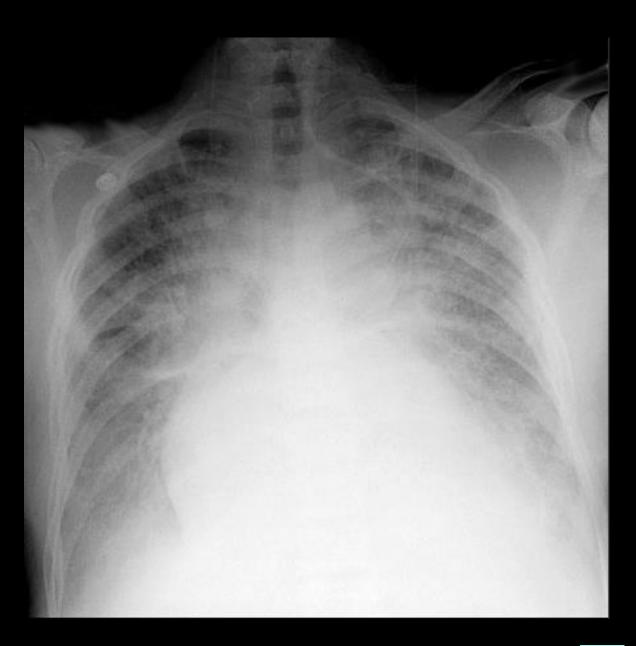



Case

- Pattern
 - Ground glass and consolidation
- Distribution
 - Diffuse
- Other findings
 - Enlarged cardiac silhouette
 - Hemidiaphragms silhouetted
 - Costo- and cardiophrenic angles blunted

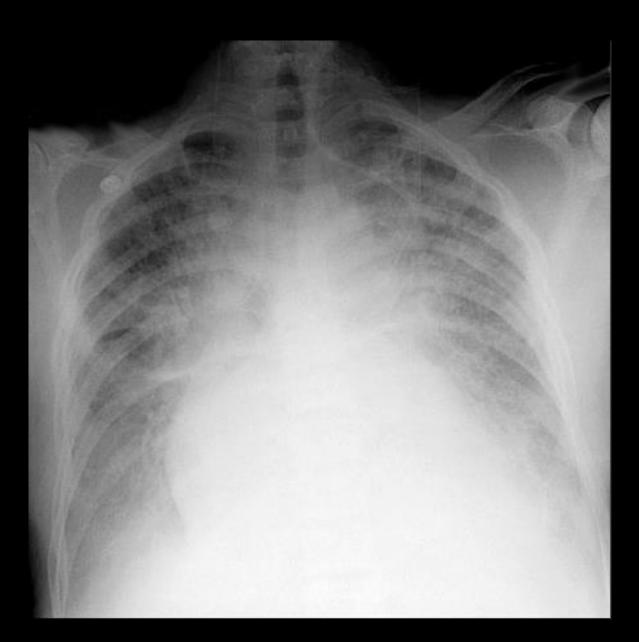



Case

Pattern

- Ground glass and consolidation
- Distribution
 - Diffuse
- Other findings
 - Enlarged cardiac silhouette
 - Hemidiaphragms silhouetted
 - Costo- and cardiophrenic angles blunted

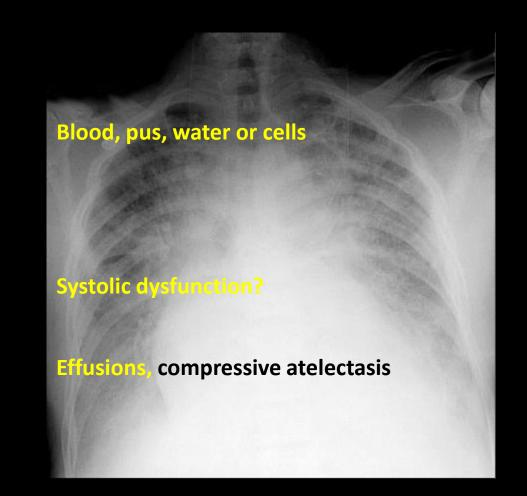



Case – Congestive Heart Failure

- Pattern
 - Ground glass and consolidation
- Distribution
 - Diffuse
- Other findings
 - Enlarged cardiac silhouette
 - Hemidiaphragms silhouetted
 - Costo- and cardiophrenic angles blunted

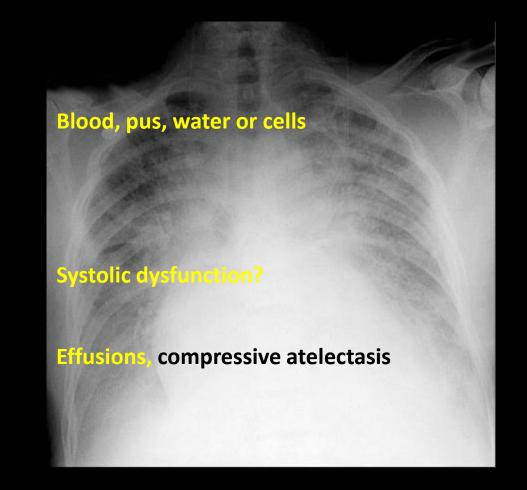



Congestive heart failure

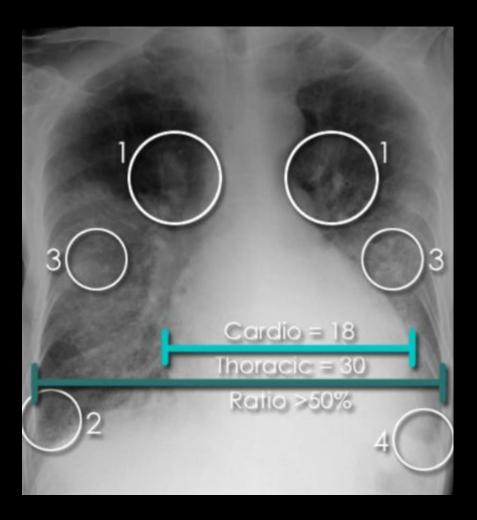

- Cardiomegaly
- 1. Upper vessel enlargement = pulmonary venous hypertension
- 2. Septal lines (Kerley B)
- 3. Consolidation = edema
- 4. Blunting costophrenic angles = effusions +/- some atelectasis



Other heart stuff...

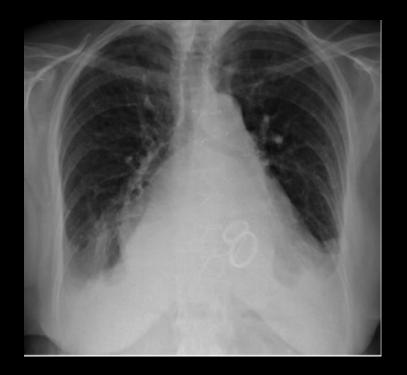

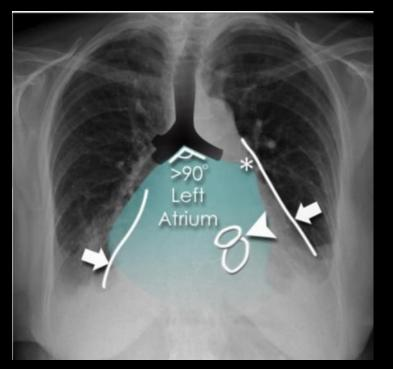

Left atrial enlargement

- Heart borders noted
- "2nd" right heart boarder = L atrium
- Main carina splayed > 90 degrees
 - LAE or subcarinal node



Weight loss

- 61 year old veteran comes to ED due to 15 pound weight loss.
- He states he is hungry but having difficulty swallowing food.
- He appears mildly malnourished and his pants are loosely fitting.

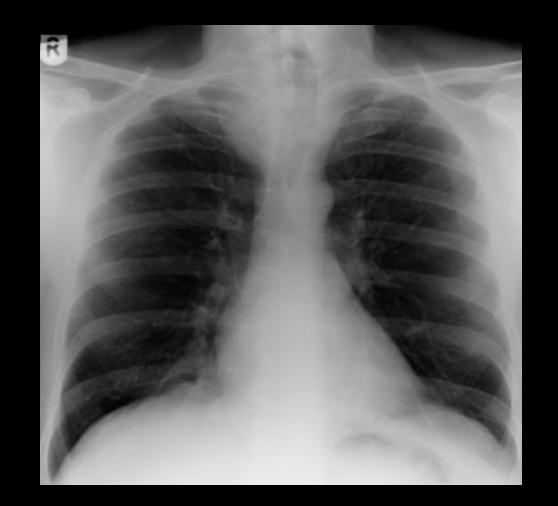



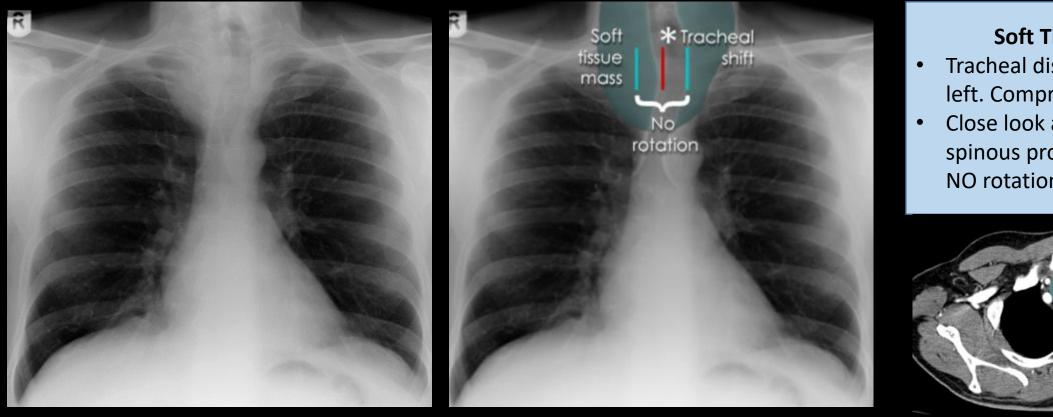

Soft Tissue Mass

- Tracheal displacement to the left. Compressing esophagus
- Close look at trachea and spinous processes suggest NO rotation

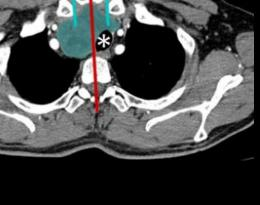



"I got a fever"

- 26 year old woman
- 5 days of fever, chills and sweats
- Mild decrease in appetite
- Minor cough, not productive
- IVDU
- Today, she came to ED because of pleuritic chest pain on the right side

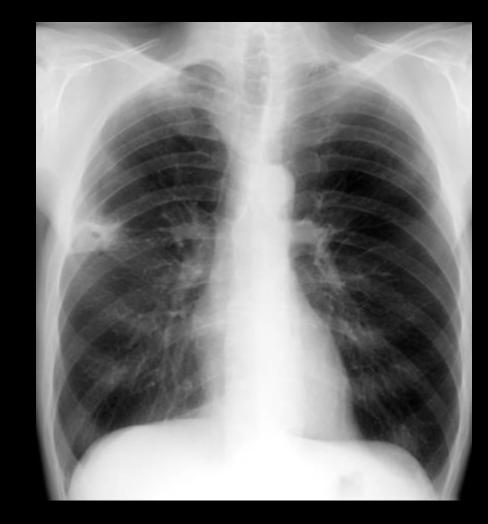



What is the best action at this time?

- A. Echocardiogram
- B. Chest CTA to assess for PE
- C. Chest tube placement
- D. Azithromycin x 5 days with close PCP follow up
- E. Ibuprofen and more Cowbell

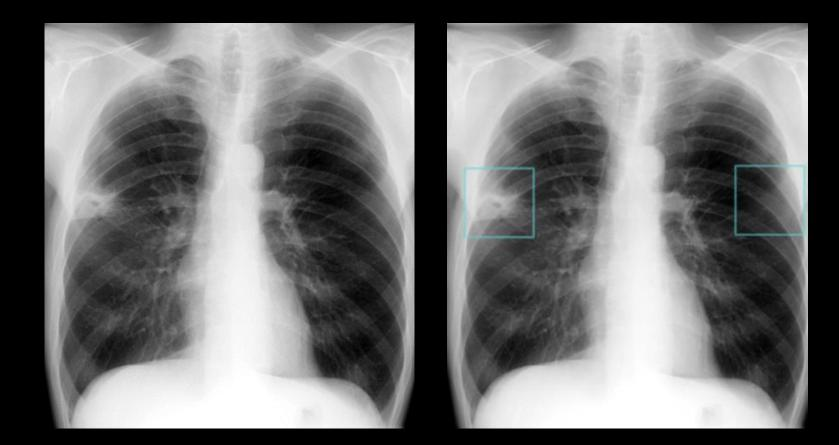

Unilateral Mid-lung zone abnormality

- Peripheral ill-defined nodule/cavitation?
- Otherwise normal
- Diagnosis Septic emboli from right sided **endocarditis**



Final Case: SOB x 6 weeks

- 35 year old man has had fevers, SOB and weight loss over the last 6 weeks
- He has to stop on the 2nd floor of his apt building (normally no issues to get to 4th floor).
- Lost 10 pounds

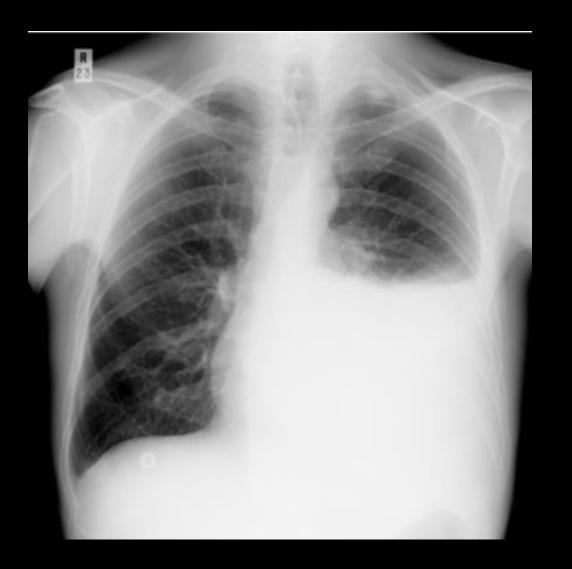



Case – CXR assessment

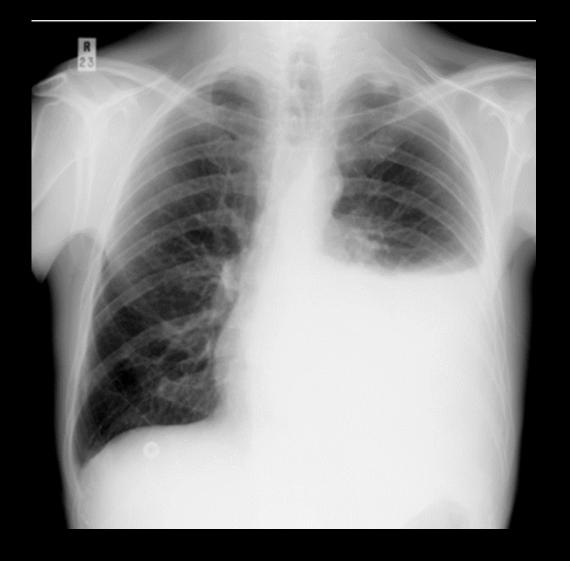

- Very dense opacity in left lower chest
- Curvilinear border superiorly
- Pleural effusion or LLL atelectasis?



Case – Large pleural effusion

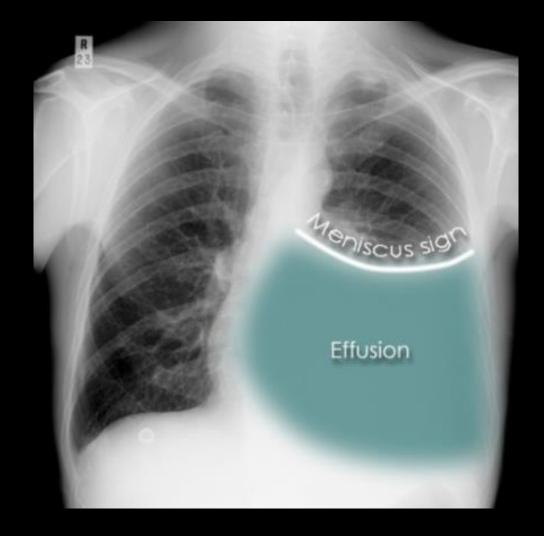

• Effusions

- Mass effect pushes thoracic structures away
- Meniscus sign superiorly suggest fluid
- Atelectasis
 - Volume loss pulls thoracic structures toward
 - Lobar collapse can result in sharp linear edge to dense, deflated lung
- Diagnosis Large left pleural parapneumonic effusions. Chest tube placed



White out

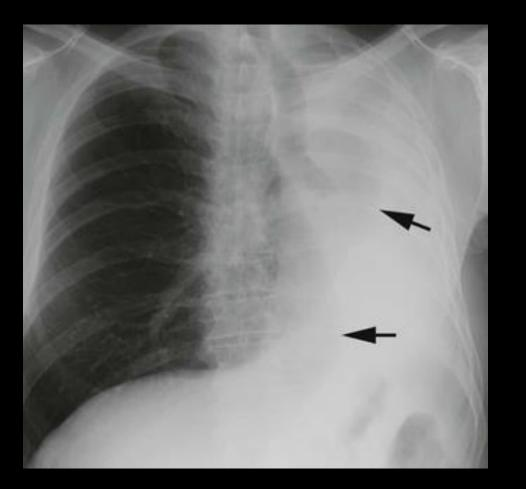

• Atelectasis

- "White out" on left side of the chest
- Thoracic structures shifted TOWARD the atelectic area
 - Volume loss



White out

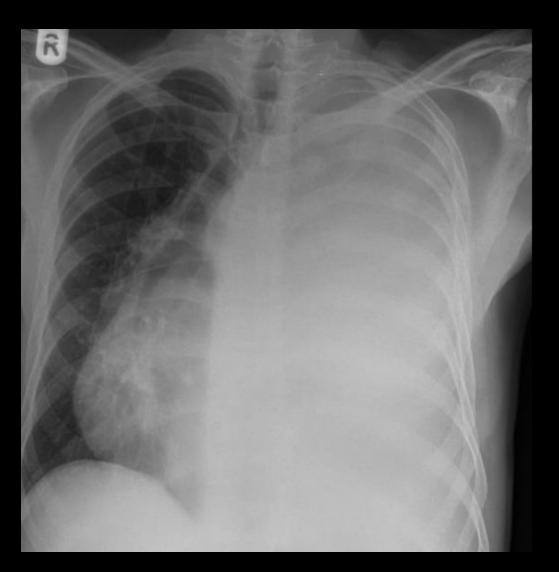

- Massive pleural effusion
 - "White out" on left side of the chest
 - Thoracic structures shifted AWAY from the effusion
 - Mass effect



Thank you!!! Please send me an email if you have any questions alladag@ohsu.edu