



Orthopaedic Oncology Sins to Avoid

lan D. Dickey, MD, FRCSC

Assistant Professor

University of Maine – University of Colorado

June 23, 2022



Pearl #1- Bone

- Most common primary tumor of bone
 - Myeloma/Plasmacytoma
- Most common tumor of bone METS!!!
 - PT Barnum Loves Kids
 - T & K BLEED A LOT!!!
 - Know Enneking X-ray Criteria
 - Where, Action, Response & Content

Pearl #1- Bone

- Bone Scan can be negative in Myeloma/Kidney
- Differential OOEE
- Most common tumor of bone
 - METS
 - PT Barnum Loves Kids
 - T & K BLEED A LOT!!!
 - Know Enneking X-ray Criteria
 - Where, Action, Response & Contents

Pearl #2 – Soft Tissue Masses

- MORE COMMON 6 to 8 times
- Often painless versus bone
- Most are benign small; superficial; mobile
- However...RARE...bad things:
 - Large > 5cm
 - Deep
 - Firm
 - Fixed

Pear #3 - Pain

 Malignant Soft Tissue painless; Malignant bone tumors painful!

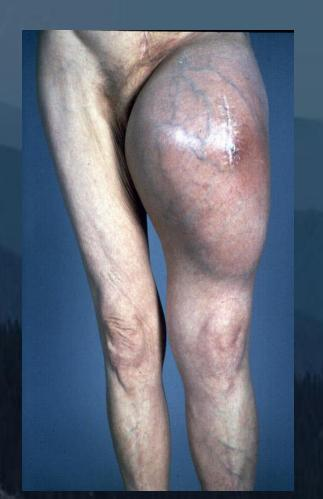

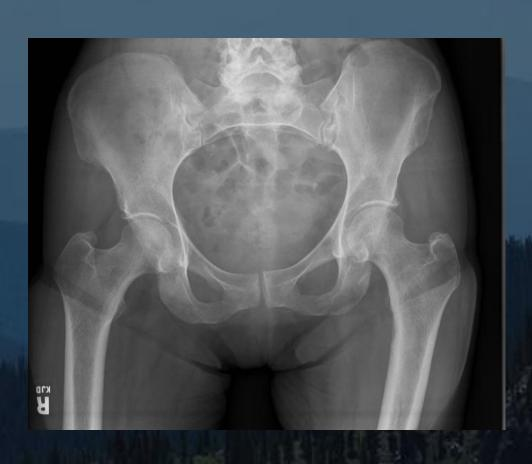

Pear #4 - Approach

HAVE ONE!

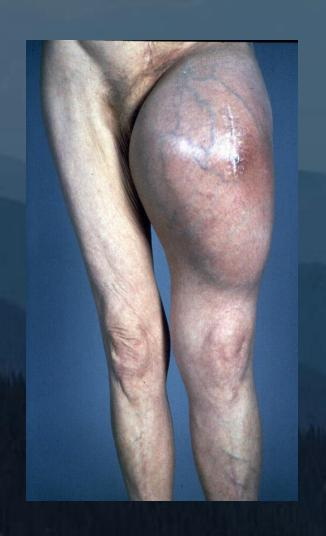

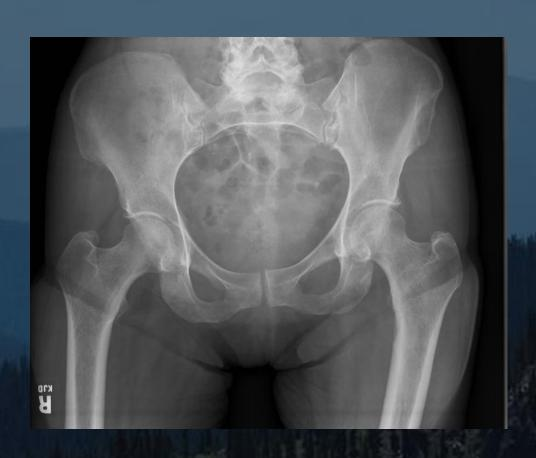

Pearl #5 - Biopsy

- LAST THING THAT IS DONE!
- NEVER TRANSVERSE!
- DONE THEN STOP!

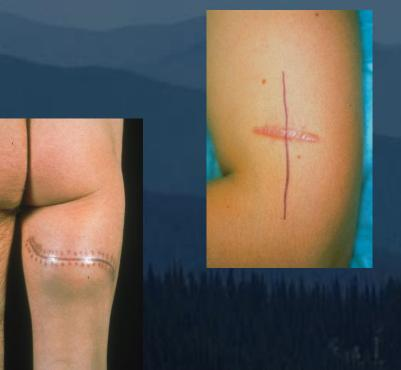

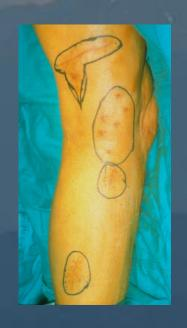

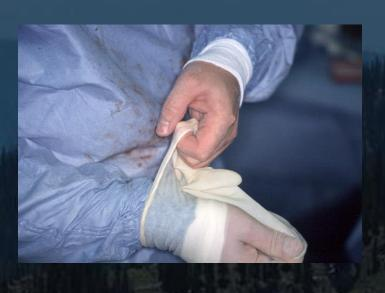

Recognition of Sarcomas

• Difficult because.....RARE!

Lipoma **Muscle strain**

Ganglion Hematoma Infection Stress fx **Tendonitis**

Recognition of Sarcomas

Difficult because.....RARE!

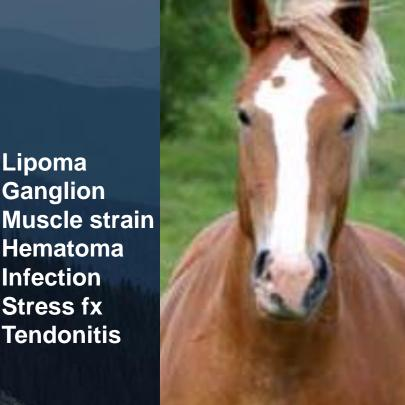



Malignancy!

3 Main Treatment "Phases": Phase I- Recognition

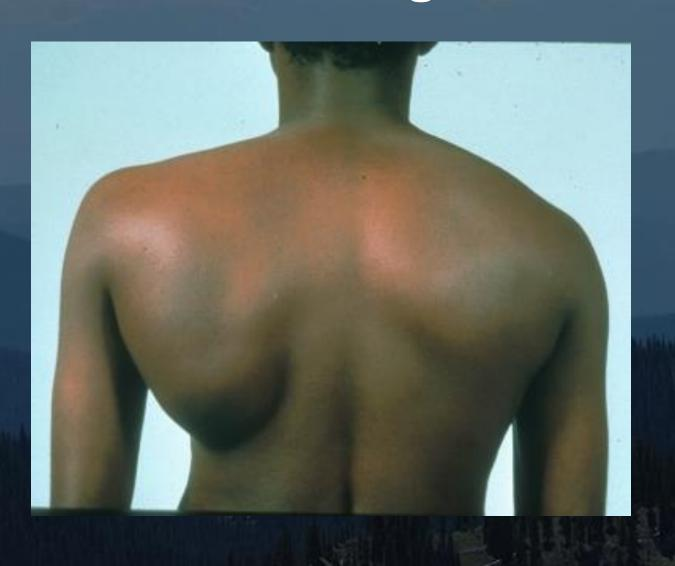

Phase II - Obtain Diagnosis

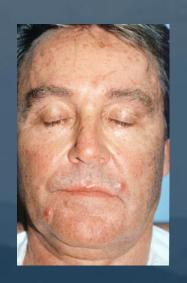

#1 Exam; H&P

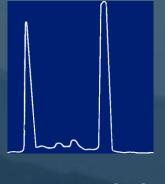

#2 Labs

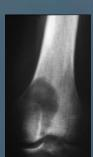

#3 Imaging

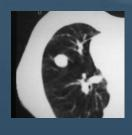

#4 Staging

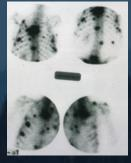

#5 Differential Diagnosis

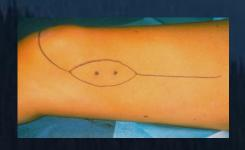

LAST #6 Biopsy

Phase III- Definitive Treatment

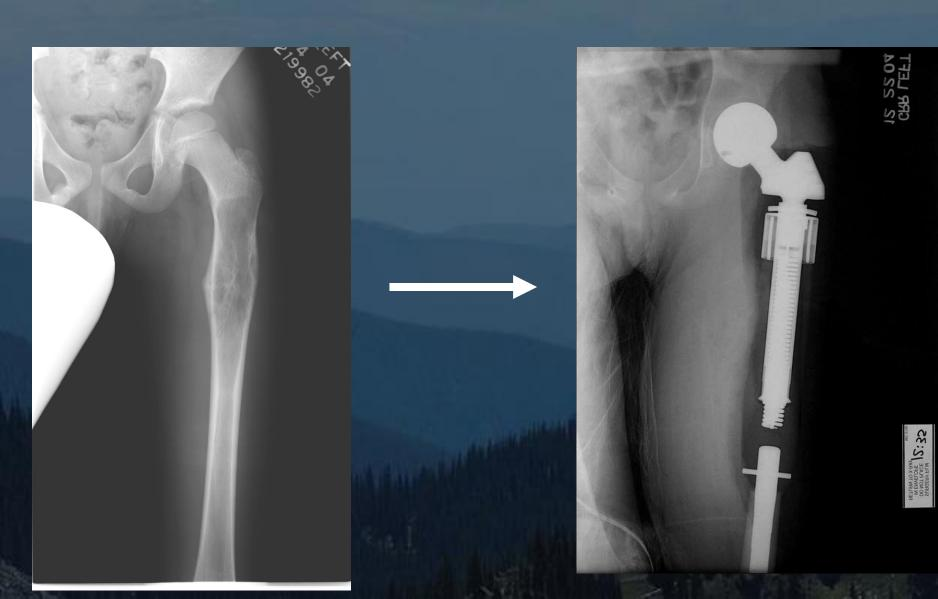

Recognition

• Difficult because.....RARE!

Annual incidence in U.S.:

Lipomas......300,000

Soft tissue sarcomas......8,300

Bone sarcomas......2,500

Acta Orthop Scand. 1983 Dec;54(6):929-34 Cancer Facts and Figures, ACS, 2004

Practicing Orthopedic Practice

- Less than 1 sarcoma every 3 years
 - 2,400 primary bone sarcoma
 - 8,300 primary soft tissue sarcomas
- However....remember bone metastases
 - 1.5 million new cancer patients
 - ~ 24-40% patients present with bone mets and no prior diagnosis of cancer
 - PT B L K
 - You will see these patients!

Work-up of Bone Tumors

- History&Physical
- Laboratory data
- Radiographic studies
- Staging
- DDx
- Biopsy

Broad Differential

Definitive Diagnosis

Work-up of Bone Tumors

History - AGE!!!

• OOEE < 20; MMOE > 20; MMLC > 40

Bone Tumors: Age 0-5 years

- Osteomyelitis
- Osteosarcoma
- EG Histiocytosis
- Ewing's
- Wilm's metastases
- Neuroblastoma
- Leukemia
- Rhabdomyosarcoma

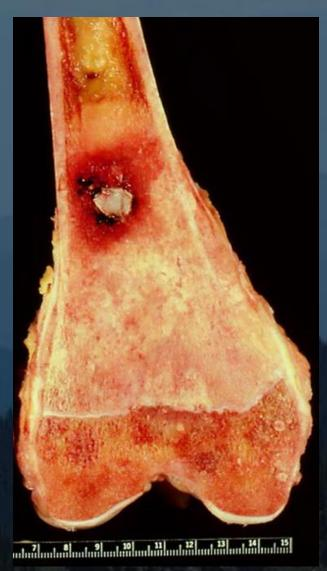

Bone Tumors: Age 5-20 years

- Osteomyelitis
- Ewing's
- Osteosarcoma
- Osteoid osteoma
- EG
- UBC, ABC
- Fibrous dysplasia
- Non-ossifying fibroma

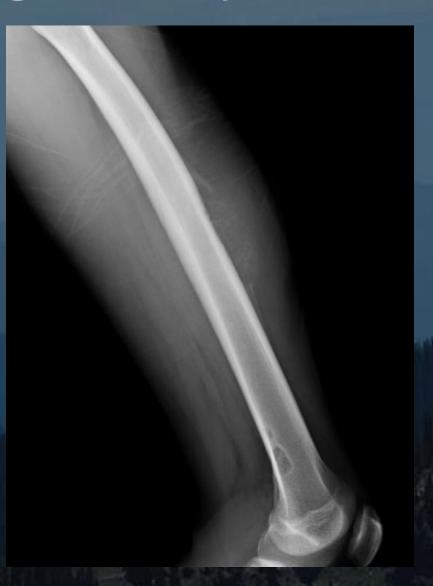

Bone Tumors: Age >20 years

- Giant cell tumor
- Myeloma
- Metastasis
- Osteosarcoma
- Ewing's
- Chondrosarcoma

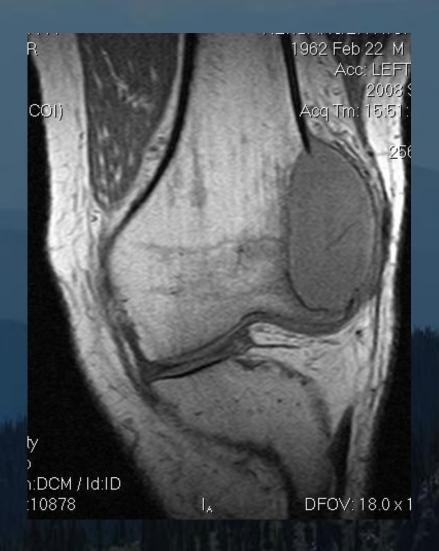

Bone Tumors: Age >40 years

- Metastasis
- Myeloma
- Lymphoma
- Chondrosarcoma

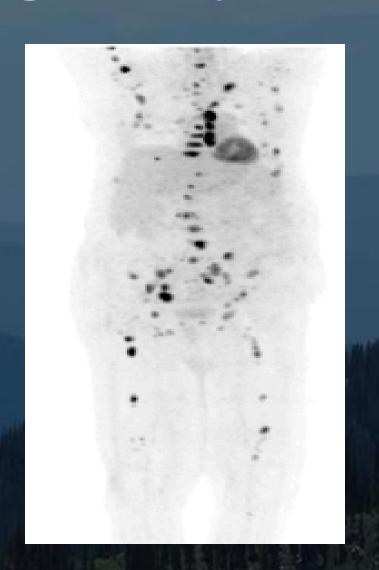

Bone Tumors: Pain Quality

- Deep, aching
- Constant, progressive
- Night pain
- Referred pain
- Weightbearing pain

Bone Tumors: ROS

- Weight loss
- Night sweats
- Trauma
- Prior h/o CA

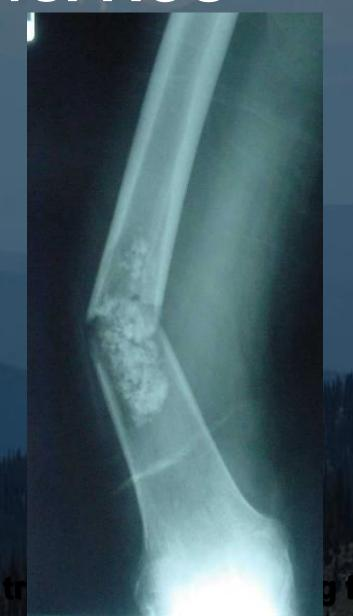

Bone Tumors:Reason for Presentation?

- Mass
- Deformity
- Fracture
- Incidental Finding

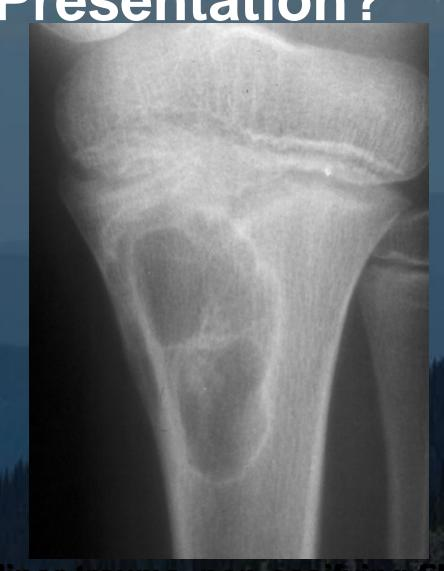

Minor trauma, non-ossifying fibror

Family History

Pitfalls to Avoid:

Symptoms attributed to:

- Arthritis, inflammation
- Minor trauma
- Other procedures
- Other conditions
- Prior diagnoses/Red Herrings

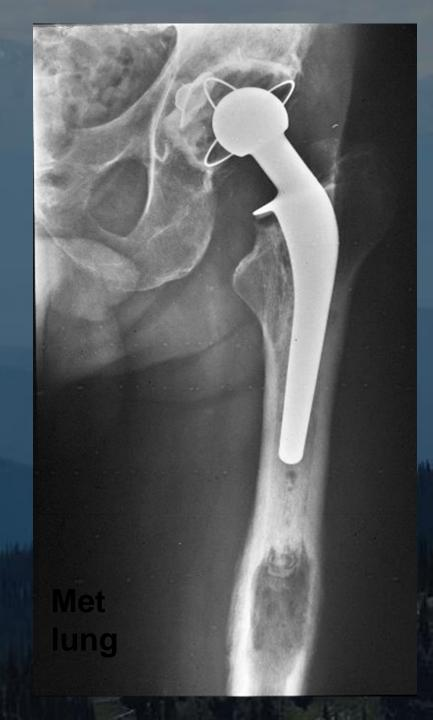

Work-up of Bone Tumors

- History
- Physical exam
- Laboratory data
- Radiographic studies
- Staging
- DDx
- Biopsy

Broad Differential

Definitive Diagnosis

Bone Tumors: Physical Exam

- General exam
- Local exam
 - NV status
 - Symmetry
 - Skin changes
 - Temperature
 - Drainage
 - ROM
 - Lymphadenopathy

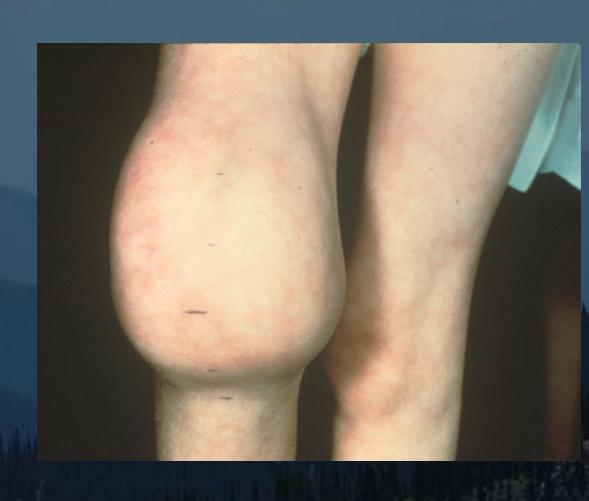

Work-up of Bone Tumors

- History
- Physical exam
- Laboratory data
- Radiographic studies
- Staging
- DDx
- Biopsy

Broad Differential

Definitive Diagnosis

Bone Tumors: Laboratory Data

- CBC; INR
- Chemistry
- Alk Phos
- Ca++
- ESR
- PSA/TSH/FT4
- U/A
- SPEP/UPEP
 - 24 hr urine for Bence-Jones protein

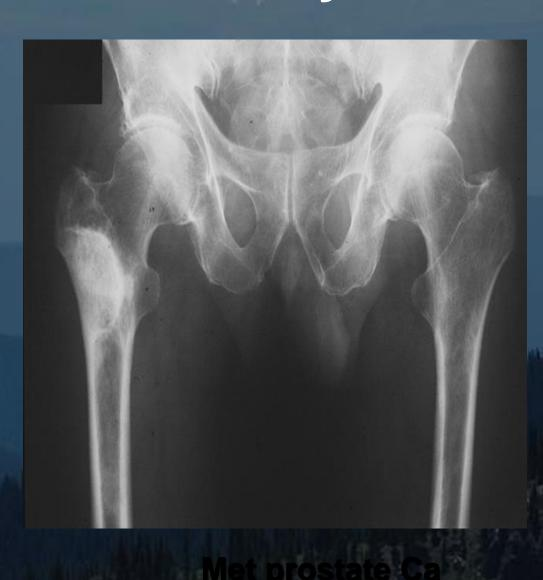

1 Alkaline Phosphatase

Marker of bone turnover

- Osteosarcoma
- Paget's disease
- Myeloma
- Metastases

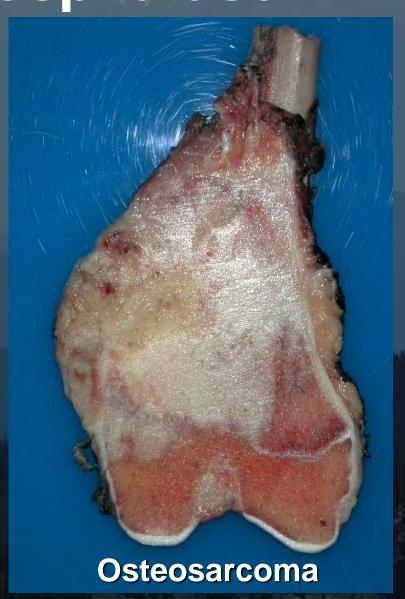

↑ Serum Calcium

- Myeloma
- Metastases
- Hyperparathyroidism

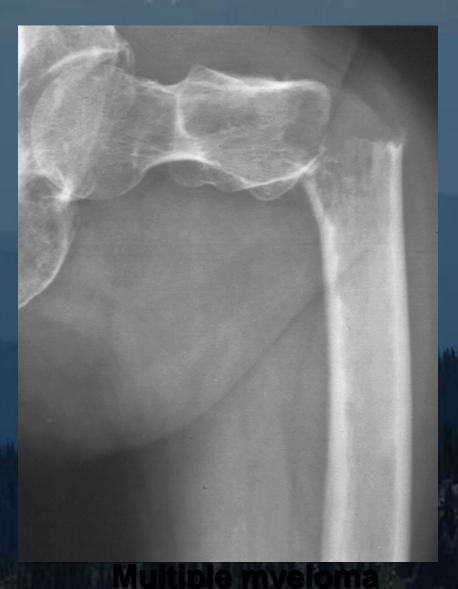

↑ ESR/CRP

- Osteomyelitis
- Ewing's

sarcoma

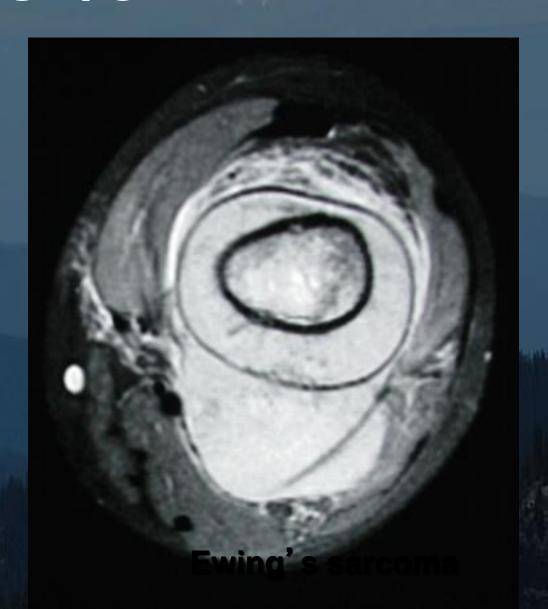

Work-up of Bone Tumors

- History
- Physical exam
- Laboratory data
- Radiographic studies
- Staging
- DDx
- Biopsy

Broad Differential

Definitive Diagnosis

Bone Tumors: Radiographic Studies

 A plain x-ray is the single most important test

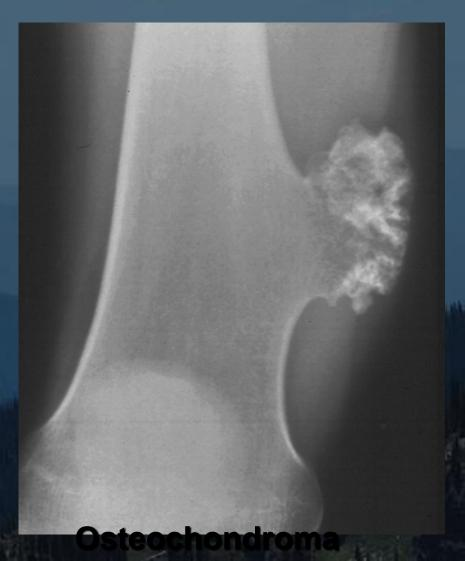

Radiographic Studies Rule of 2's

• 2 views; 2 joints

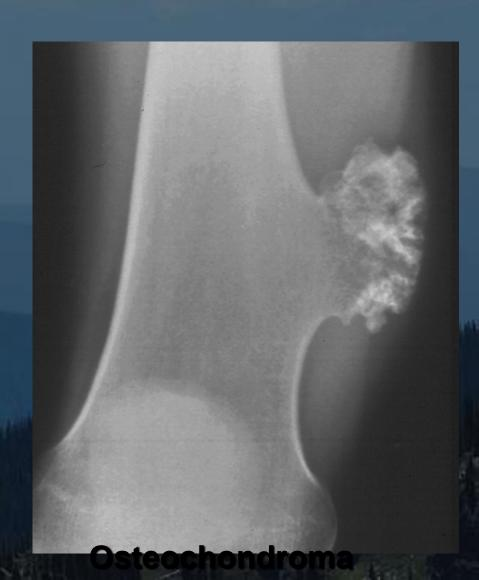

Plain Radiograph Assessment: Enneking Critera

- Where is it?
- Action what's it doing to bone; lytic,
 blastic; zone of transition?
- Response what's bone doing to it?
- Contents what's in it?

Where is it - Epiphysis

Giant cell tumor

Chondroblastoma

 Clear cell chondrosarcoma

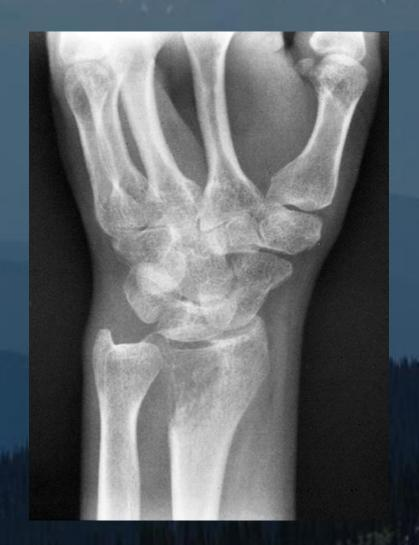

Giant cell tumor

Where is it - Metaphysis

- Osteosarcoma
- Enchondroma
- ABC, UBC, NOF
- Chondrosarcoma

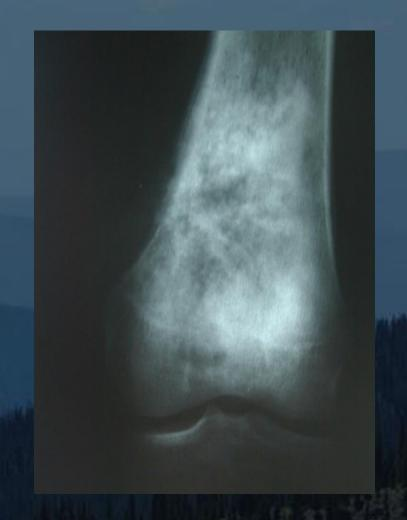

Osteosarcoma

Where is it - Diaphysis

- Ewing's
- Adamantinoma
- EG
- Enchondroma
- Osteoid osteoma
- Fibrous dysplasia

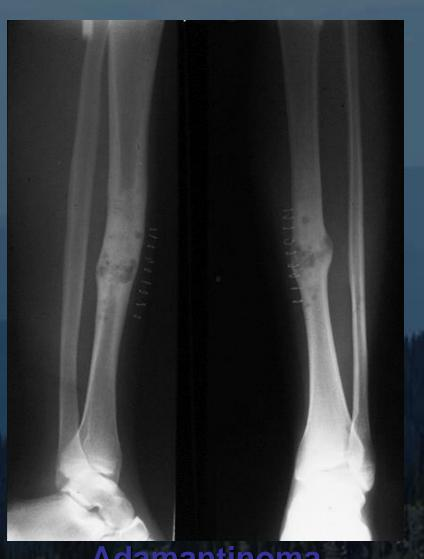

What Is It Doing to Host Bone?

- Lytic
- Blastic
- Mixed
- Permeative
- Transition

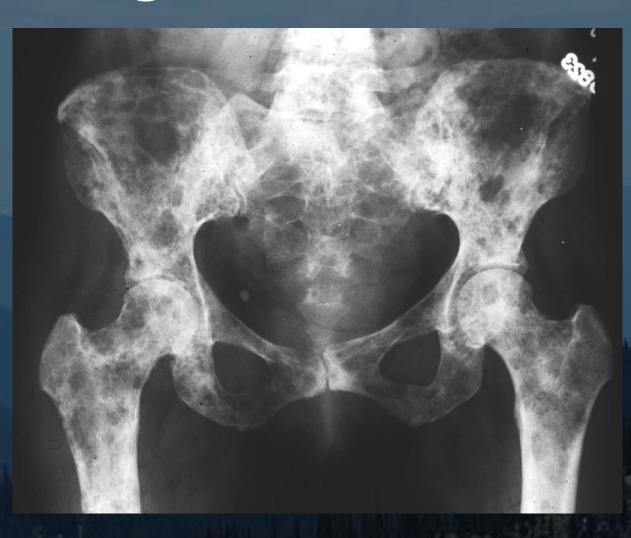

"Blastic" Prostate cancer

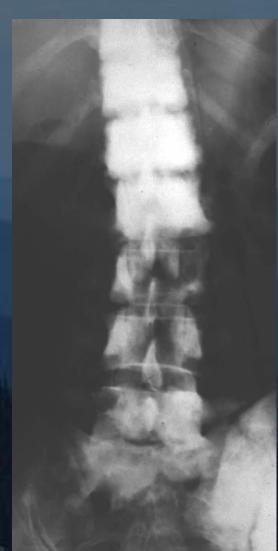

"Lytic" Lung Cancer

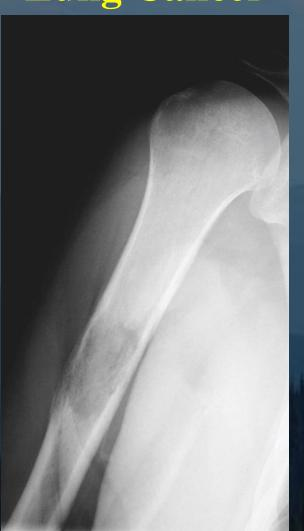

Myeloma

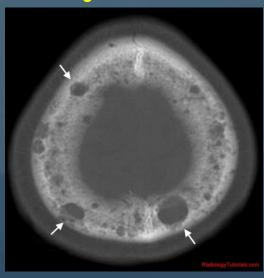

How Is the Host Responding?

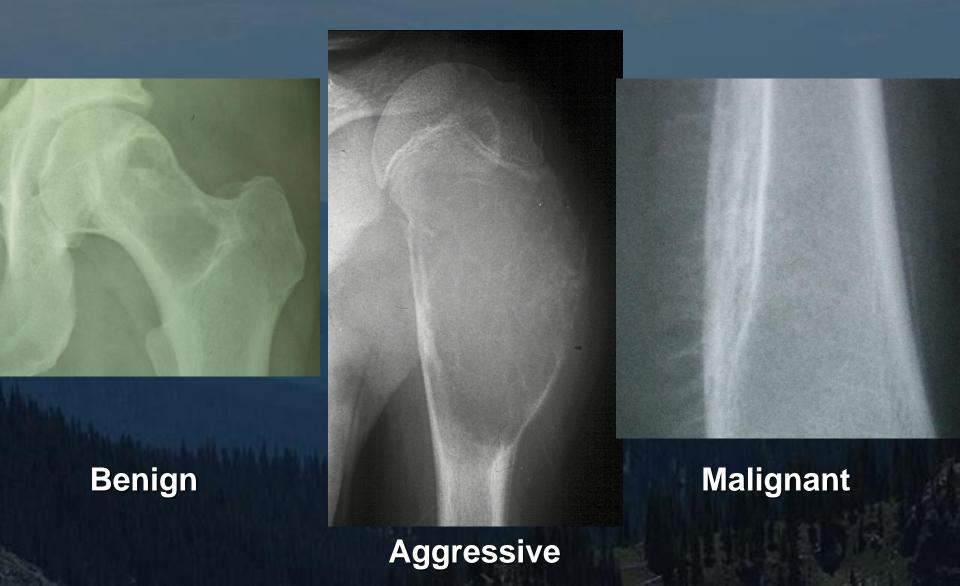

What Is in It?

- Radiolucent ...non-specific
- Calcified ...cartilage
- Ossified...bone forming neoplasm

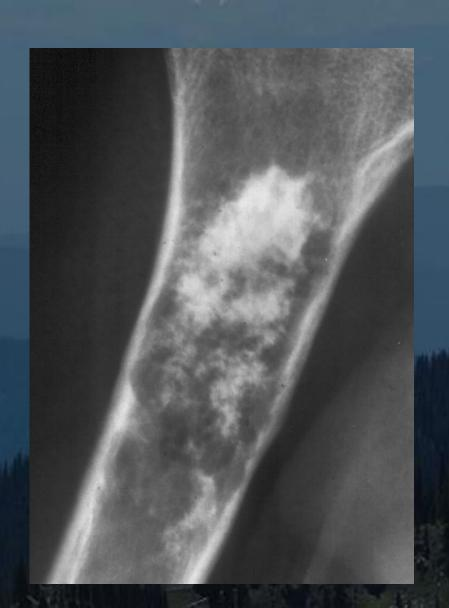

CT – Superior for Bone:

- Assess Complex anatomy
- Soft tissue calcification
- Cortical/bony evaluation
- Surgical planning

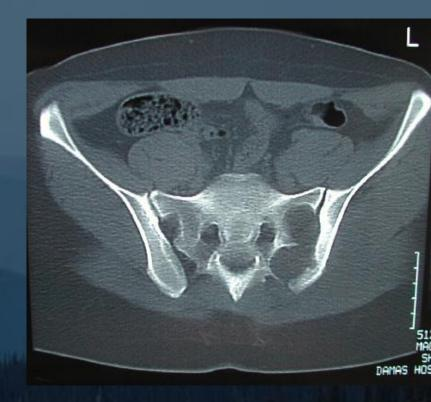

MRI:

- Extent of:
 - Marrow changes
 - Soft tissue involvement
 - Edema

- Signal characteristics
 - Areas of tumor necrosis
 - Cystic lesions

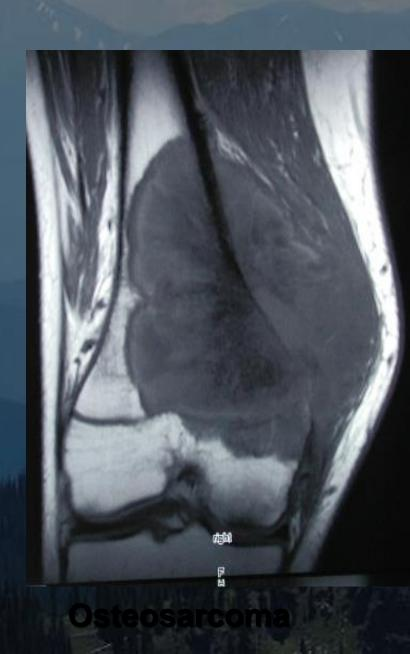

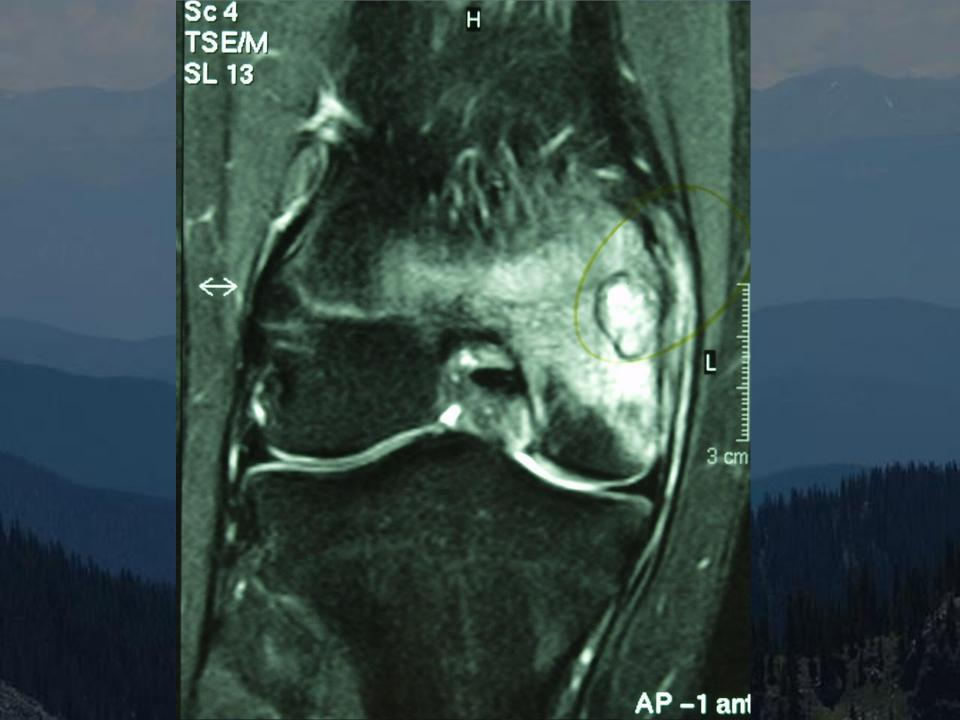

Pitfalls to Avoid:

Look carefully at the x-ray...

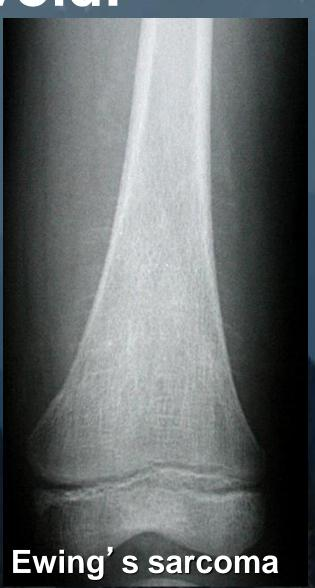

Pitfalls to Avoid:

Get two views

Ewing's sarcoma

Periosteal reaction

Work-up of Bone Tumors

- History
- Physical exam
- Laboratory data
- Radiographic studies
- Staging
- DDx
- Biopsy

Broad Differential

Definitive Diagnosis

Bone Scintigraphy: Staging Study

- Identify osseous metastases
- Extent bone involvement
- Can be negative in myeloma and aggressive tumors

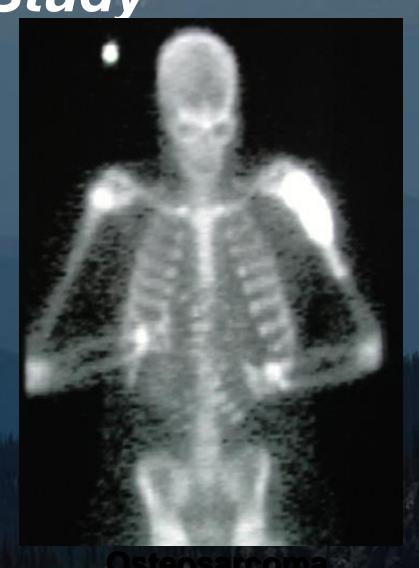

Osteosarcoma

Computed Tomography: Chest /Abd/Pelvis

- Pulmonary
- Mets
- Kidney tumor
- Other lesions

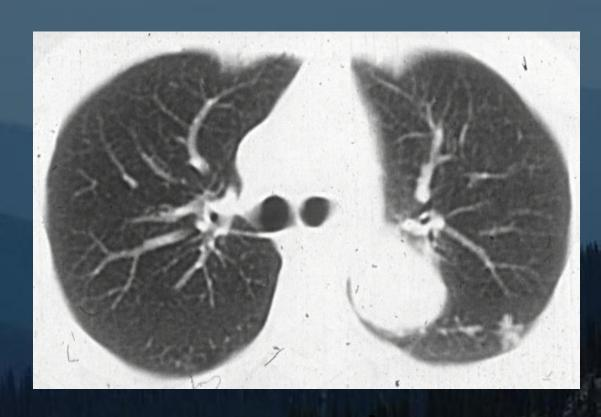

Metastatic Ewing's sarcoma

Occult Mets: Diagnosis with PET

- Early mets can be missed on bone scan which detects osteoblastic response as opposed to tumor itself
- PET: measures metabolic activity of tumor; high grade malignancies with greater FDG uptake

PET Detection of Bone Metastases

- Data: as sensitive as bone scan for breast and lung mets but superior in specificity
- Not reliable in prostate and renal cancers
- Difficult to detect skull mets due to brain activity

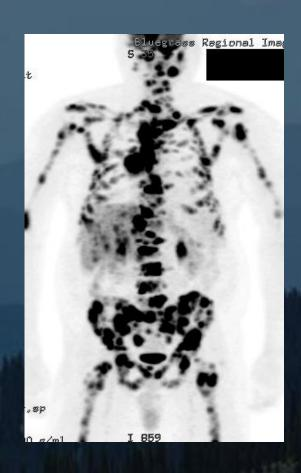

Work-up of Bone Tumors

- History
- Physical exam
- Laboratory data
- Radiographic studies
- Staging
- DDx
- Biopsy

Broad Differential

Definitive Diagnosis

Work-up of Bone Tumors

History - AGE!!!

• OOEE < 20; MMOE > 20; MMLC > 40

Cartilage Lesions

- Most common bone tumor referral
- Aggressive signs:
 - Endosteal scalloping
 - Soft tissue extension
 - Surrounding edema
 - Myxoid Change

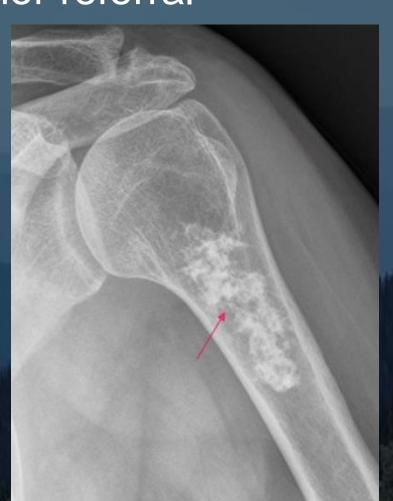

Cartilage Lesions

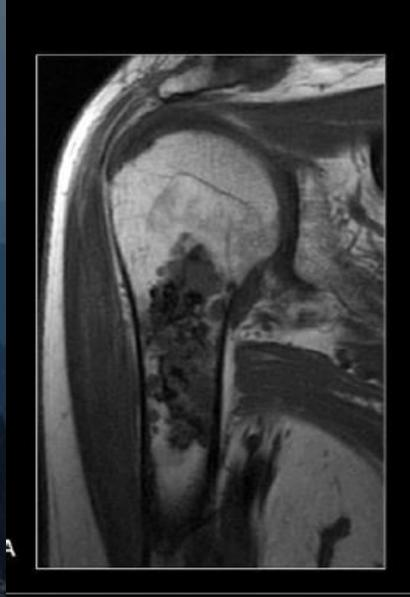

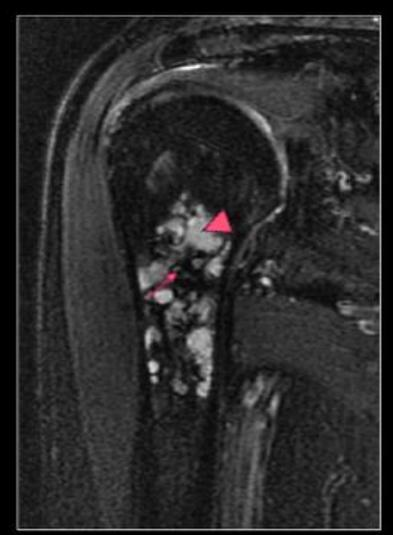

3

Cartilage Lesions

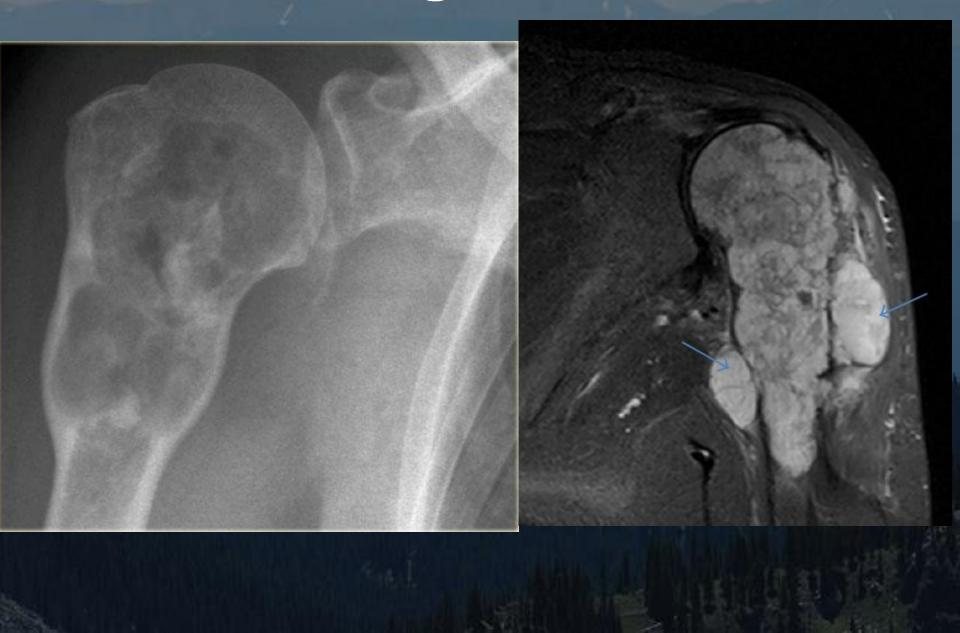

SOFT TISSUE SARCOMA Annual Incidence in the U.S.

8,300

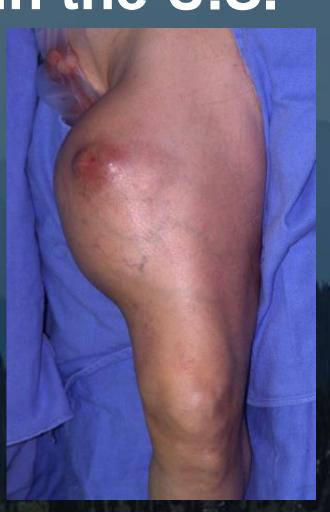

Pearl #2 – Soft Tissue Masses

- MORE COMMON 6 to 8 times
- Often painless versus bone
- Most are benign small; superficial; mobile
- However...RARE...bad things:
 - Large > 5cm
 - Deep
 - Firm
 - Fixed

SOFT TISSUE SARCOMA

Distribution

50% Extremities

15% Retroperitoneum

15% Viscera

10% Trunk

10% other

Work-up of Soft Tissue Tumors

- History
- Physical exam
- Laboratory data
- Radiographic studies
- Staging
- DDx
- Biopsy

Broad Differential

Definitive Diagnosis

SOFT TISSUE SARCOMA History

- 1. How long has mass been present?
- 2. Is mass increasing in size/fluctuate in size?
- 3. Is mass painful?
- 4. Has there been penetrating or nonpenetrating trauma?

Work-up of Soft Tissue Tumors

- History
- Physical exam
- Laboratory data
- Radiographic studies
- Staging
- DDx
- Biopsy

Broad Differential

Definitive Diagnosis

SOFT TISSUE SARCOMA Physical Exam

- Local
- Determine size, depth, consistency, mobility of mass
- Motion contiguous joints
- Weakness/sensory loss
- Pulses/bruit
- Trans-illuminate

SOFT TISSUE SARCOMA Physical Exam

- Regional lymph glands
- Hepatosplenomegaly

Pearl #2 – Soft Tissue Masses

- MORE COMMON 6 to 8 times
- Often painless versus bone
- Most are benign small; superficial; mobile
- However...RARE...bad things:
 - Large > 5cm
 - Deep
 - Firm
 - Fixed

SOFT TISSUE SARCOMA Evaluation

Malignancy

- large (>5 cm)
- firm, deep
- Fixed
- Moderate tenderness
- Regional adenopathy

Benign

- small
- superficial
- mobile

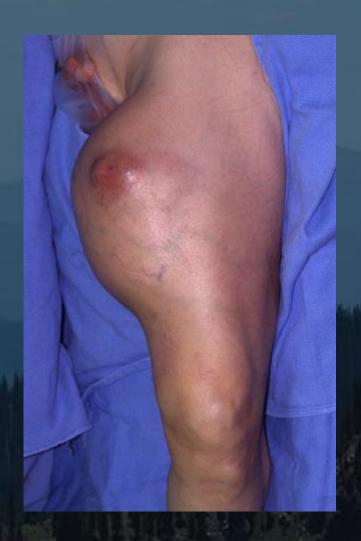

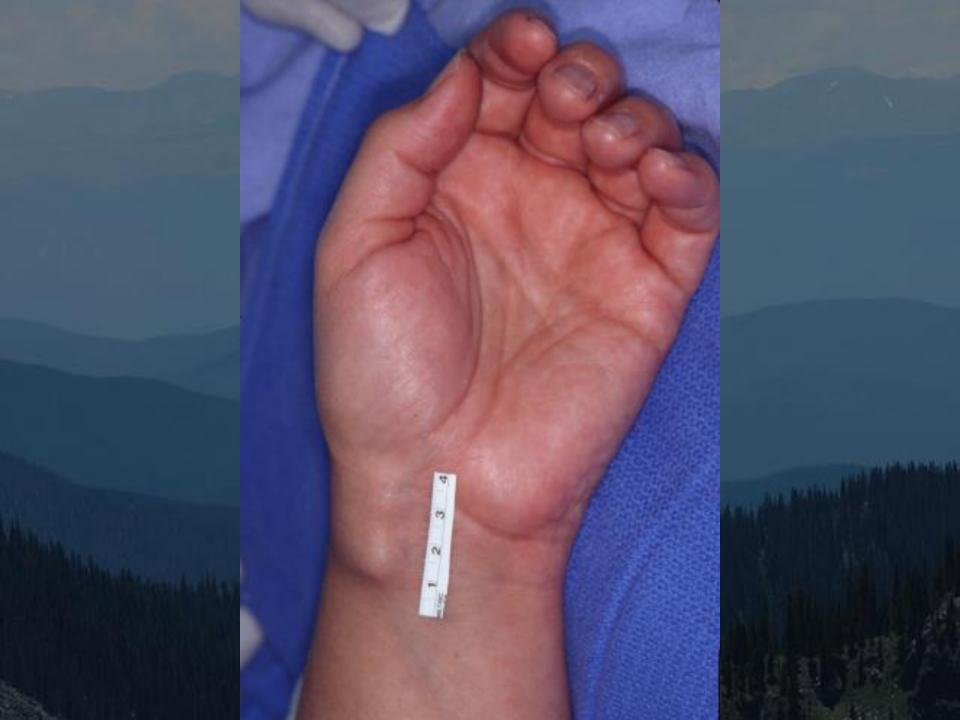

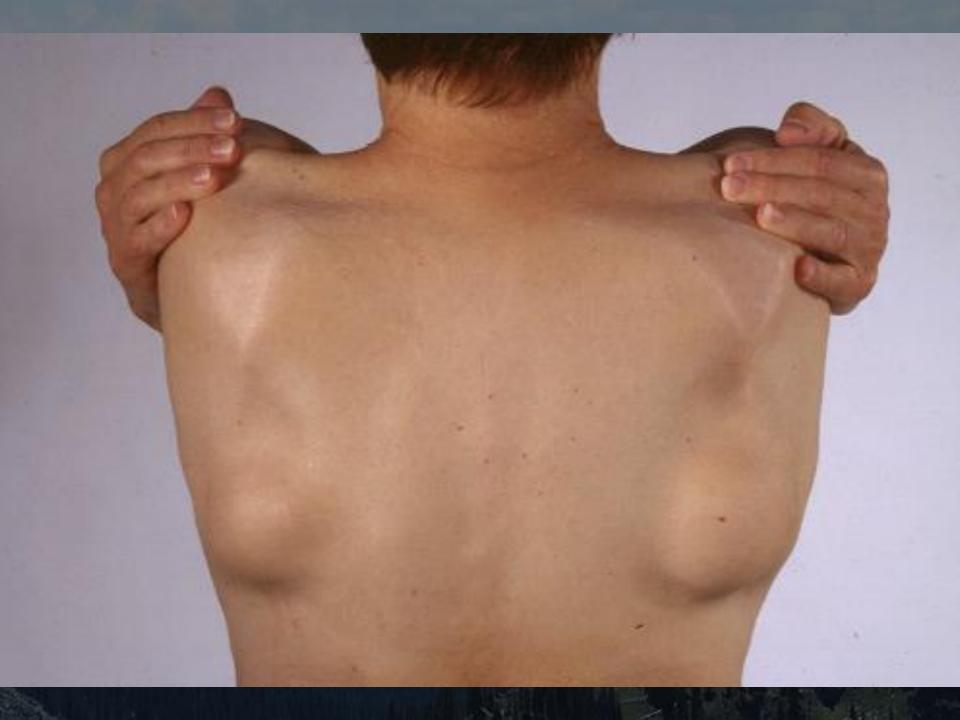

Work-up of Soft Tissue Tumors

- History
- Physical exam
- Laboratory data
- Radiographic studies
- Staging
- DDx
- Biopsy

Broad Differential

Definitive Diagnosis

Soft Tissue Tumors: Laboratory

- CBC; INR
- Chemistry
- Ca++; LDH
- ESR; CRP

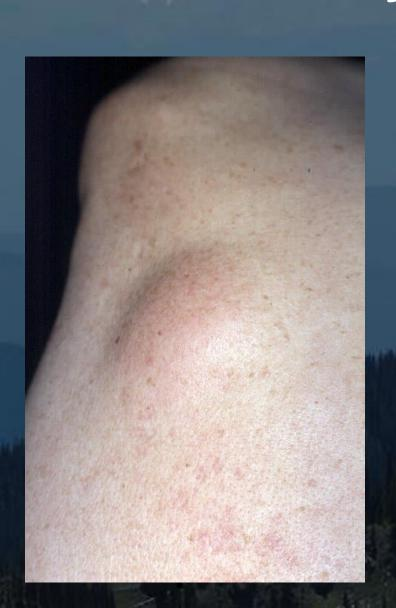

Work-up of Soft Tissue Tumors

- History
- Physical exam
- Laboratory data
- Radiographic studies
- Staging
- DDx
- Biopsy

Broad Differential

Definitive Diagnosis

SOFT TISSUE SARCOMA Evaluation

- Must know extent of local disease
 - Depth
 - Size
 - Consistency
 - Proximity to structures
 - Pathological diagnosis
 - Metastatic disease

SOFT TISSUE SARCOMA Evaluation

Imaging
Dual plain radiographs:

- Alteration in size
- Alteration in fascial plains
- Calcification
- Extrinsic compression/scalloping of bone
- Periosteal reaction
- Well circumscribed, fat density location

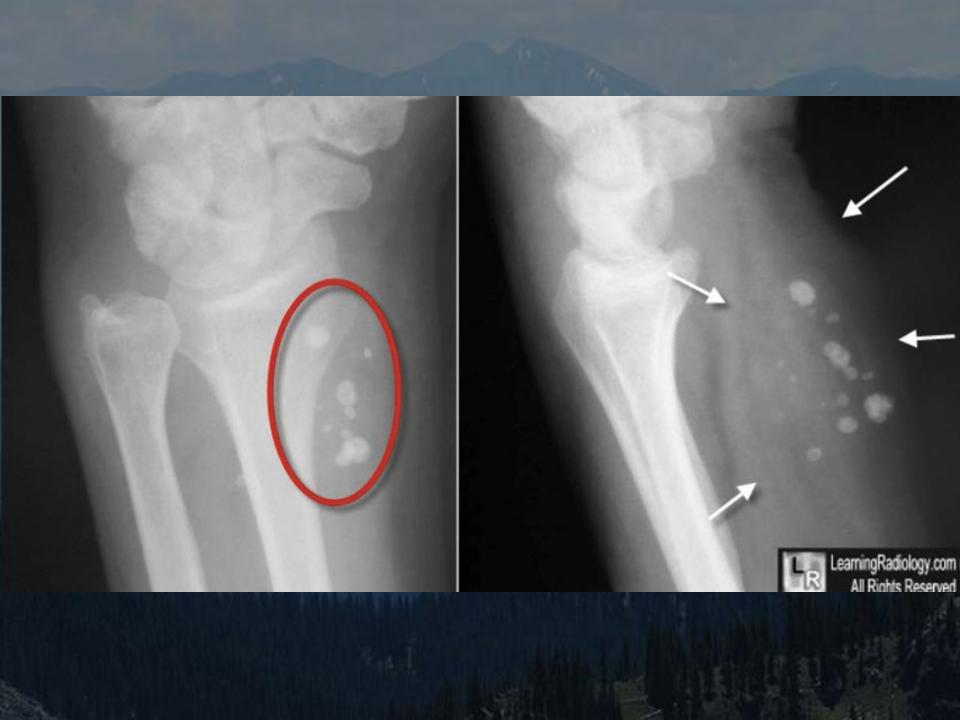

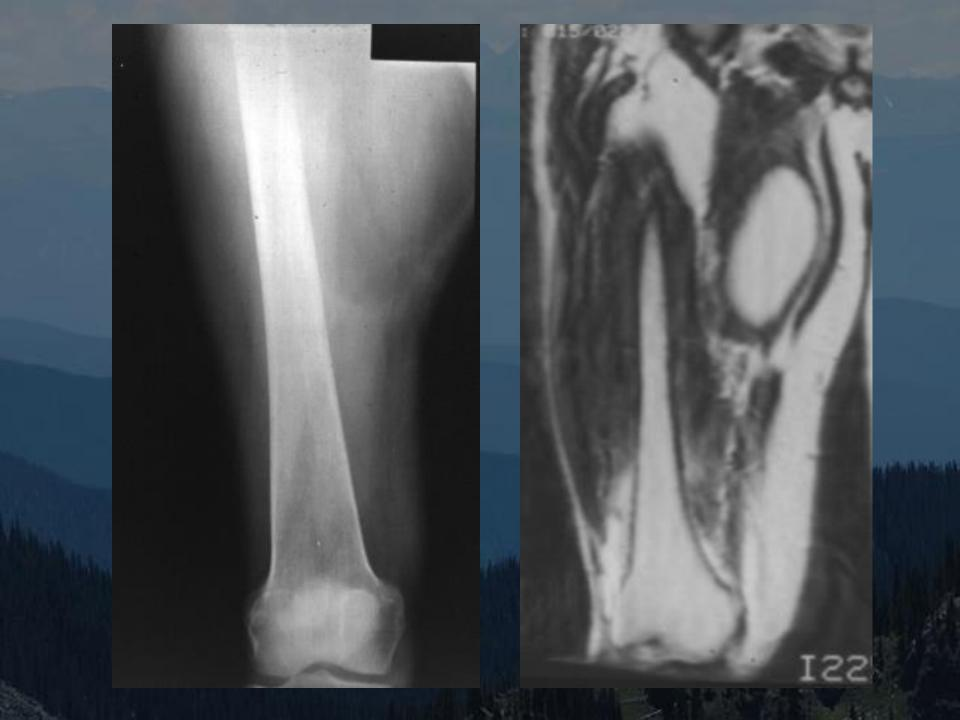

SOFT TISSUE SARCOMA MRI

Magnetic Resonance Imaging

- Multiplanar, high resolution image allows for accurate depth, size, consistency, proximity to structures determination
- Regional lymph nodes easily included
- Efficacy of neoadjuvant treatment can be inferred
- Imaging modality of choice for soft tissue sarcomas

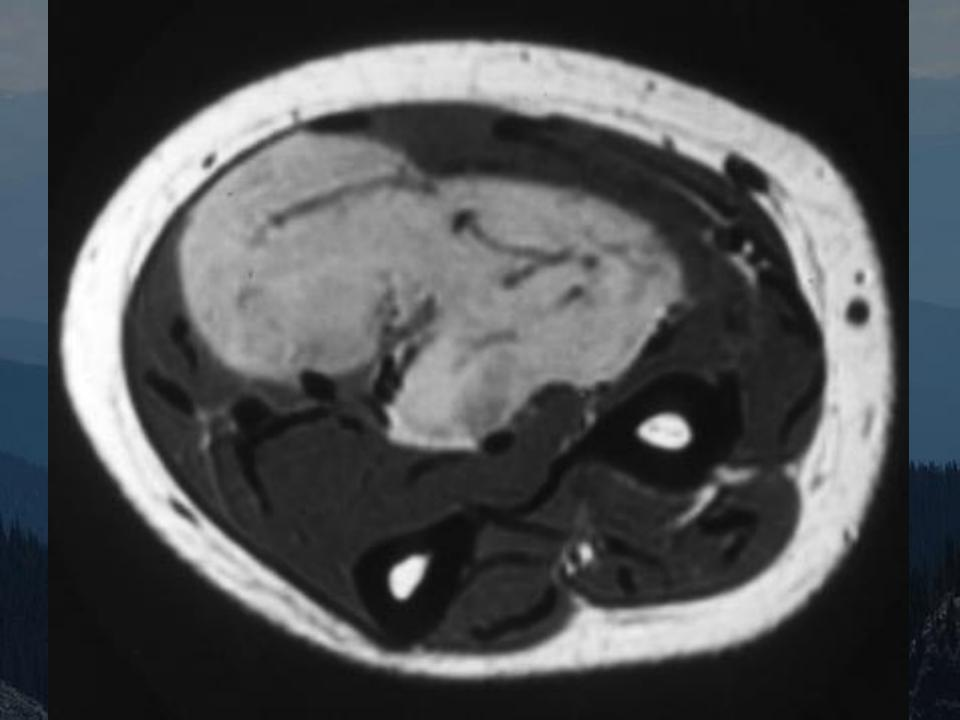

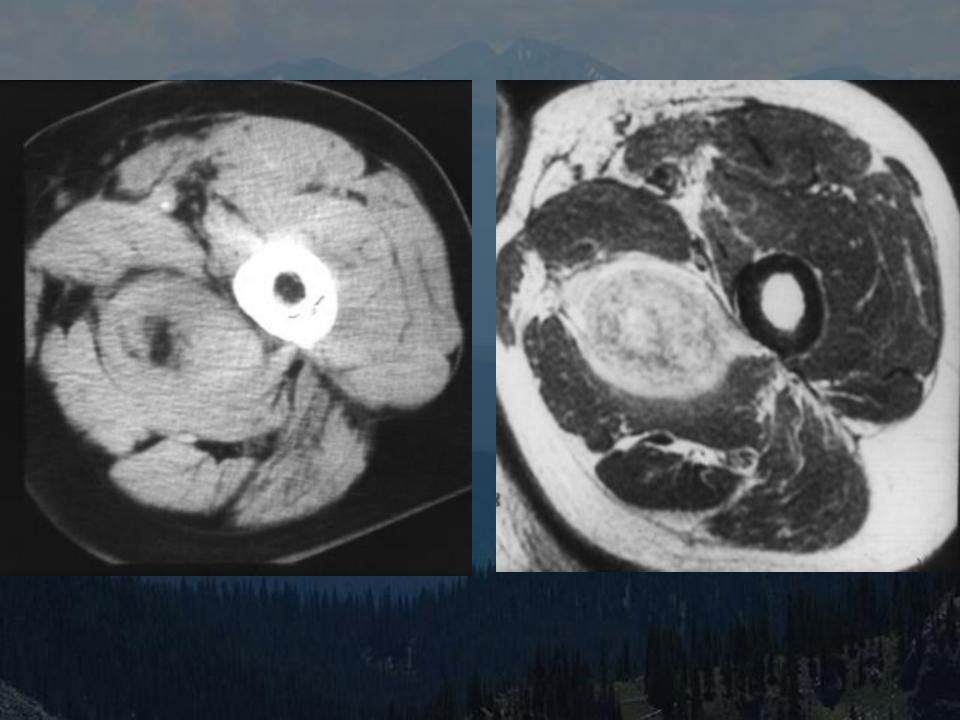

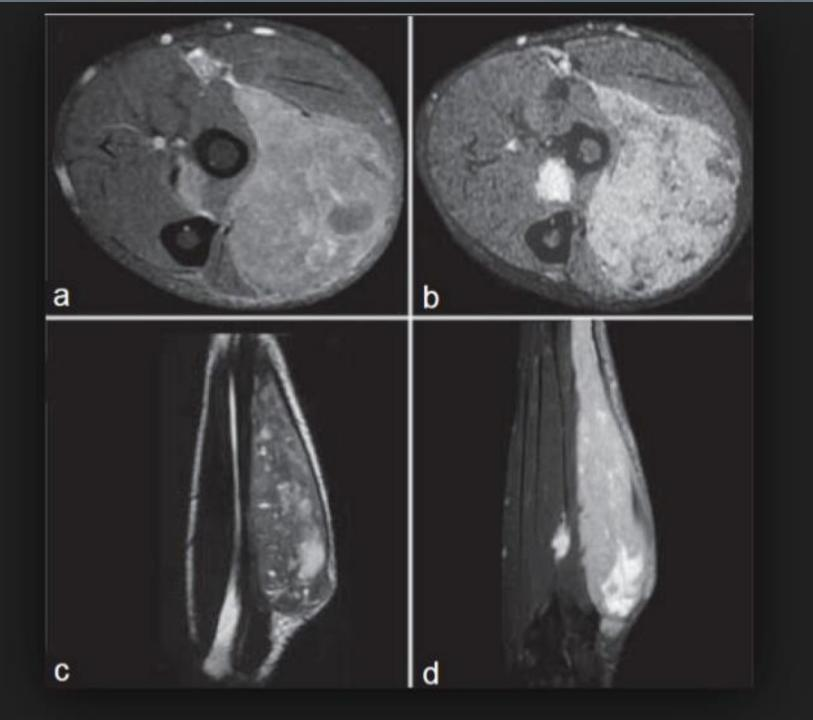

Work-up of Soft Tissue Tumors

- History
- Physical exam
- Laboratory data
- Radiographic studies
- Staging
- DDx
- Biopsy

Broad Differential

Definitive Diagnosis

Computed Tomography: Chest /Abd/Pelvis

- Pulmonary
- Mets
- Kidney tumor
- Other lesions

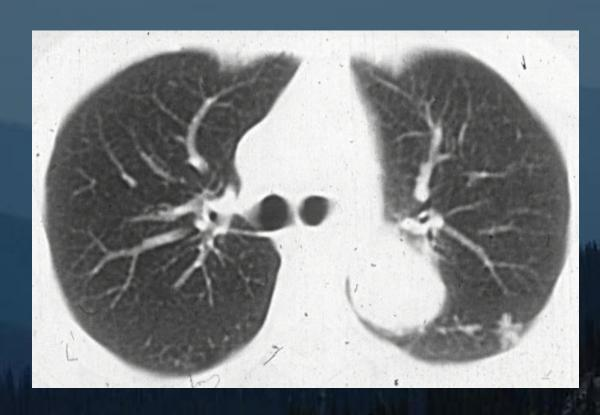

Metastatic Ewing's sarcoma

Work-up of Soft Tissue Tumors

- History
- Physical exam
- Laboratory data
- Radiographic studies
- Staging
- DDx
- Biopsy

Broad Differential

Definitive Diagnosis

SOFT TISSUE SARCOMA

Soft Tissue Mass

Large (>5 cm) Small (<5 cm) Superficial, Soft, Cyst Deep, Firm, Solid **Probably** Possible **Clinical Evaluation** Sarcoma Radiographs Benign **Ultrasound Observation** MRI

Fatty Tumors

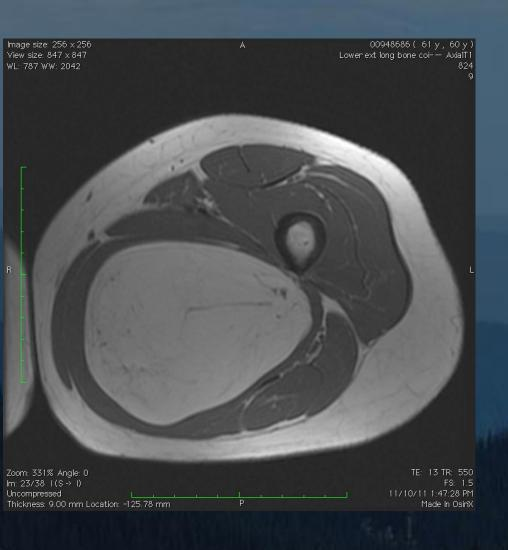

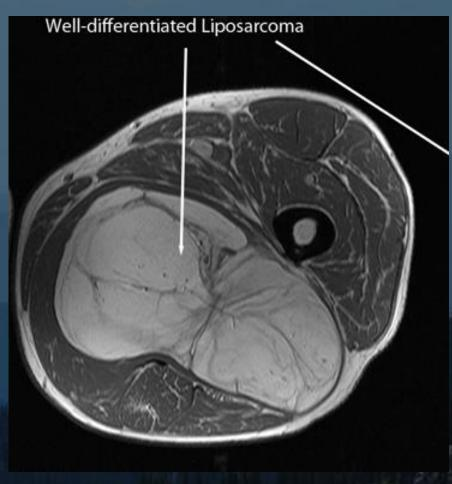

Work-up of Tumors - Biopsy

- History
- Physical exam
- Laboratory data
- Radiographic studies
- Staging
- DDx
- Biopsy

Broad Differential

Definitive Diagnosis

Goal of a Biopsy:

 Obtain sufficient tissue from lesion to make diagnosis

 Contaminate as little normal tissue as possible

 When contamination cannot be avoided, contaminate the least important local tissues.

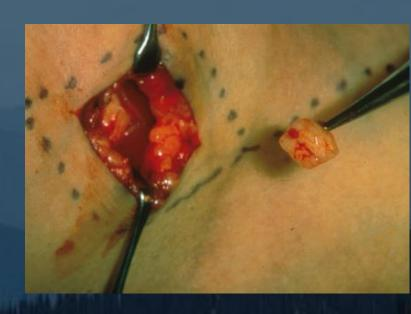

Biopsy Options: Core Needle Biopsy

- Advantages
 - Safe
 - -85-90% correct
 - effective
 - good reliability
 - cost effective

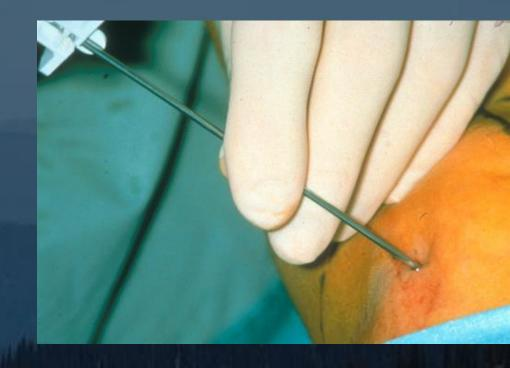

Beauchamp et al. AAOS, 1989. Skzinski et al. JBJS(Am), 1996.

Open Biopsy Principles:

- Longitudinal incision
- Place biopsy in line with incision for definitive procedure
- Direct approach, avoid contamination
- Sample representative portion of tumor
- Meticulous hemostasis
- Drains if required in line with incision

STOP

Bone Biopsy Principles: Surgical Technique

- Oval bone window
- Use bone cement to plug
- Hemostasis

Biopsy Principles:

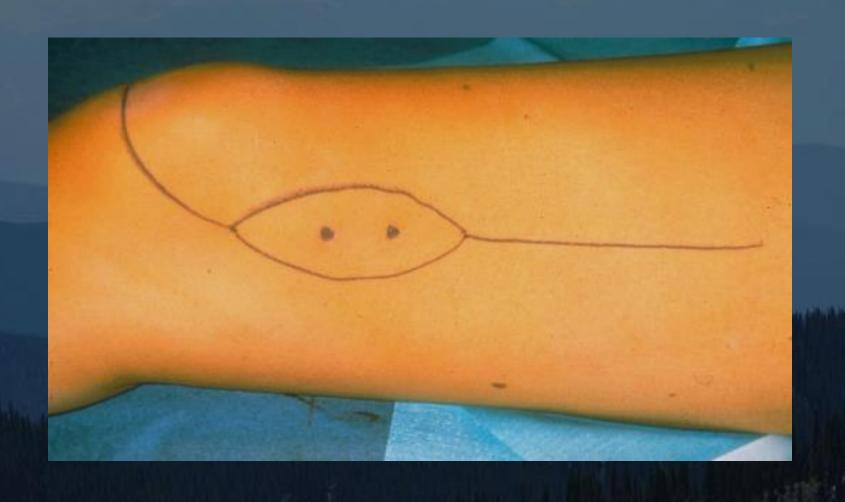

Biopsy options: Open biopsy

Advantages

- Adequate tissue sampling for diagnosis
- Tissue for studies or research protocols

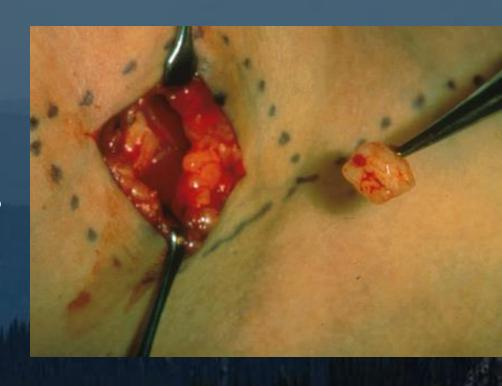

Biopsy options: Open biopsy

Disadvantages

- Problems with incision placement
- Problems with biopsy technique
- Not cost effective
- Req anesthetic

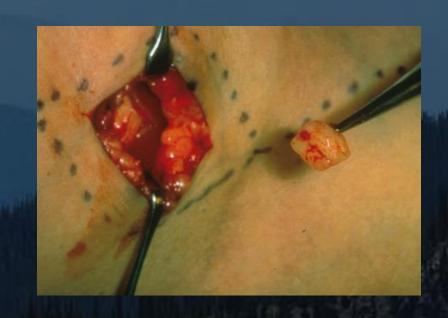

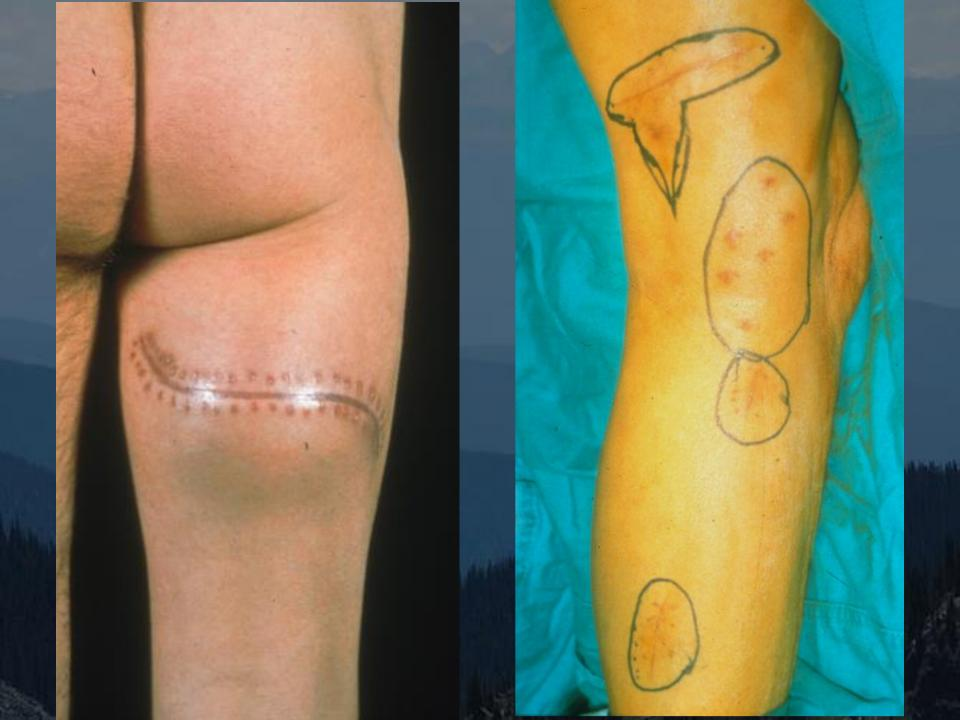

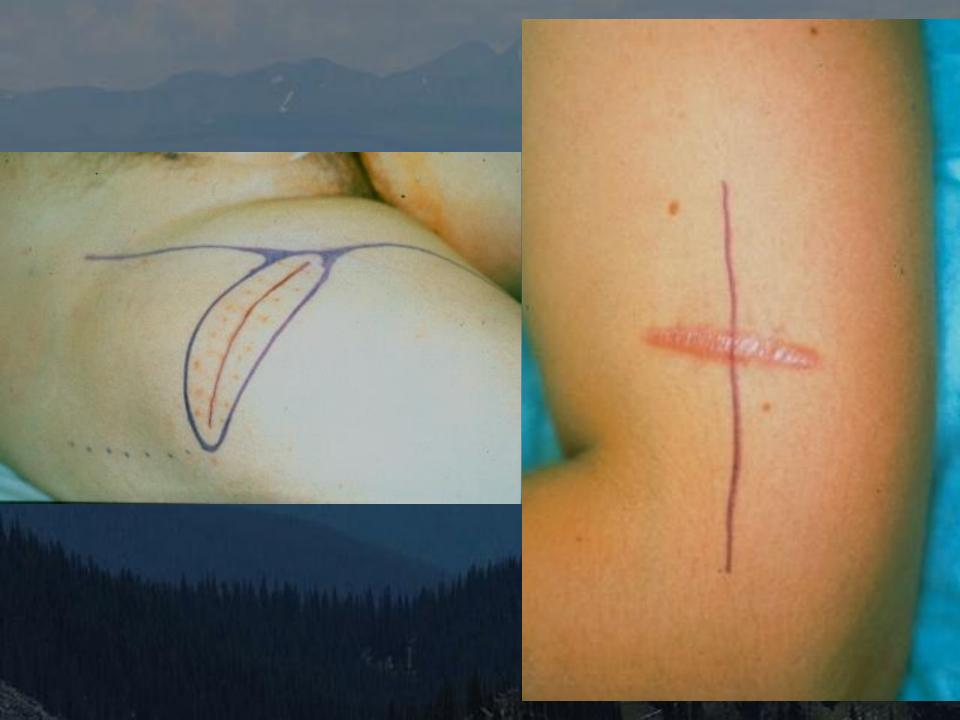

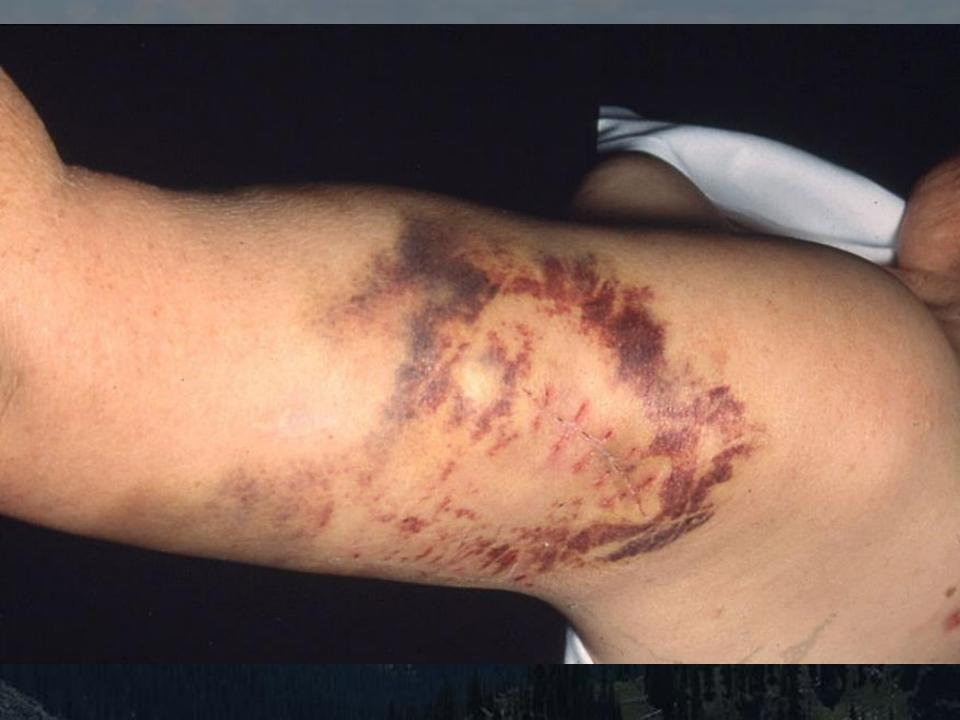

MSTS Study: 1982 The Hazards of Biopsy

Review 329 malignant primary bone/soft tissue tumors

	Referring inst	Treating inst
Error in Dx	43 (30.1%)	17 (19.1%)
Biopsy error	28 (19.6%)	6 (3.2%)
Plans altered due to biopsy	45 (31.5%)	15 (8.1%)
Change in outcome due to error	19 (13.3%)	9 (4.8%)

Mankin et al. JBJS(Am), 1982.

MSTS Study: 1996 The Hazards of Biopsy

	<u>1982</u>	<u>1996</u>
# of patients	329	597
Error in diagnosis	19%	17.8%
Change plan (surg/chemo/rad)	18%	19.3%
Change outcome (fnctn/surv)	8.5%	10%
Unnecessary amputations	15	18

Error in Biopsy: Why?

Lesion assumed to be:

...benign

...metastatic

...a hematoma

...a lipoma

Path fx, presumed met MFH of bone, hip disartic

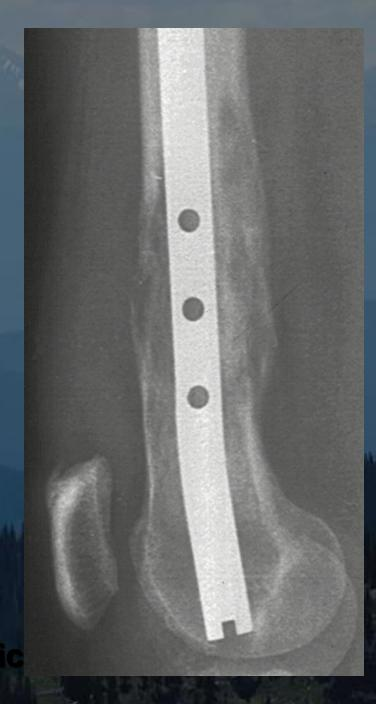

Error in Biopsy: Why?

- No preop images
 - "It needs to come out anyway"
 - "The fracture needs to be fixed anyway"
 - "We can remove that lump for you at same time"

Error in Biopsy: Why?

- Not referred to trained specialists
- Inadequate communication between physicians and/or specialists

Pearl #1- Bone

- Most common primary tumor of bone
 - Myeloma/Plasmacytoma
- Most common tumor of bone METS!!!
 - PT Barnum Loves Kids
 - T & K BLEED A LOT!!!
 - Know Enneking X-ray Criteria
 - Where, Action, Response & Content

Pearl #1- Bone

- Bone Scan can be negative in Myeloma/Kidney
- Differential OOEE
- Most common tumor of bone
 - METS
 - PT Barnum Loves Kids
 - T & K BLEED A LOT!!!
 - Know Enneking X-ray Criteria
 - Where, Action, Response & Contents

Pearl #2 – Soft Tissue Masses

- MORE COMMON 6 to 8 times
- Often painless versus bone
- Most are benign small; superficial; mobile
- However...RARE...bad things:
 - Large > 5cm
 - Deep
 - Firm
 - Fixed

Pear #3 - Pain

 Malignant Soft Tissue painless; Malignant bone tumors painful!

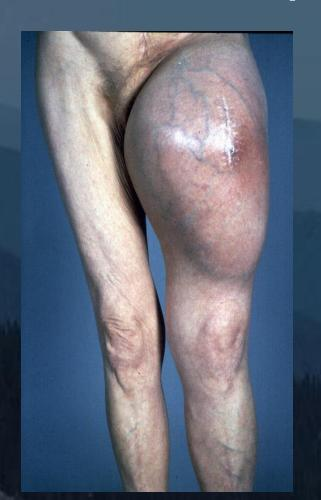



Pear #4 - Approach

HAVE ONE!

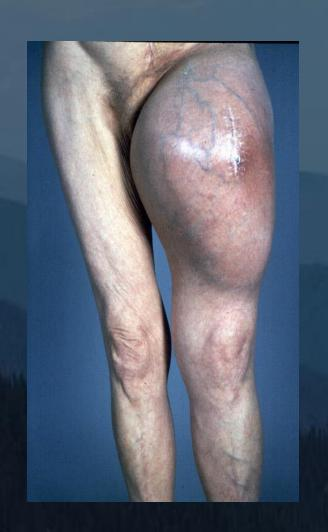

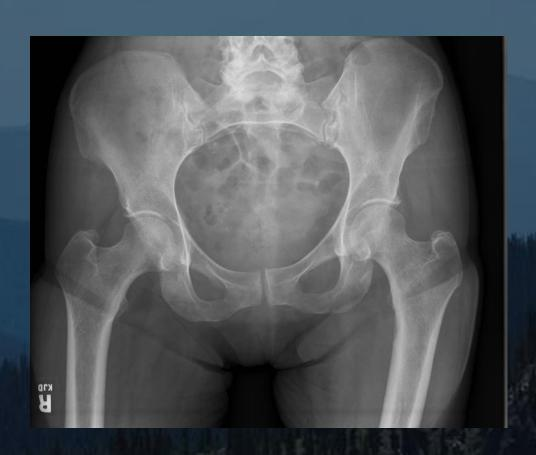

Pearl #5 - Biopsy

- LAST THING THAT IS DONE!
- NEVER TRANSVERSE!
- DONE THEN STOP!



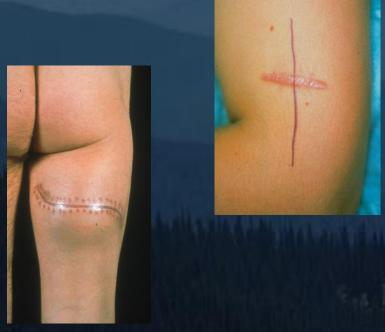

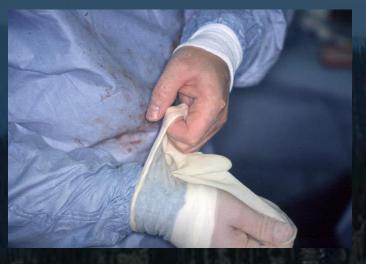



Thank You





